

Sección Departamental de Anatomía y Embriología
Facultad de Veterinaria UCM

MIEMBRO PELVIANO ÉQUIDO



Este obra está bajo una licencia de Creative Commons Reconocimiento-NoComercial-SinObraDerivada 4.0 Internacional.



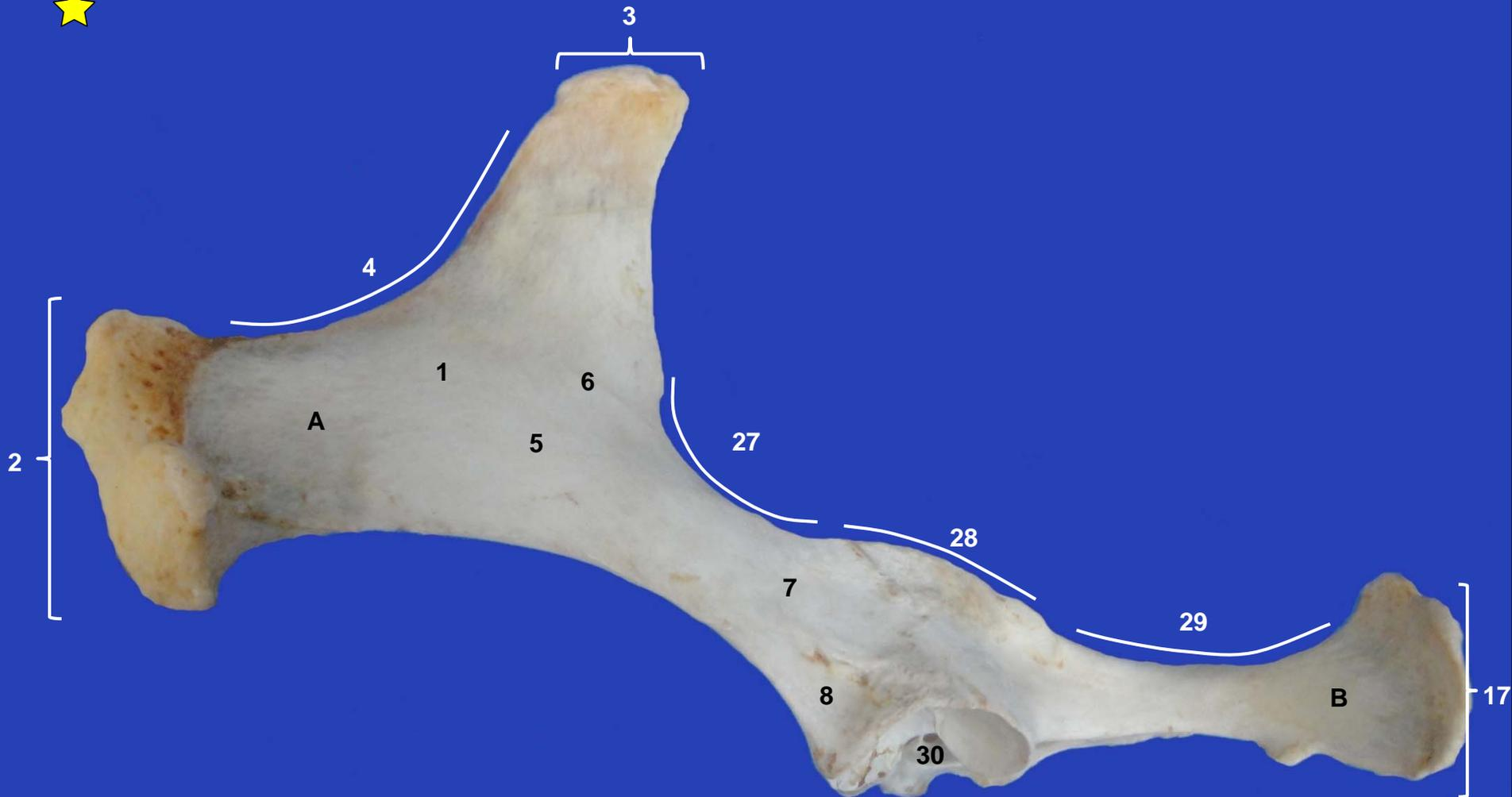

Coxal izquierdo. Vista lateral



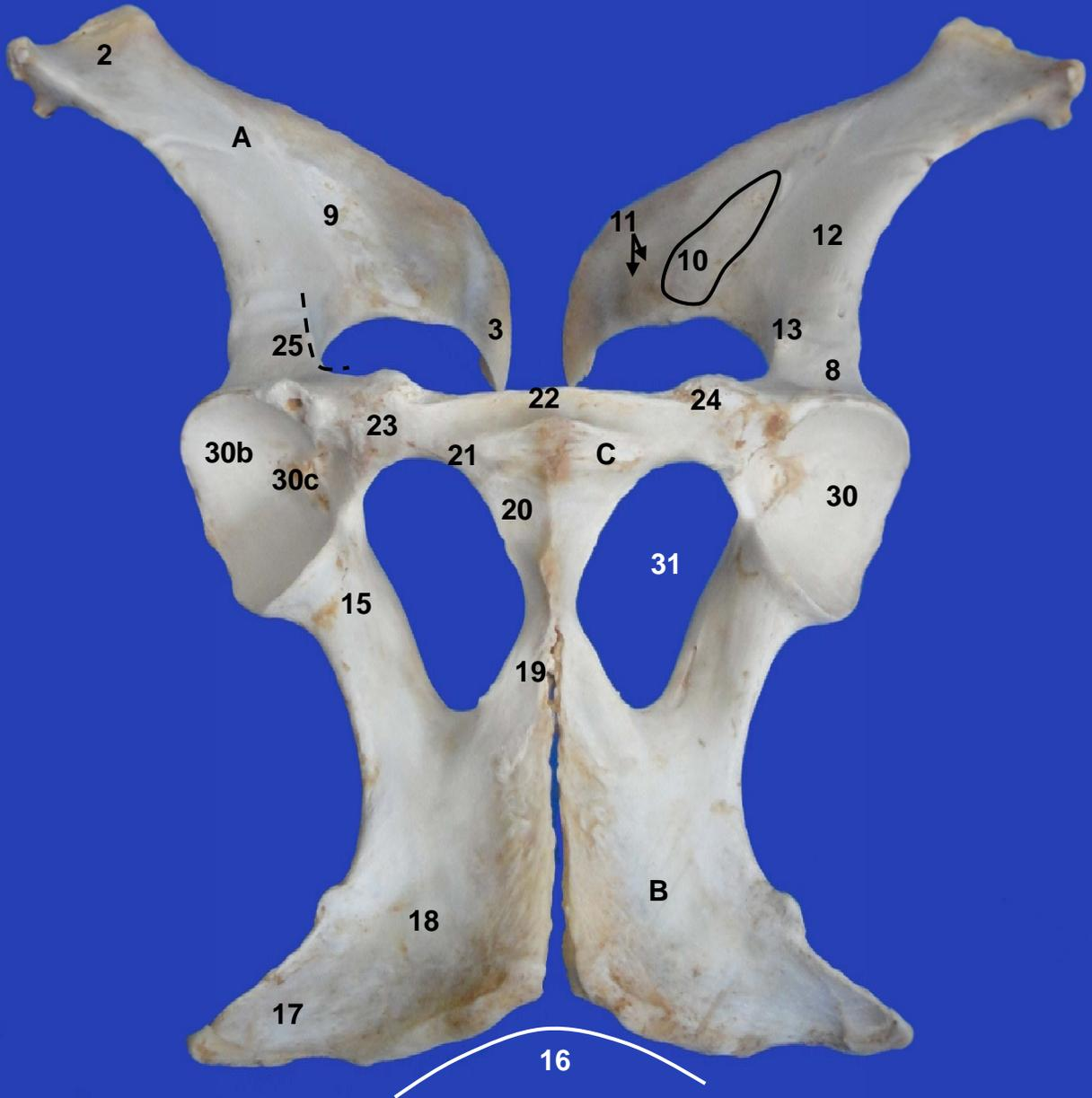

Coxales. Vista ventral



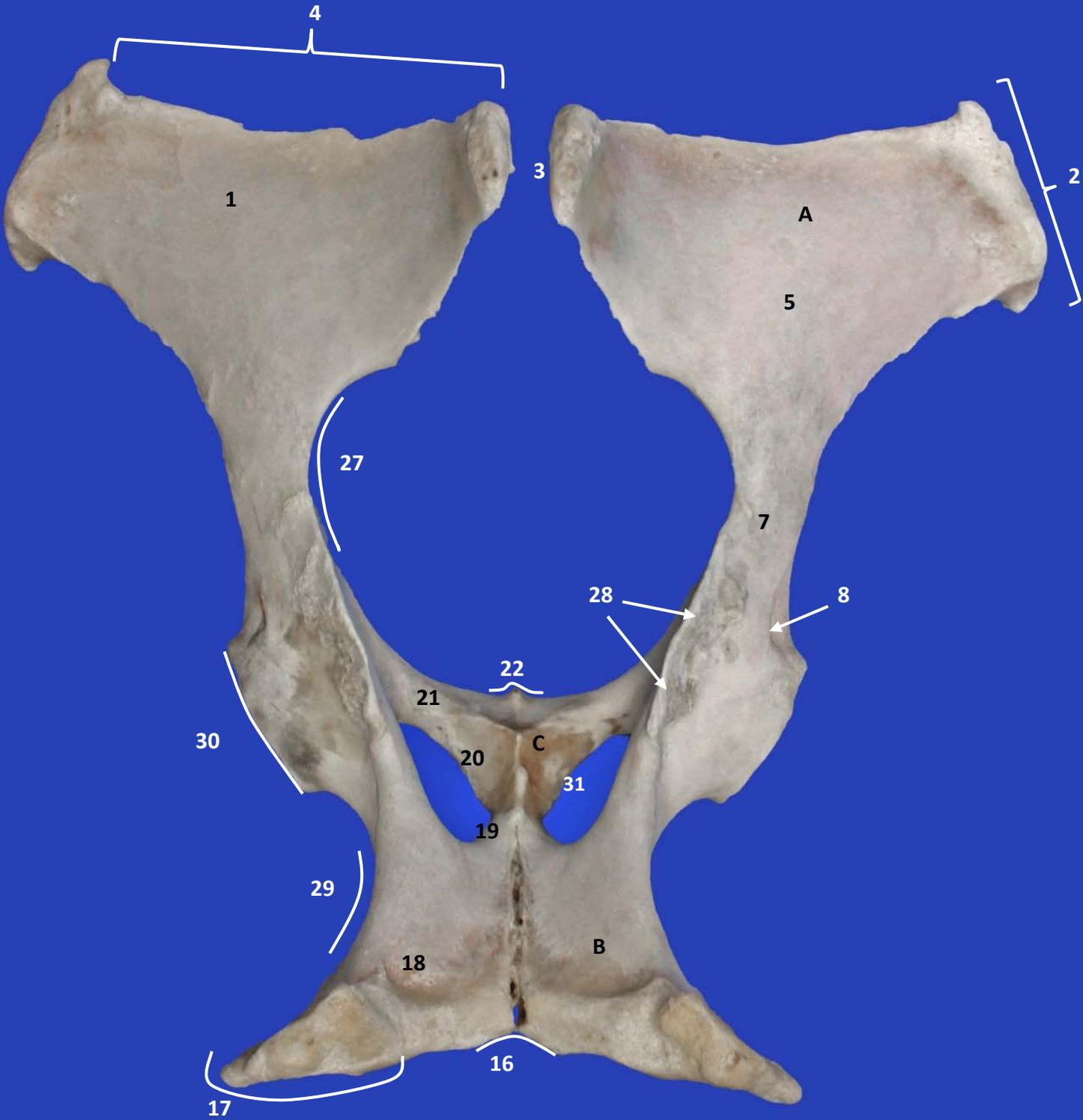

Coxales. Vista dorsal



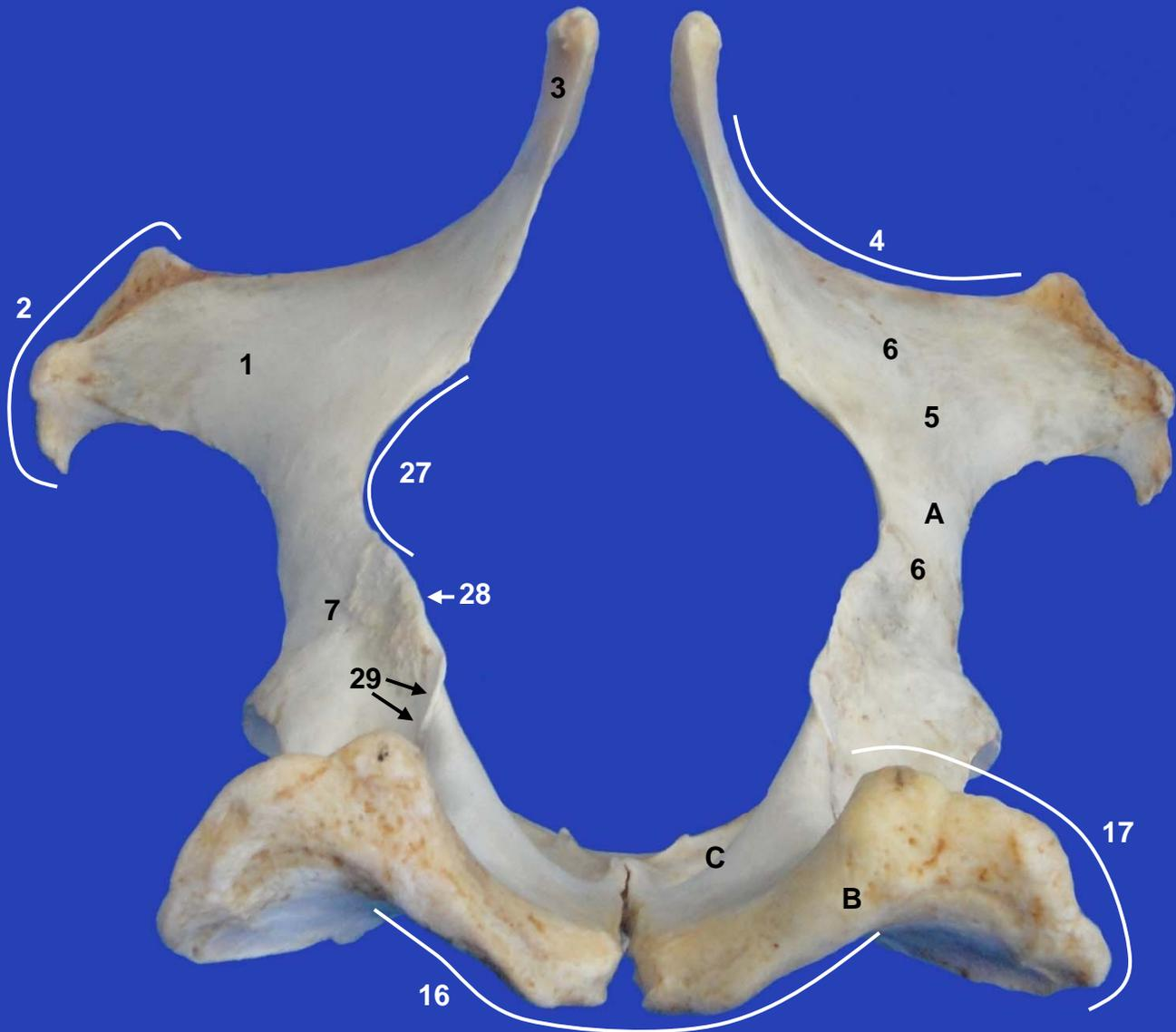

Coxales. Vista caudal



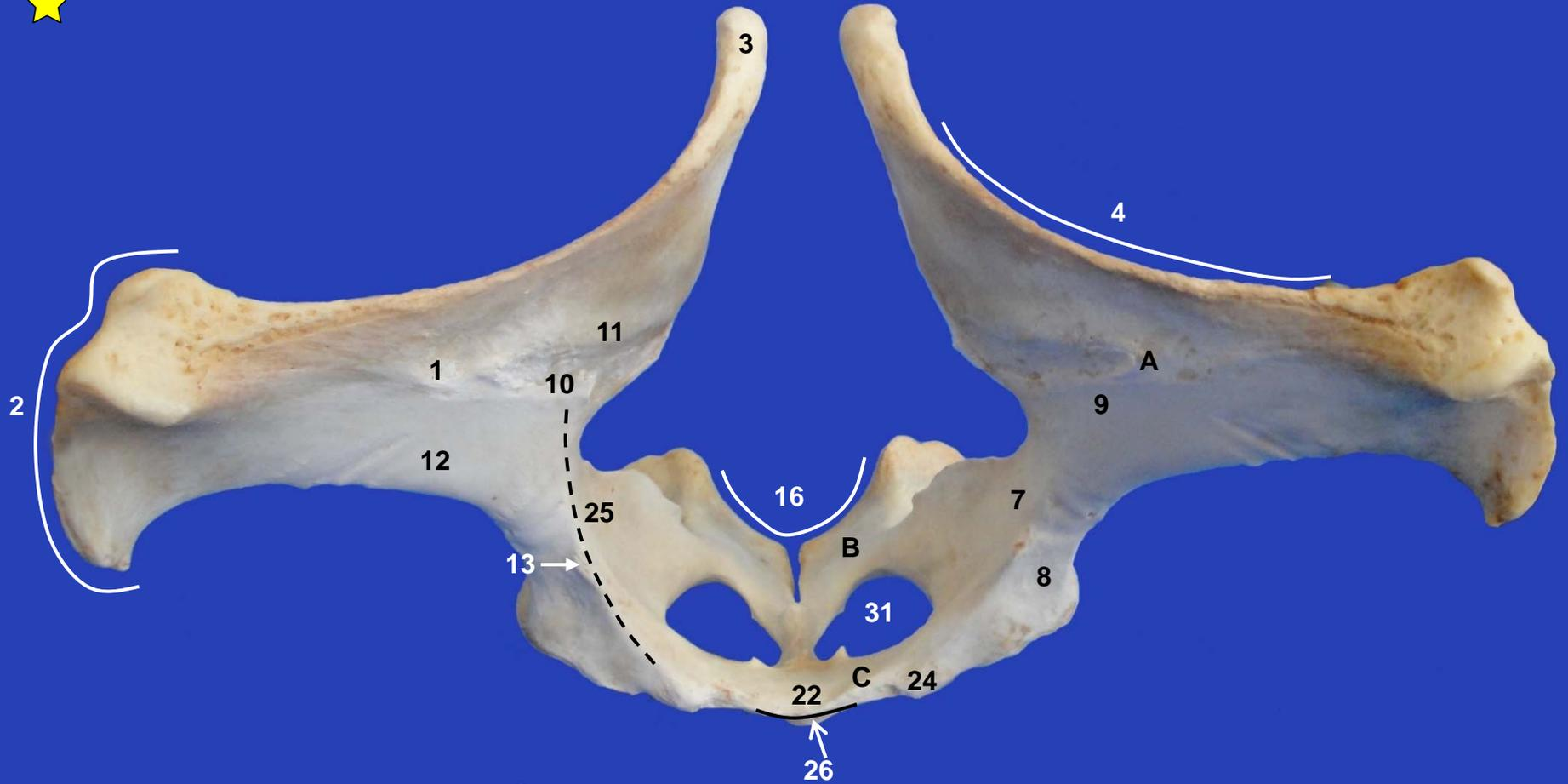

Coxales. Vista craneal



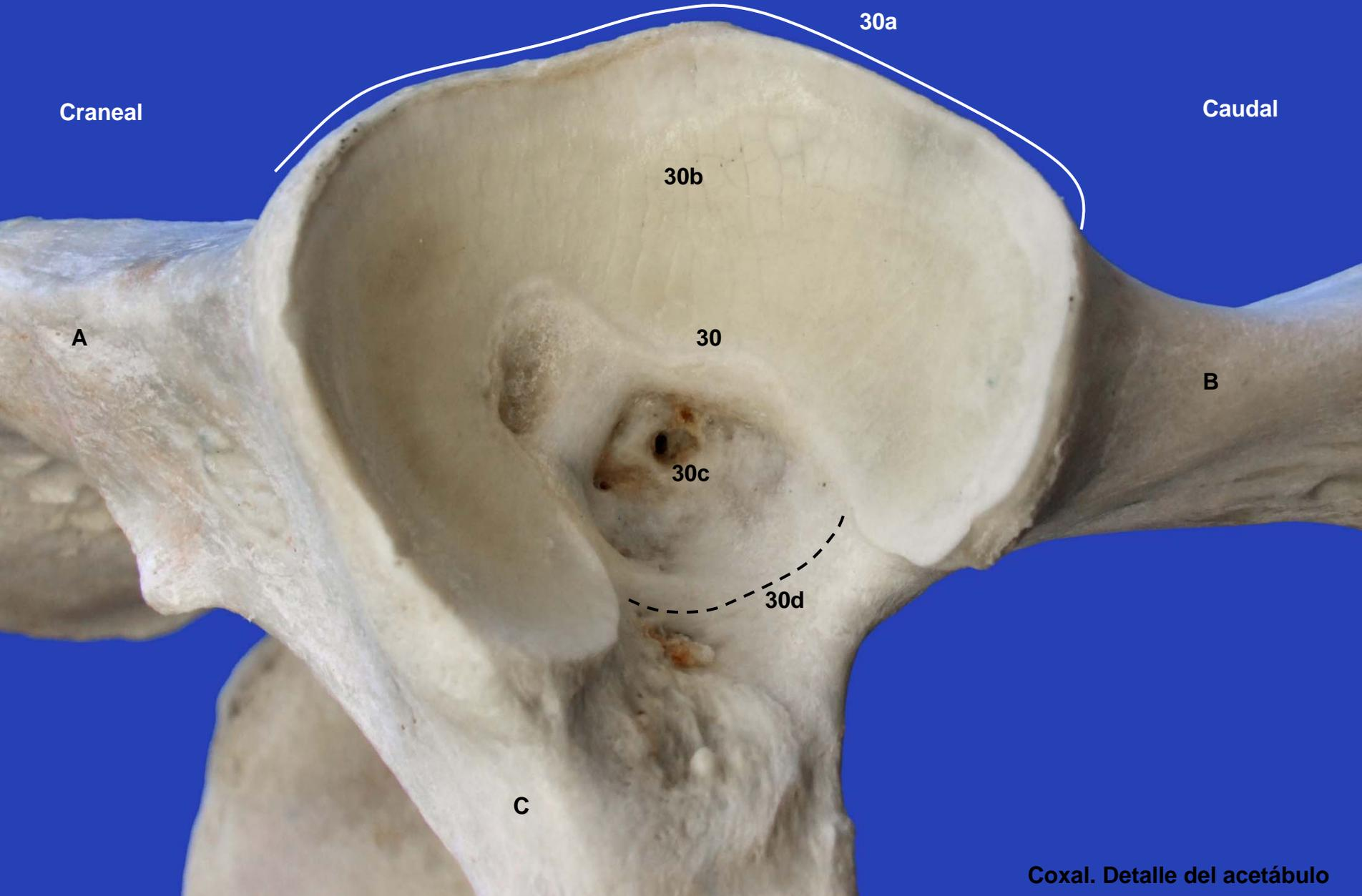

Craneal

Caudal

30a

30b

30

30c

30d

A

B

C

Coxal. Detalle del acetábulo



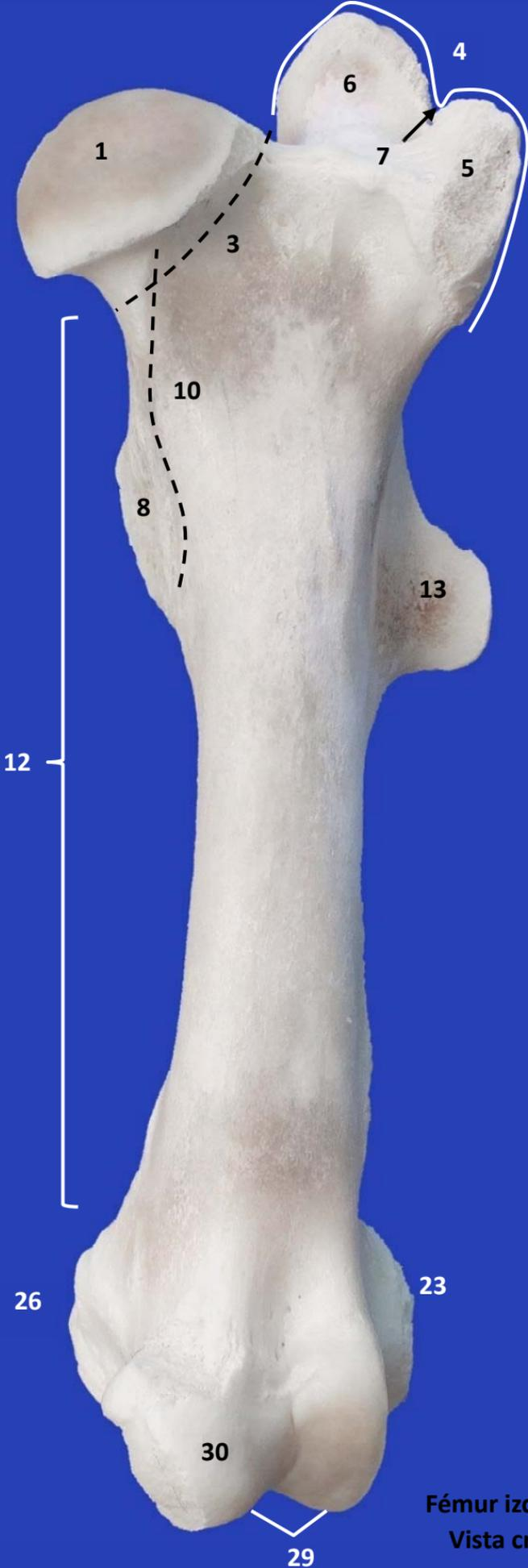

Fémur izquierdo.
Vista craneal



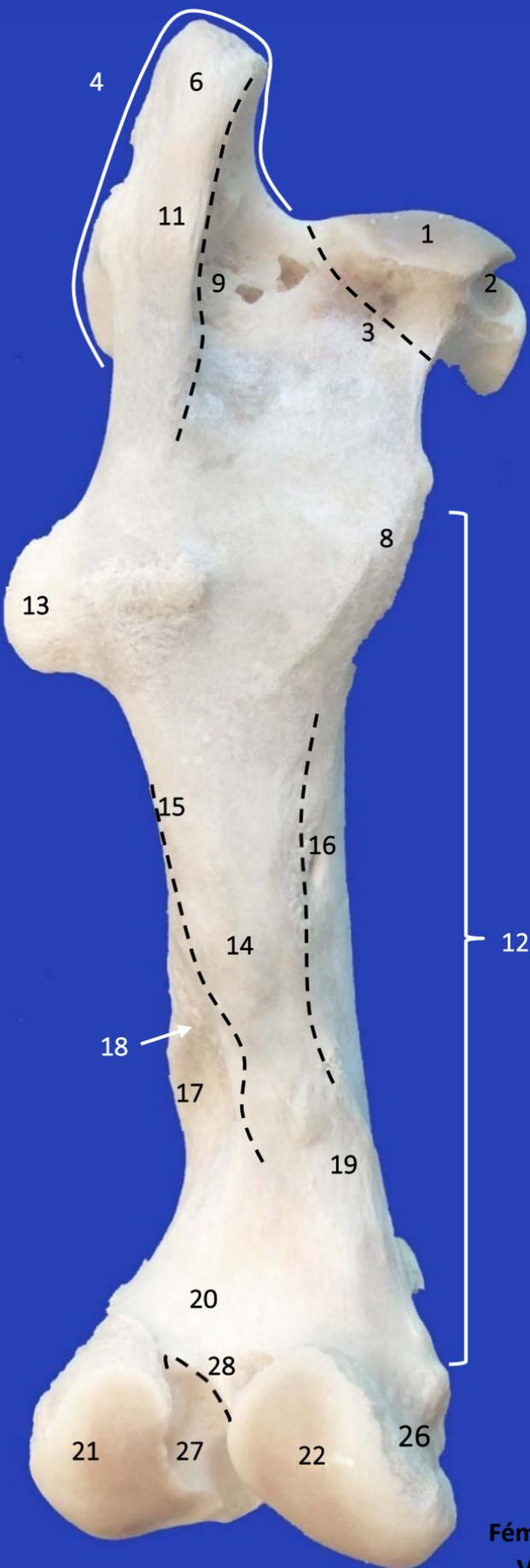

Fémur izquierdo.
Vista caudal



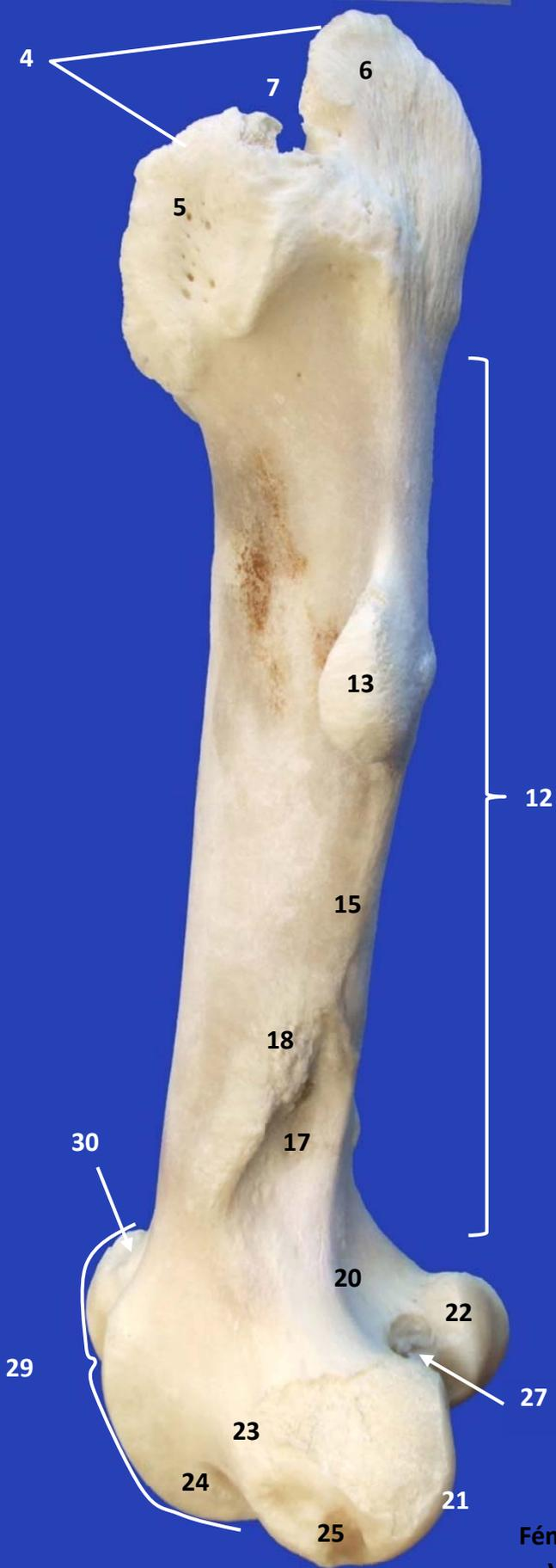

Fémur izquierdo.
Vista lateral



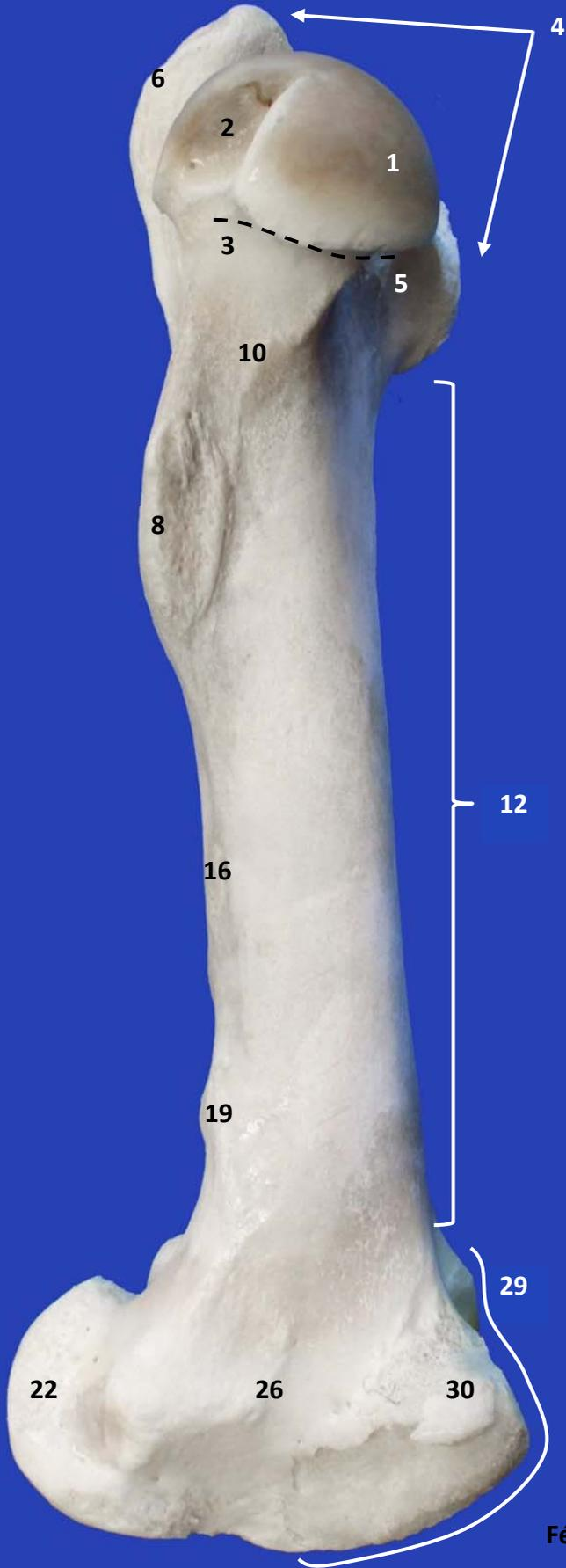

Fémur izquierdo.
Vista medial



Rótula



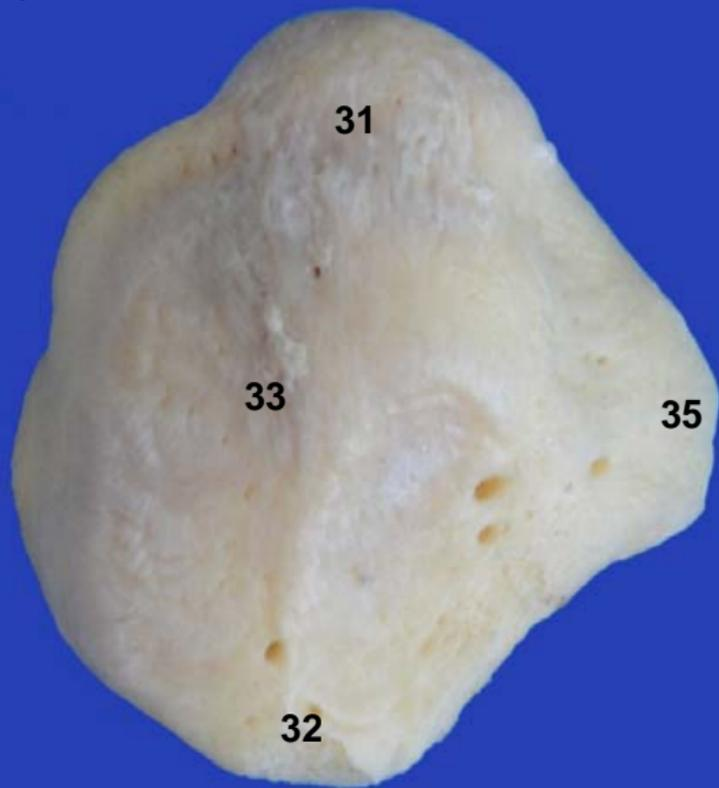

Vista craneal



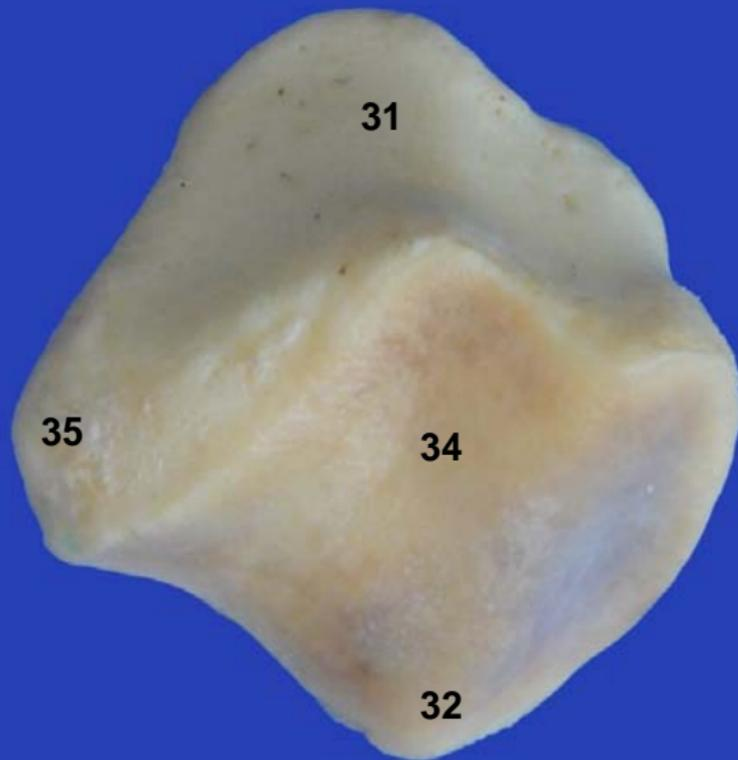

Vista caudal



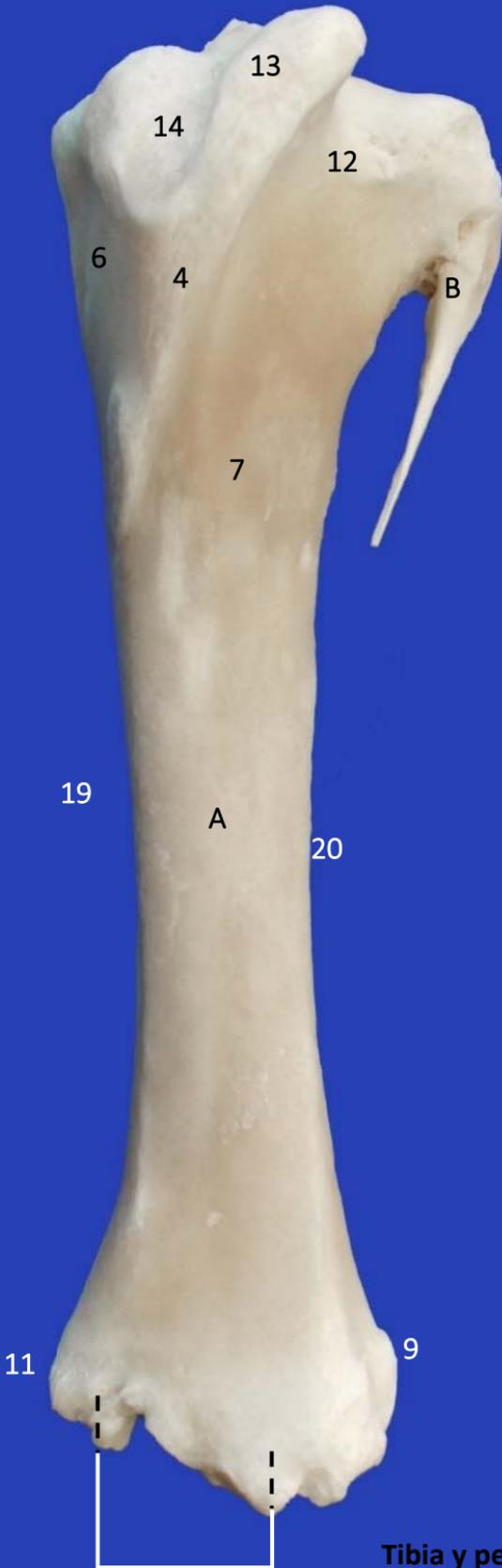

**Tibia y peroné izquierdos.
Vista craneal**



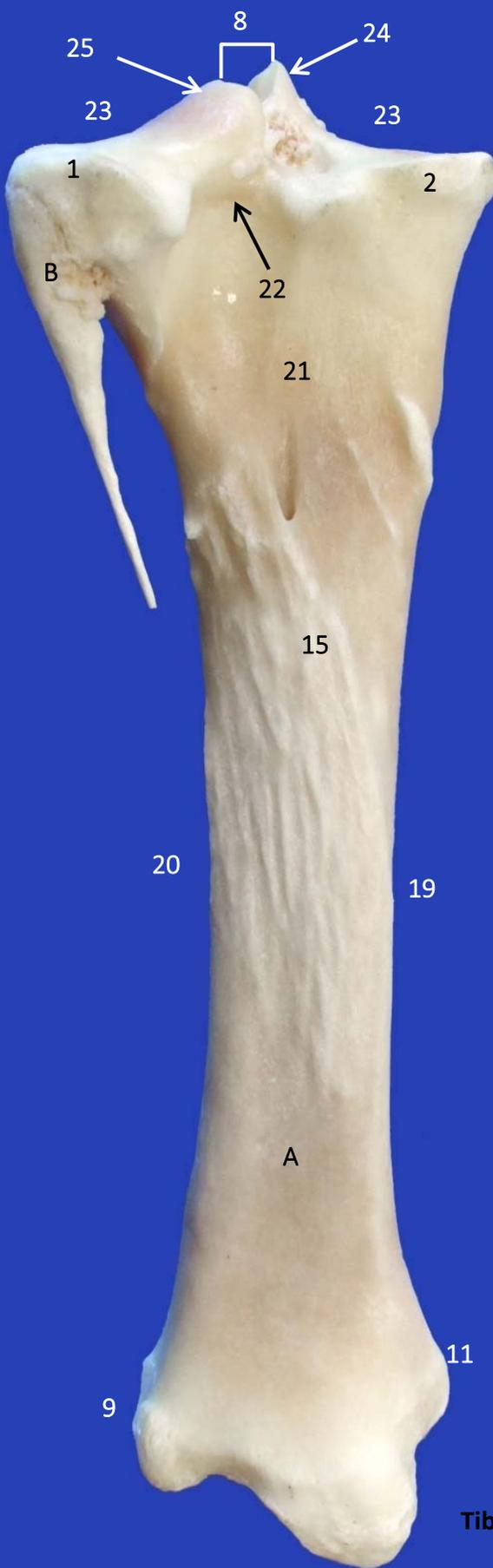

**Tibia y peroné izquierdos.
Vista caudal**



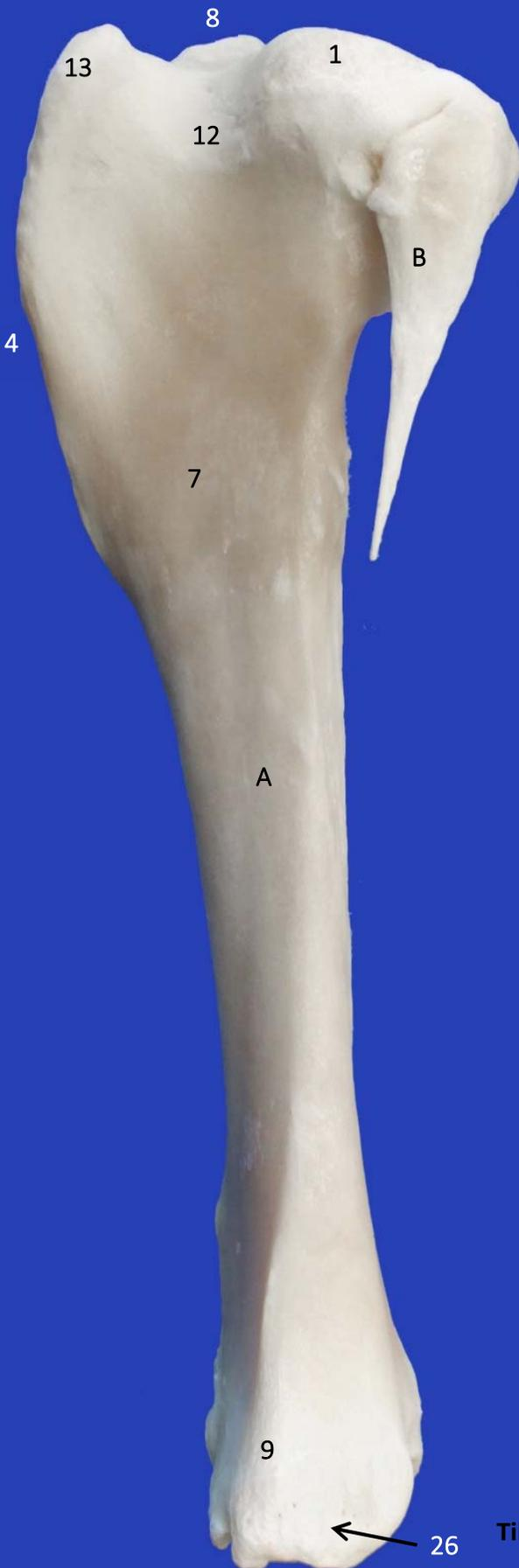

Tibia y peroné izquierdos.
Vista lateral



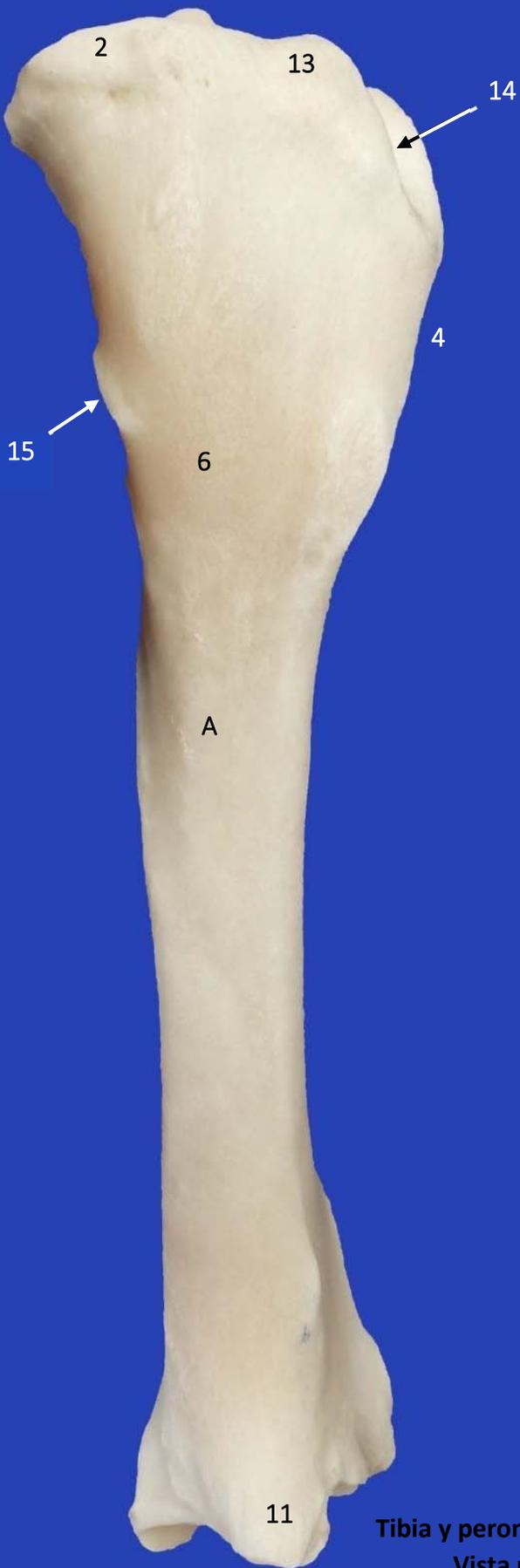

**Tibia y peroné izquierdos.
Vista medial**



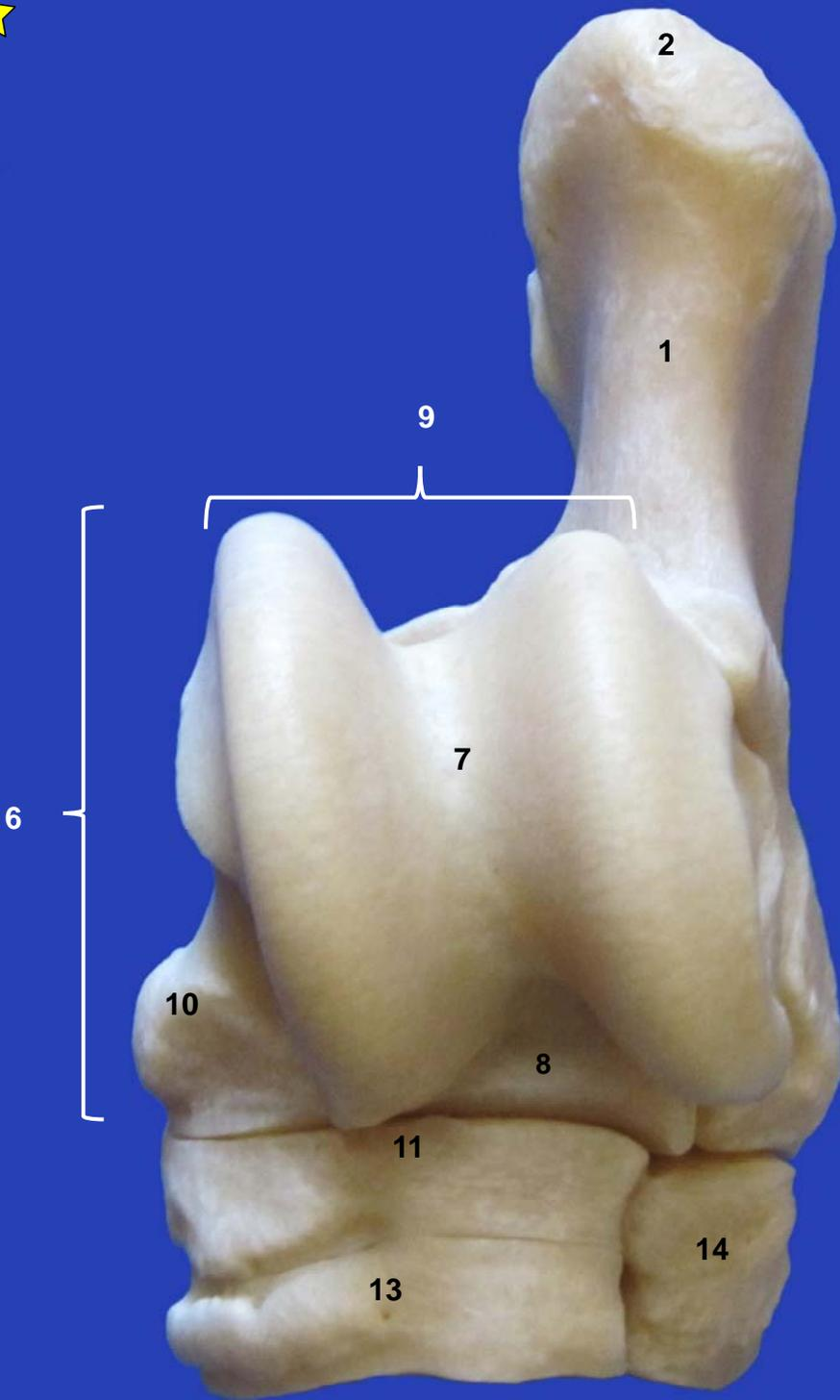

TARSO IZQUIERDO.
VISTA DORSAL



1

2

4

6

3

16

10

11

14

12

15

13



Tarso izquierdo.
Vista plantar



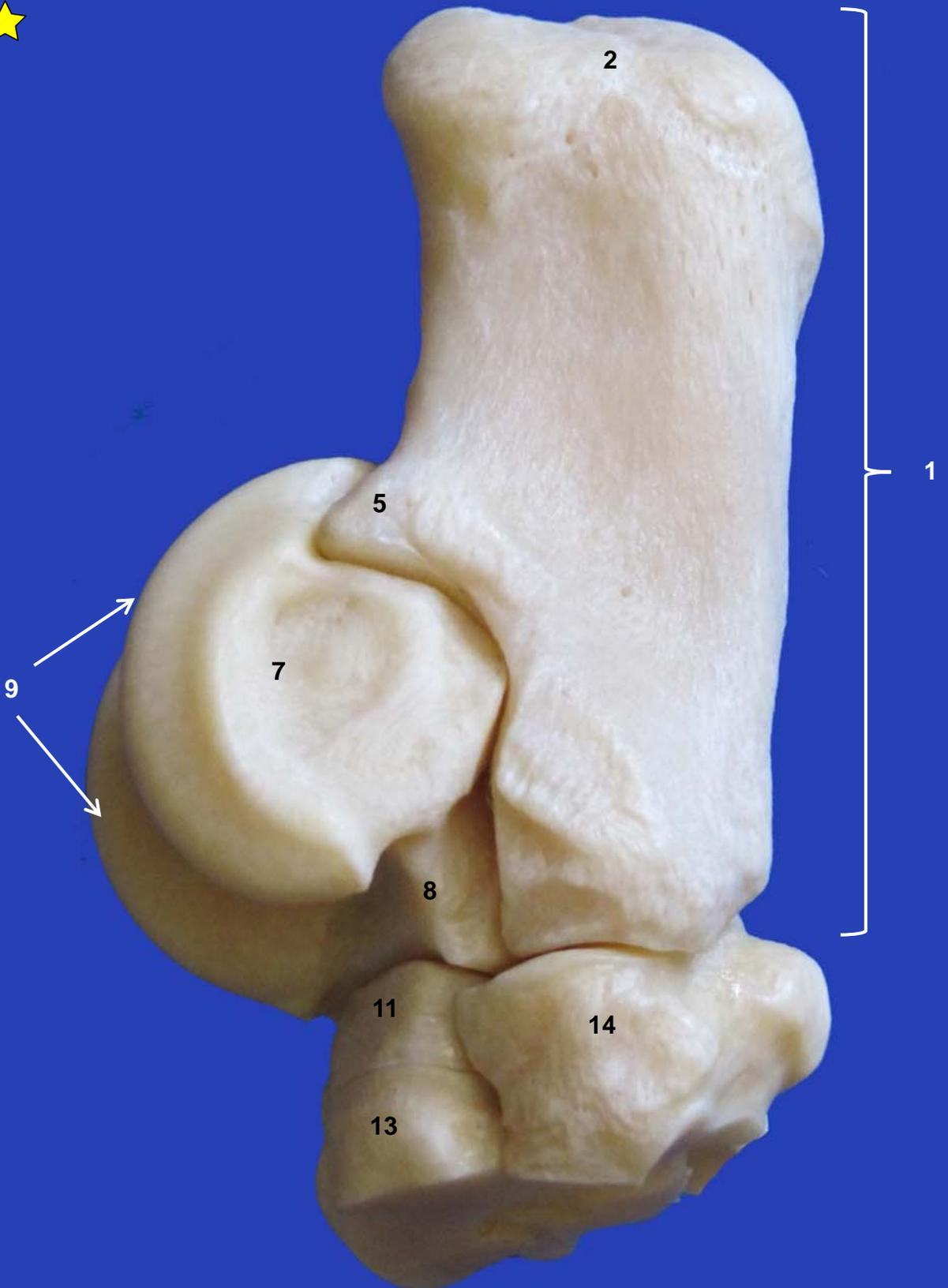

Tarsus izquierdo.
Vista lateral



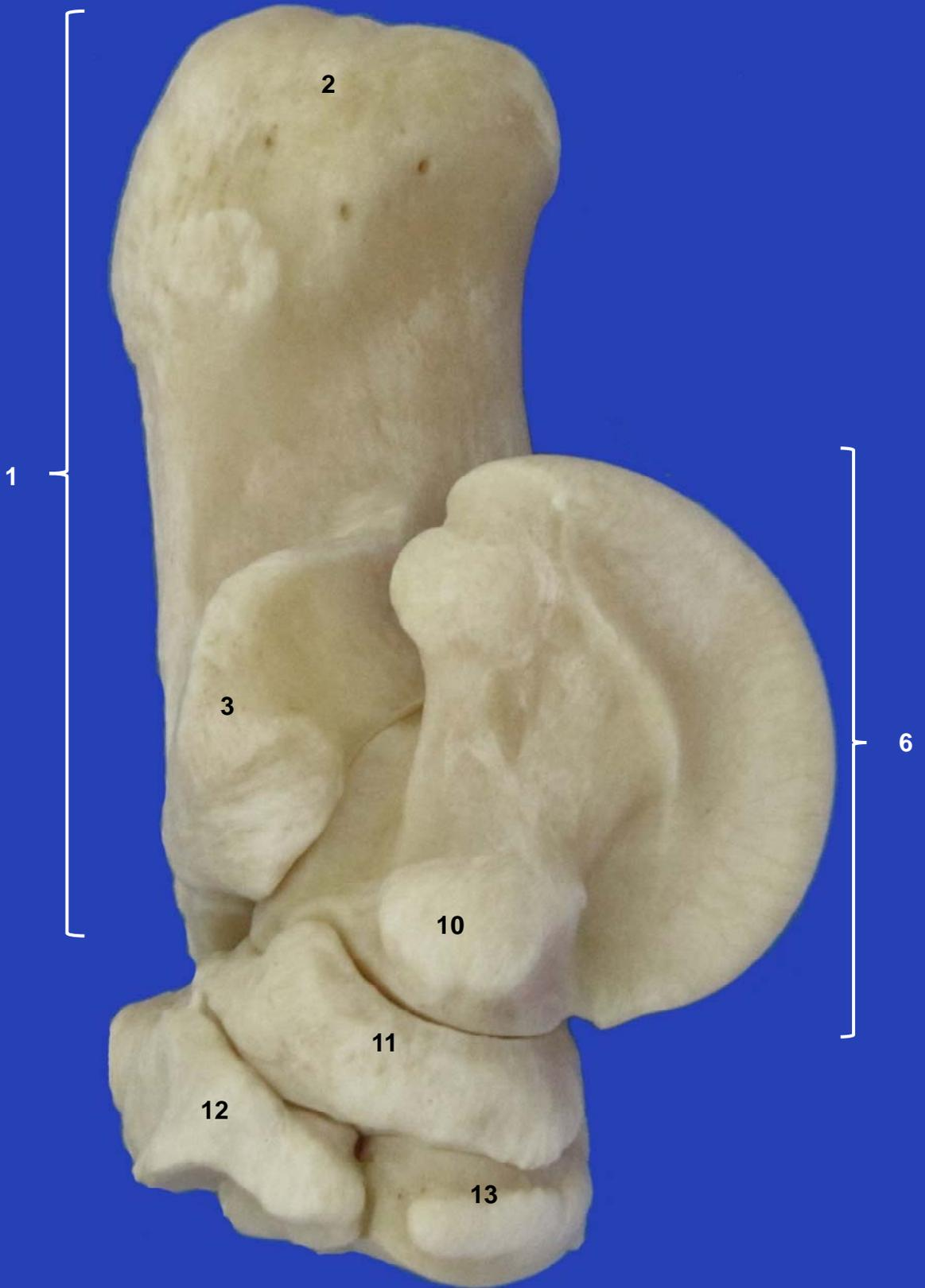

Tarso izquierdo.
Vista medial



**Metatarso izquierdo.
Vista dorsal**



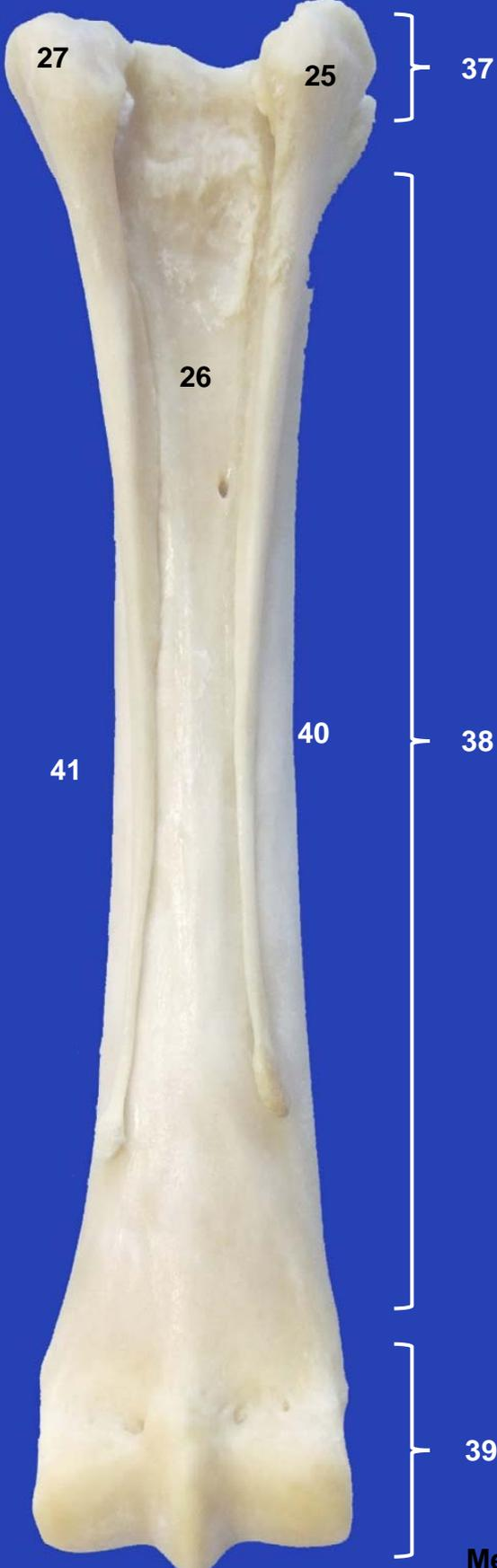

**Metatarso izquierdo.
Vista plantar**



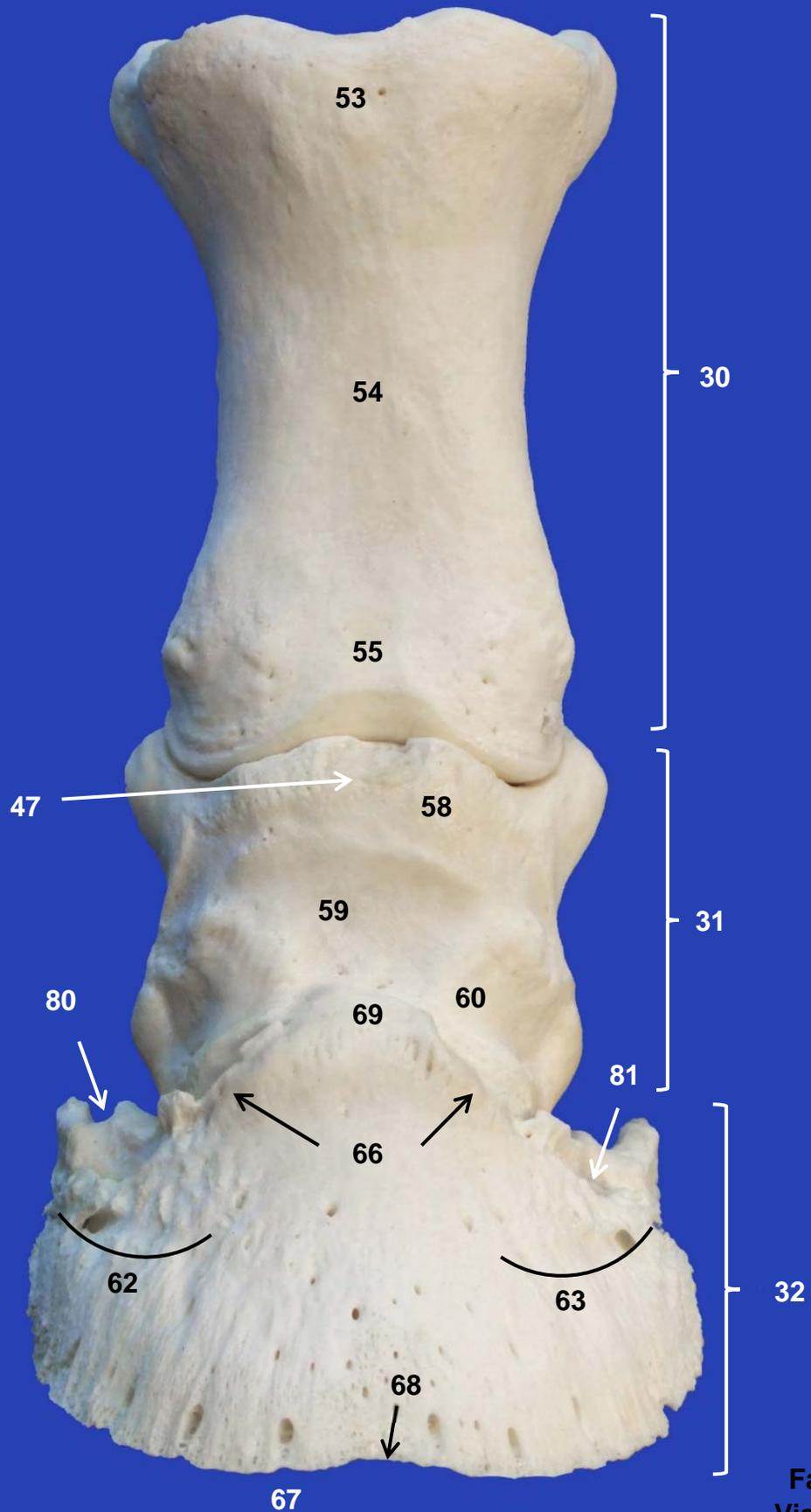

Falanges.
Vista dorsal



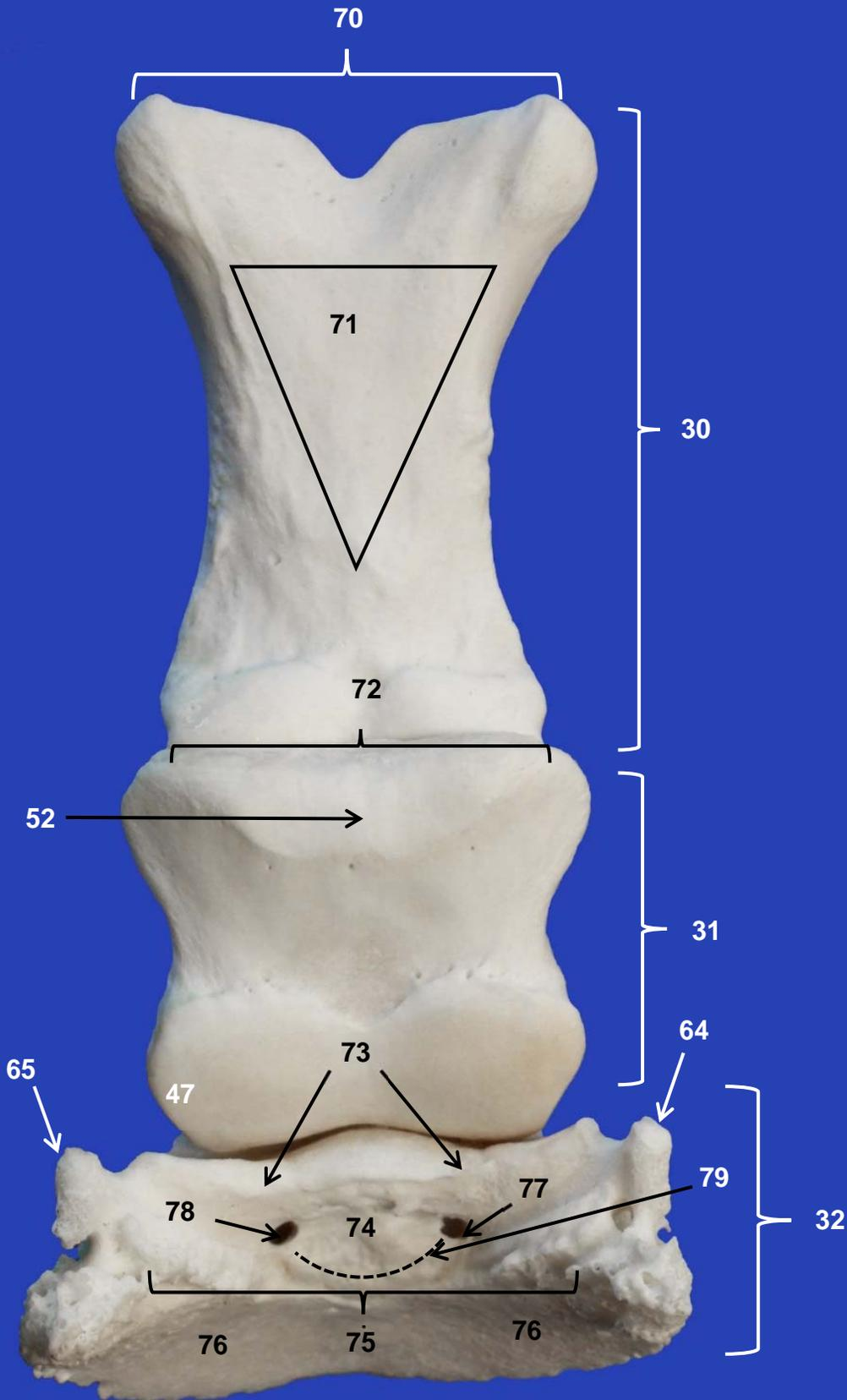

Falanges.
Vista plantar



Hueso sesamoideo distal (Navicular) . Vista proximoplantar



57

82

83



Hueso sesamoideo distal (Navicular) . Vista distodorsal

