



Sección Departamental de Anatomía y Embriología  
Facultad de Veterinaria UCM

# ESQUELETO AXIAL SUIDO



Este obra está bajo una licencia de Creative Commons Reconocimiento-NoComercial-SinObraDerivada 4.0 Internacional.



8



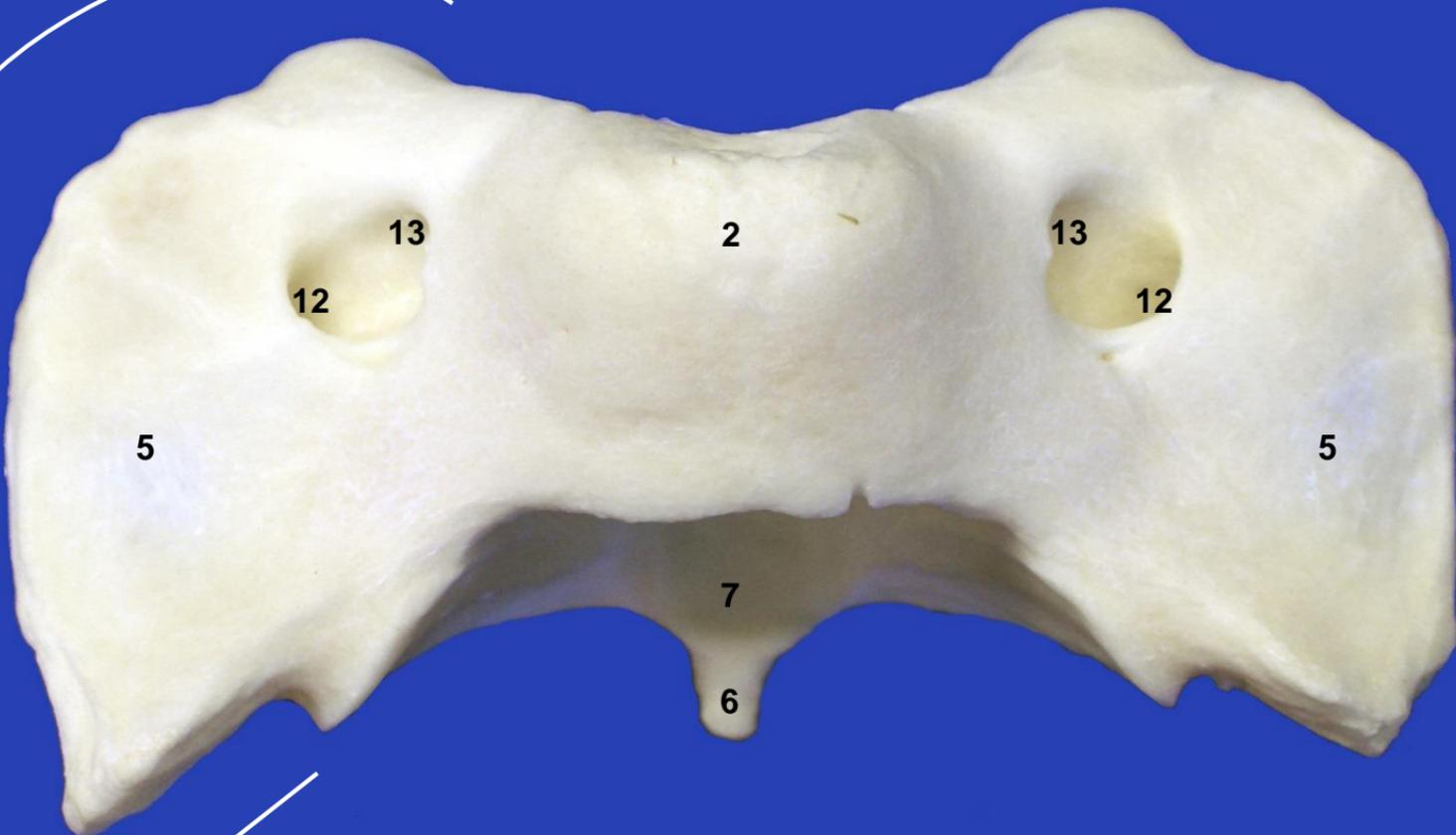

Atlas. Vista dorsal



8

1

1

11

12

12

11

6

10

10

**Atlas. Vista ventral**

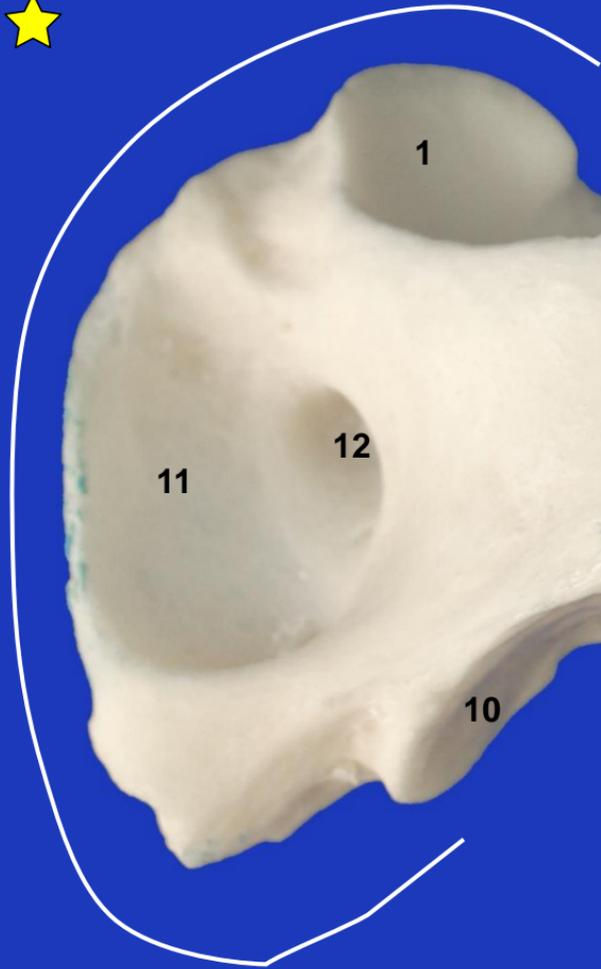

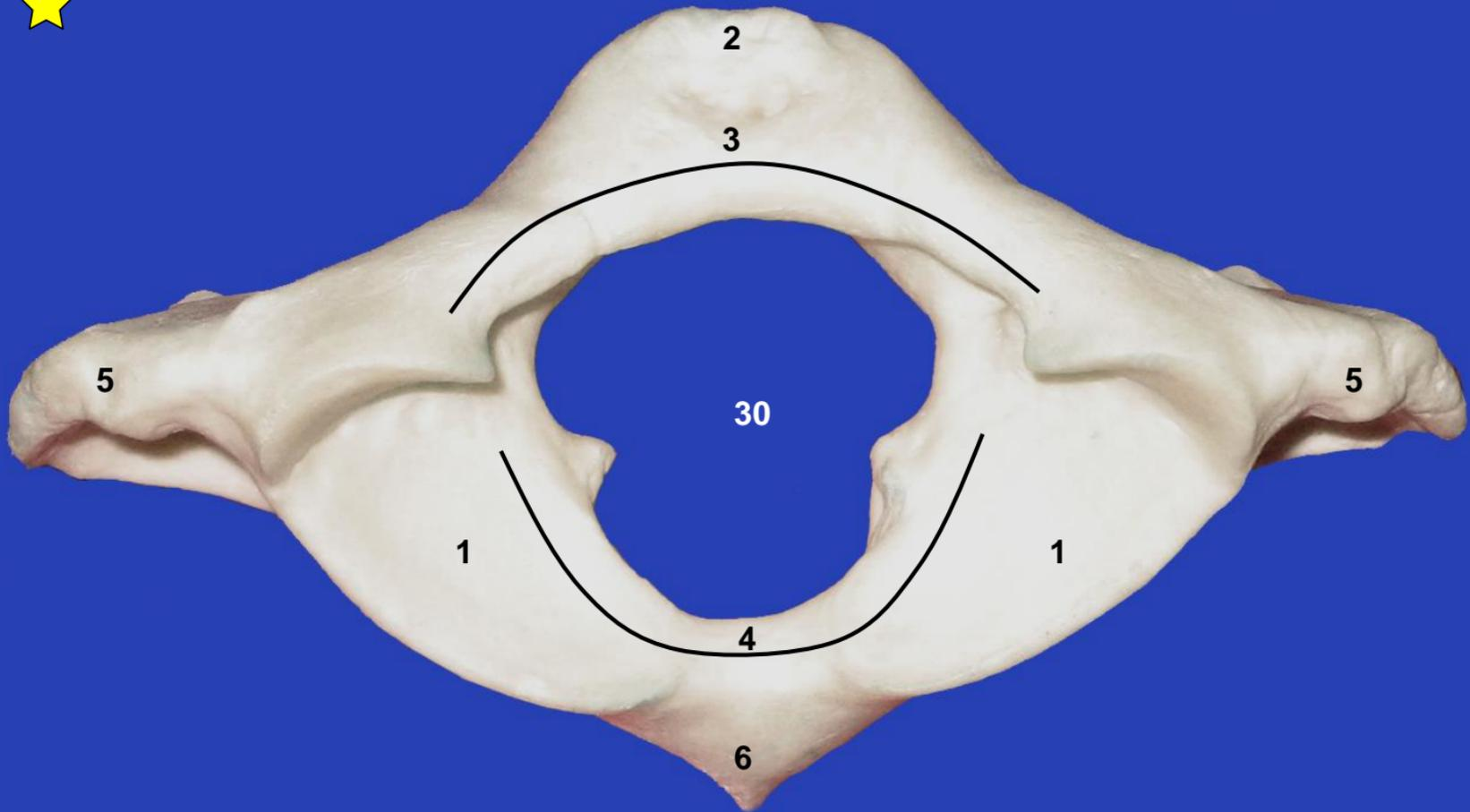

**Atlas. Vista craneal**



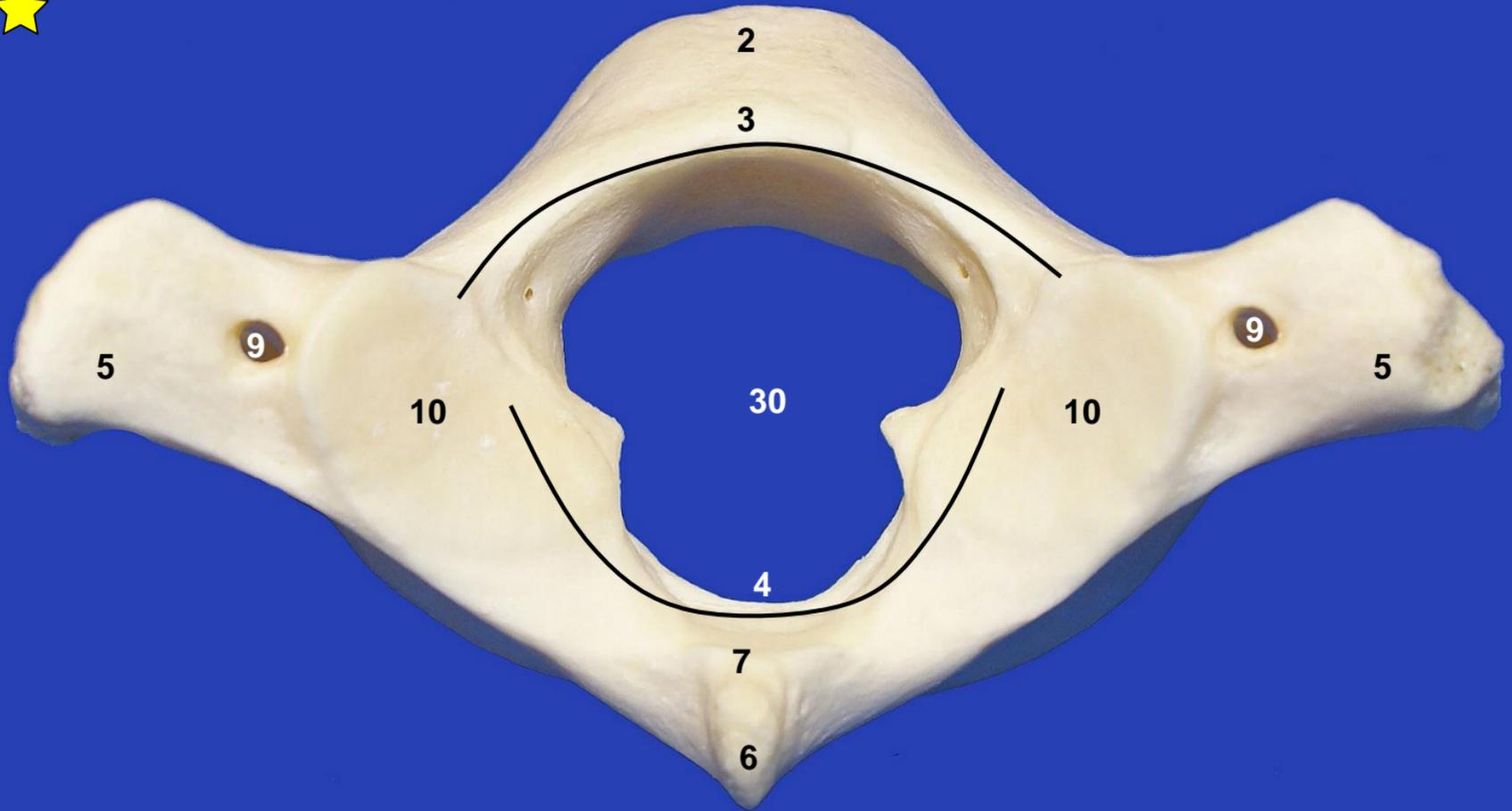

**Atlas. Vista caudal**



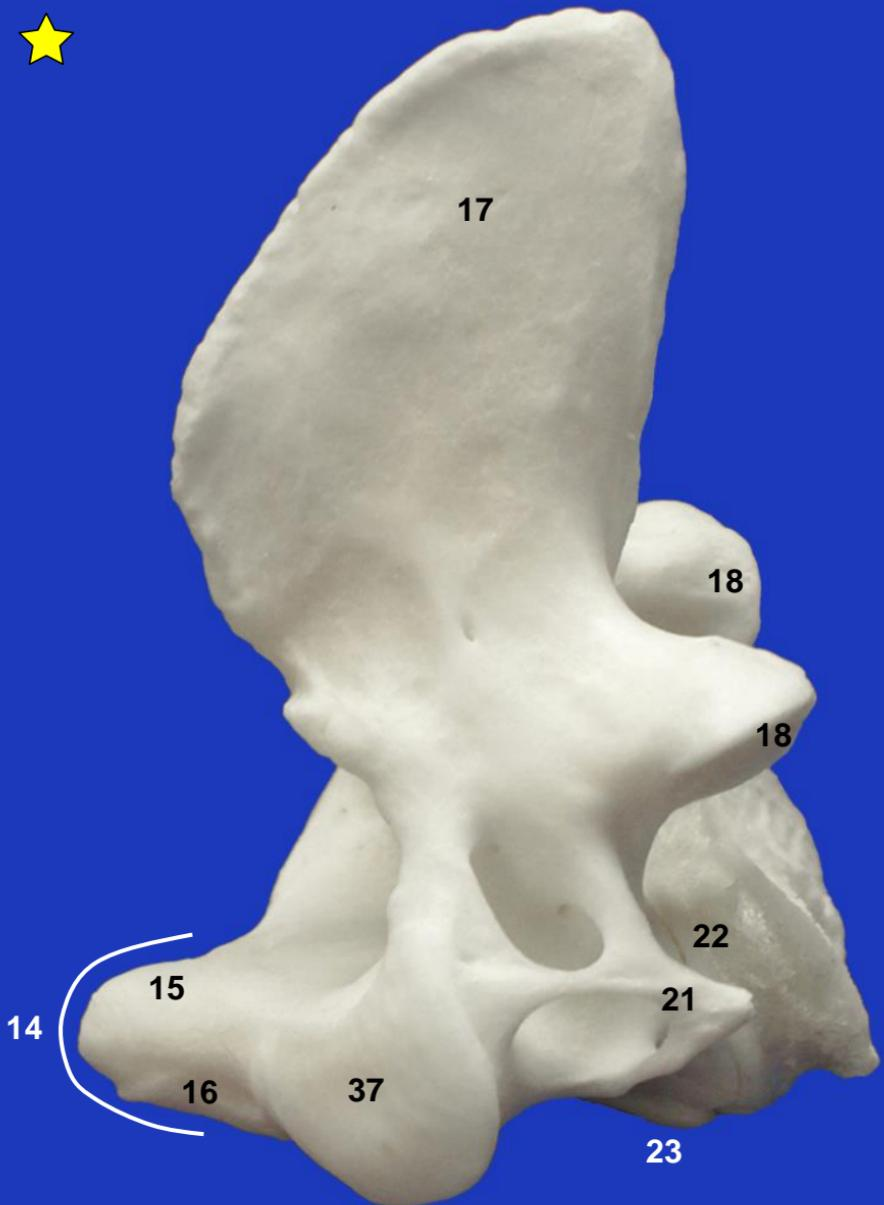

**Axis. Vista lateral izquierda**



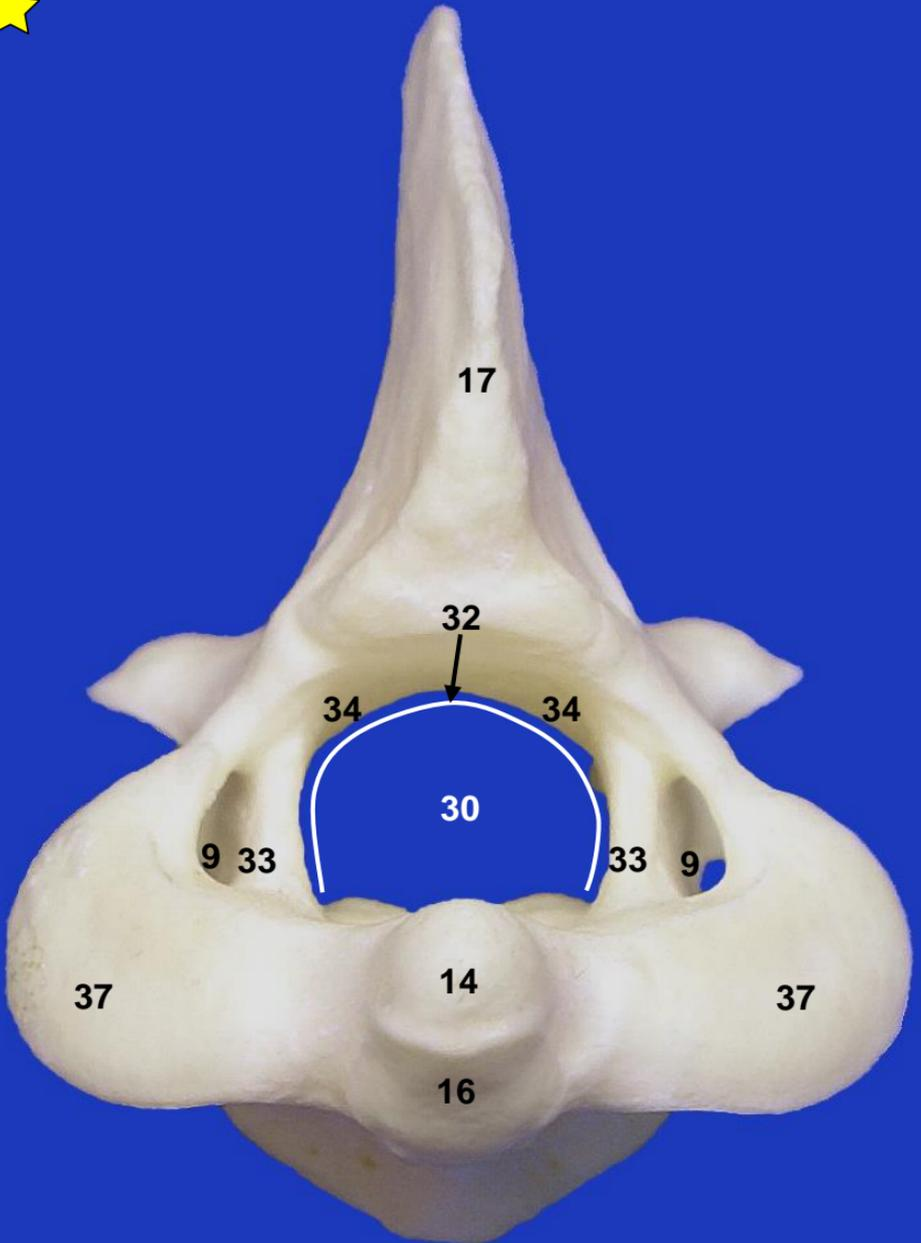

Axis. Vista craneal



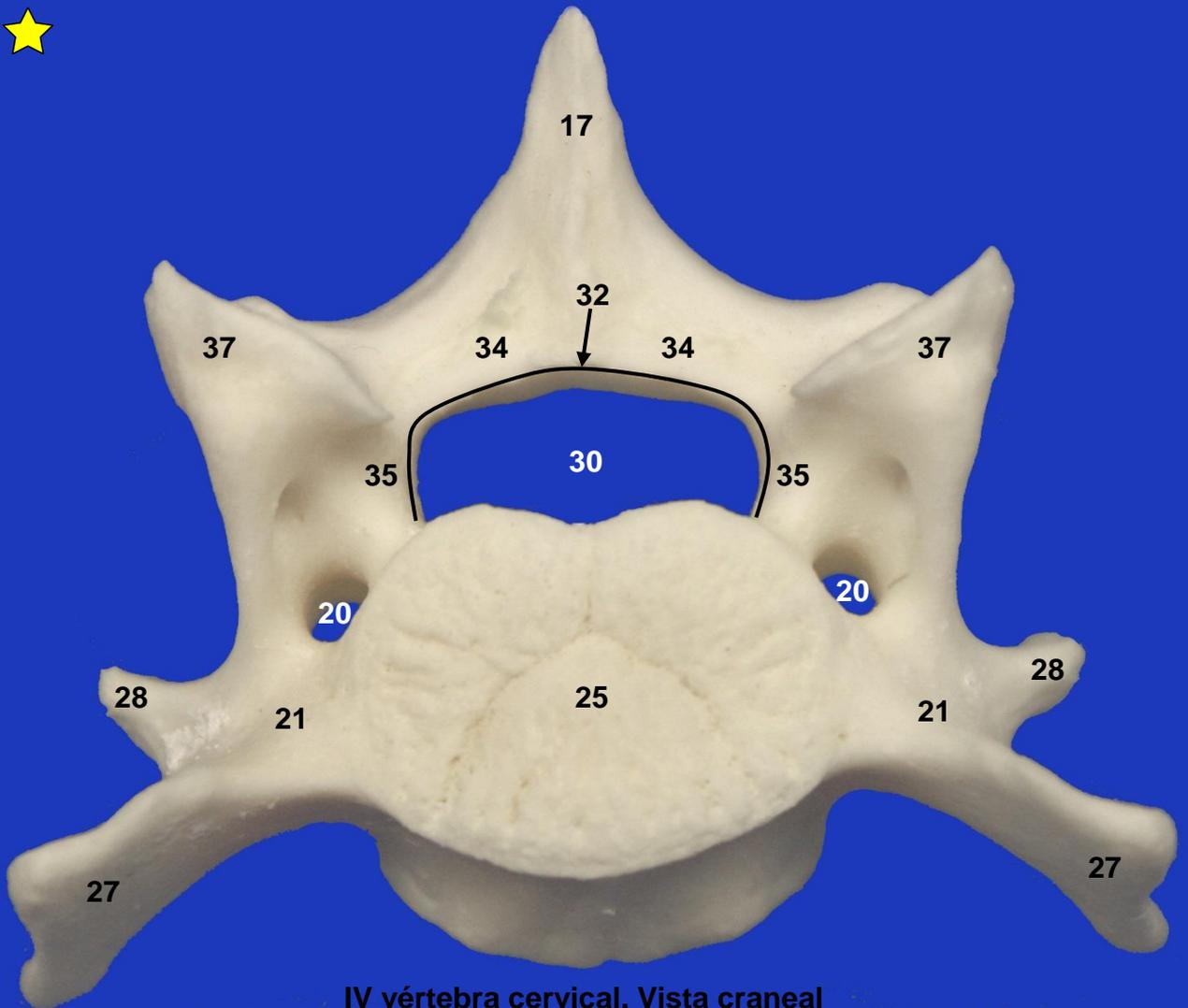

IV vértebra cervical. Vista craneal



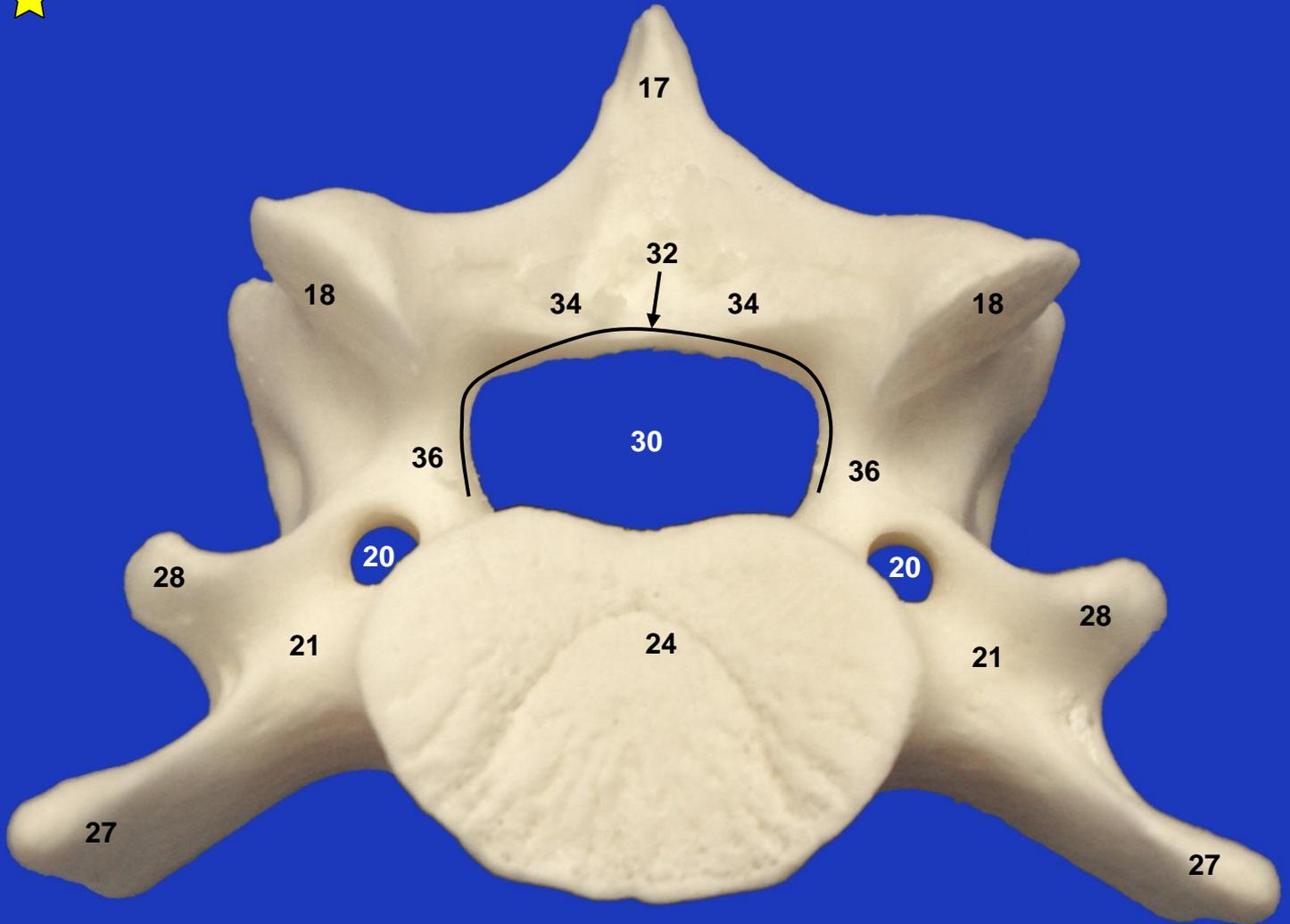

IV vértebra cervical. Vista caudal



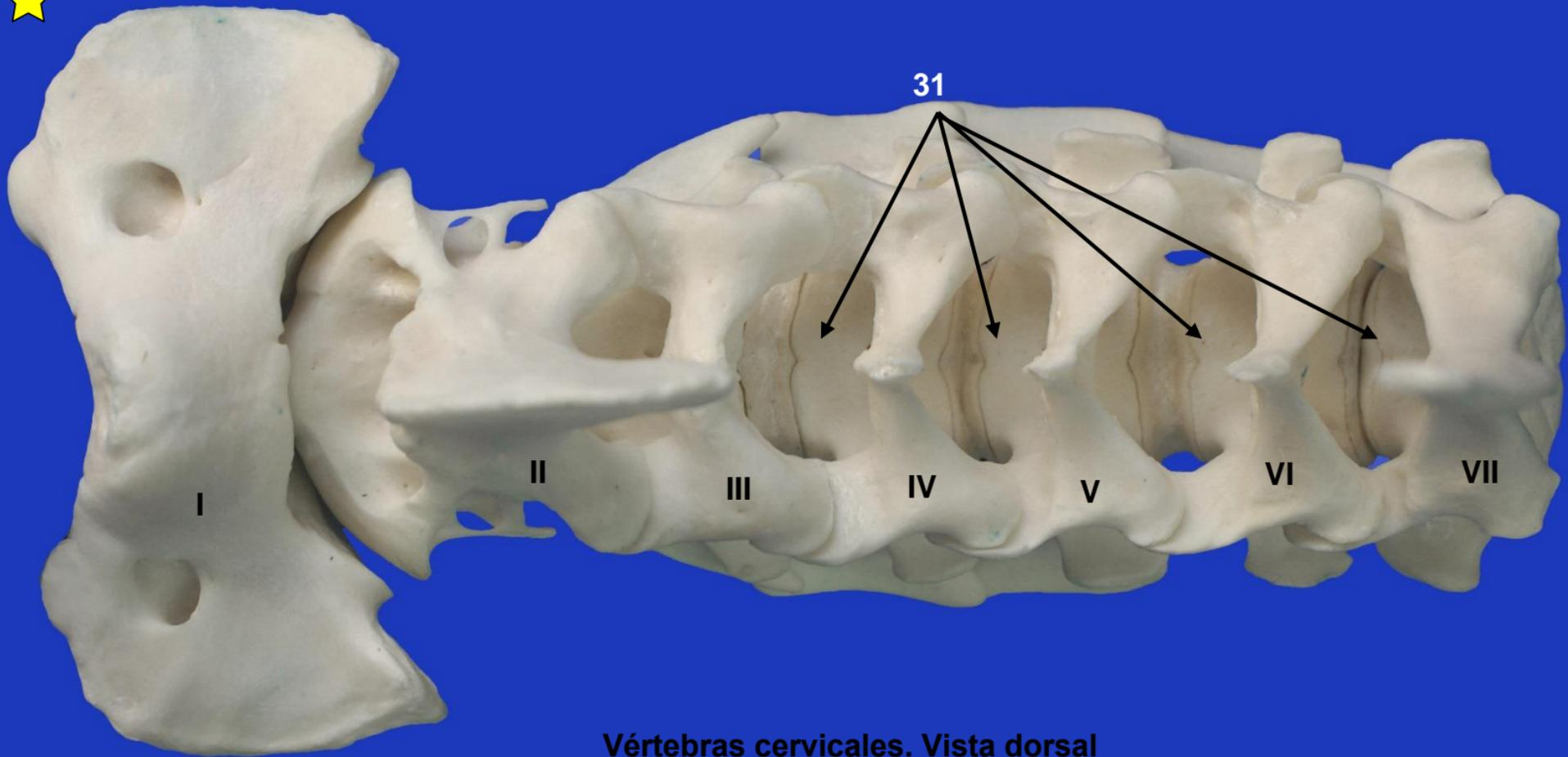

**Vértebras cervicales. Vista dorsal**



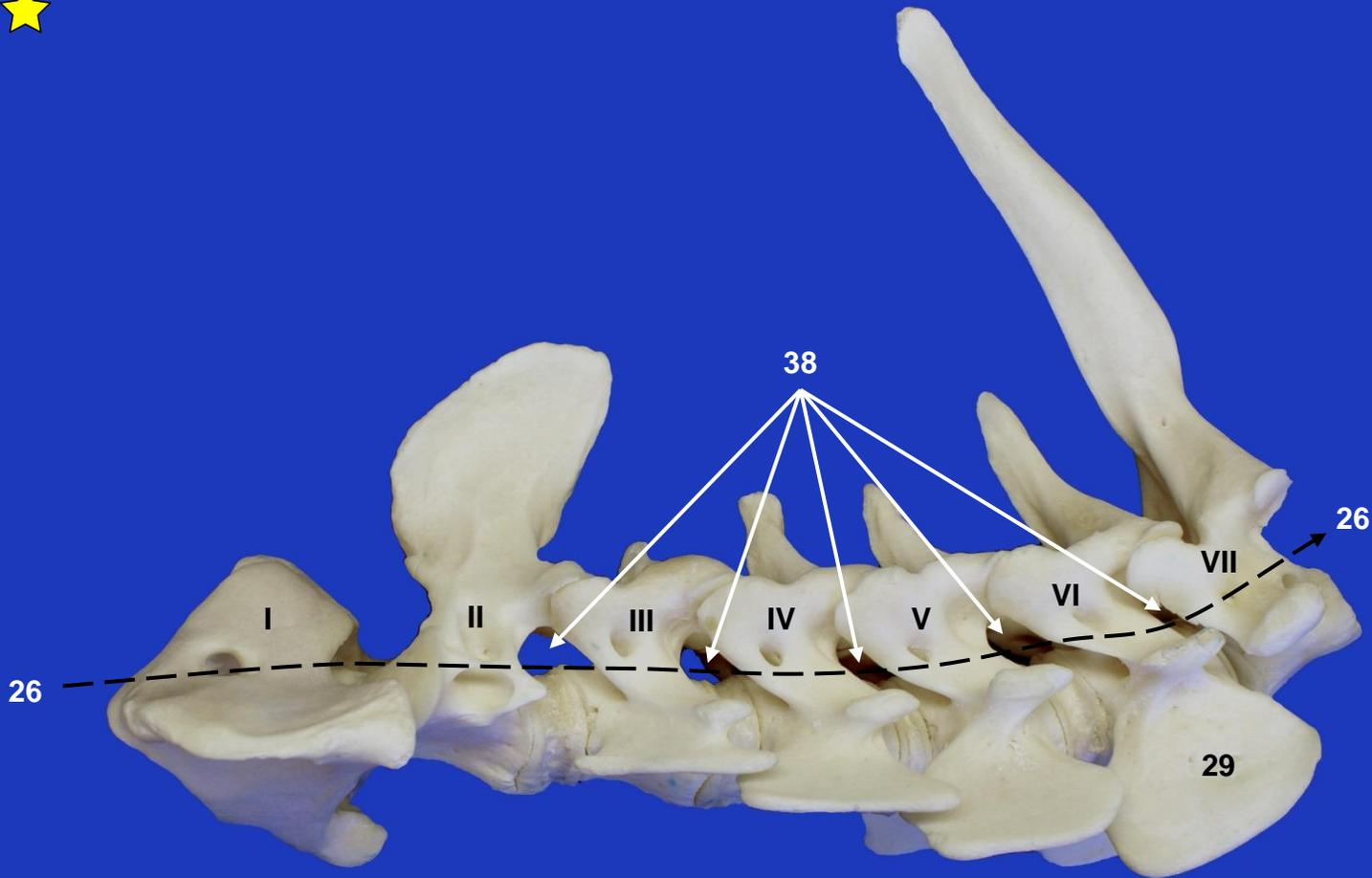

Vértebras cervicales. Vista lateral izquierda



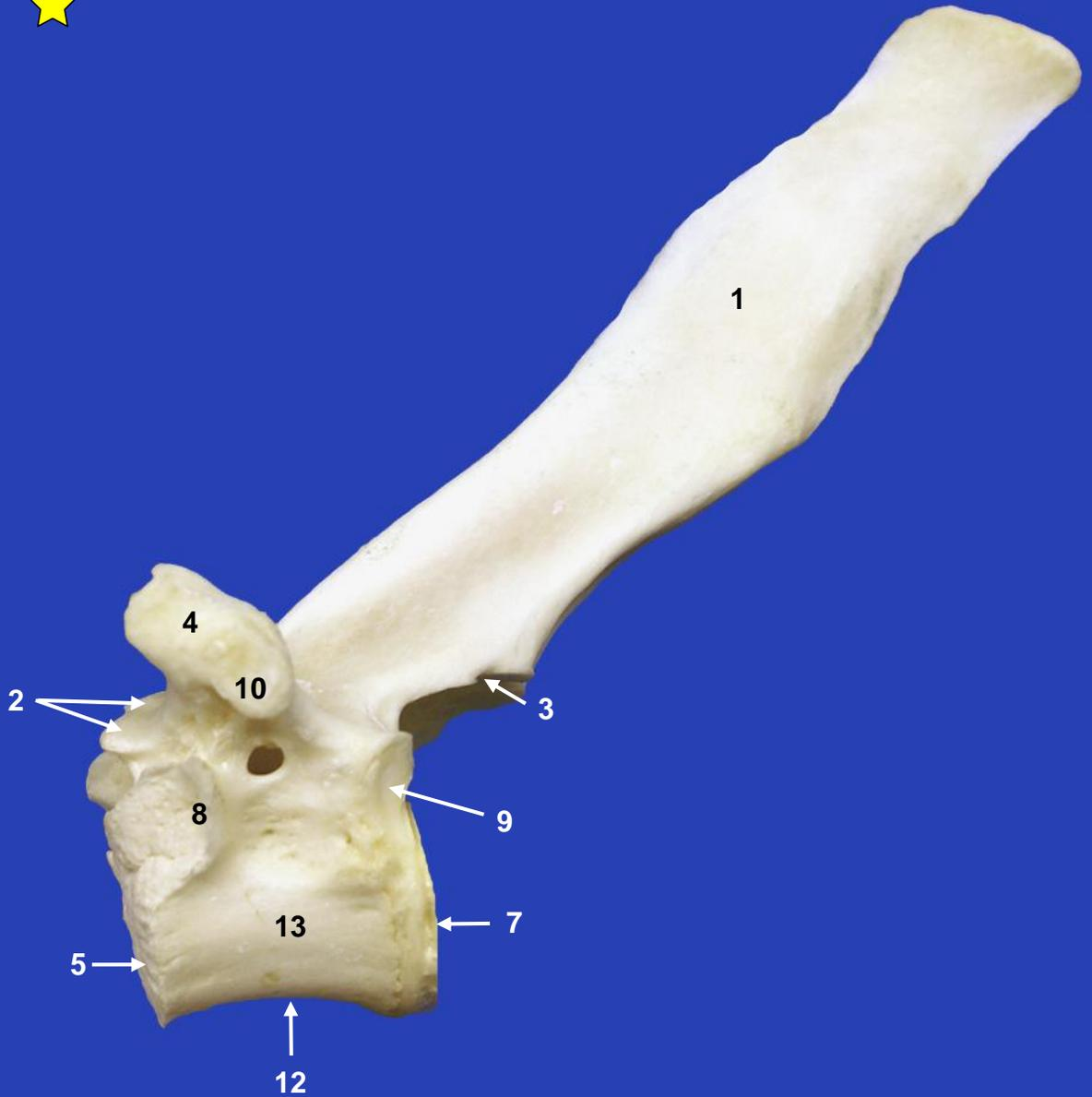

Vértebra torácica. Vista lateral izquierda



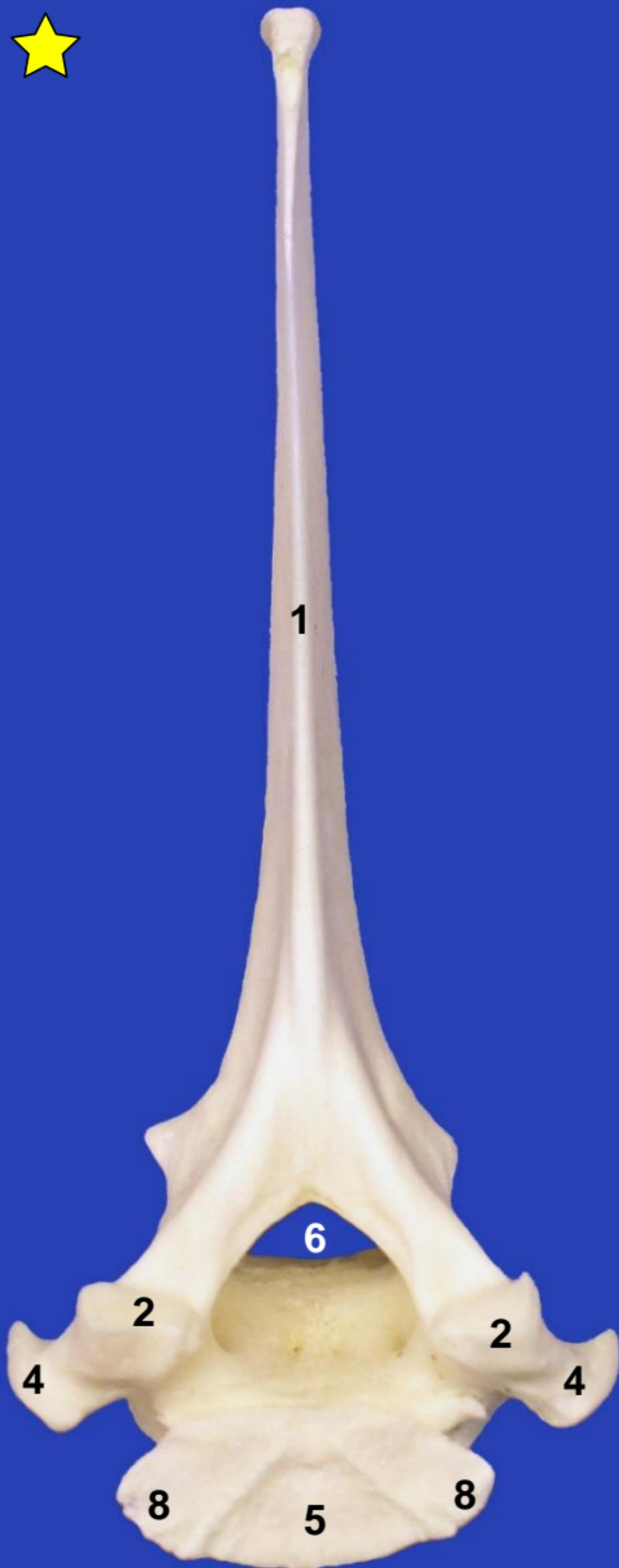

**Vértebra torácica. Vista craneal**



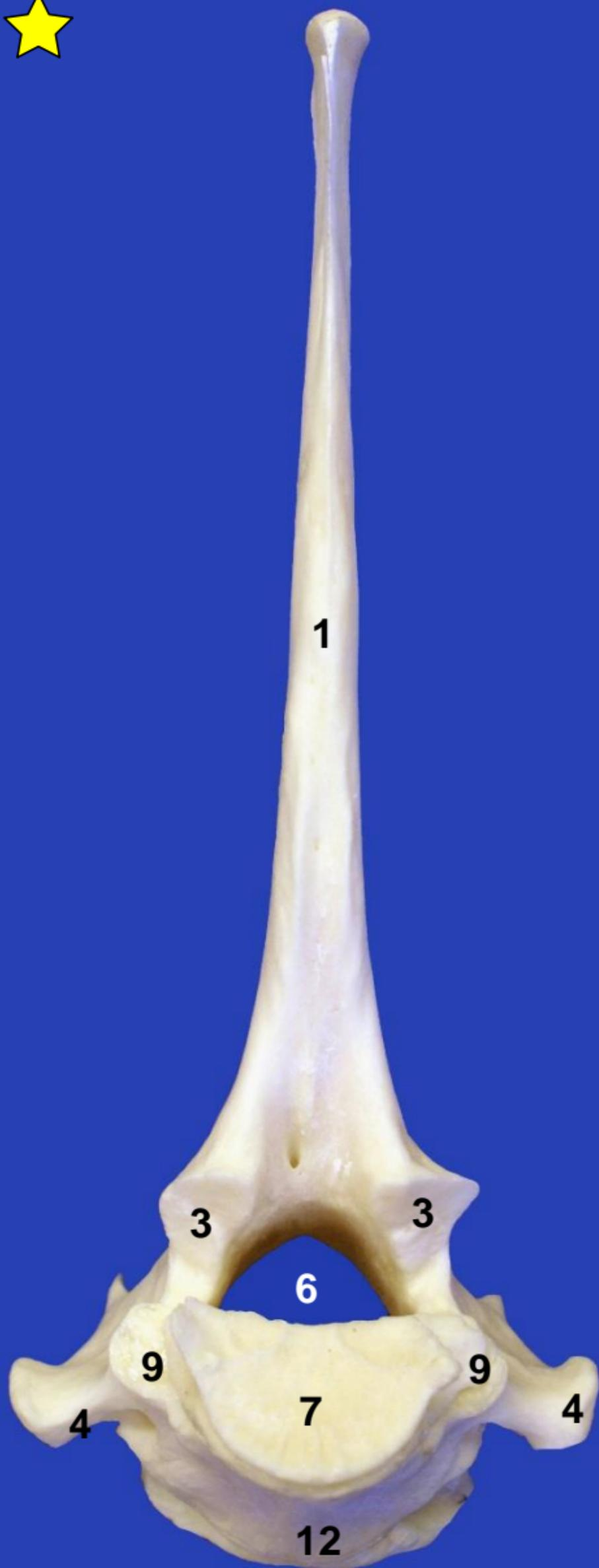

**Vértebra torácica. Vista caudal**



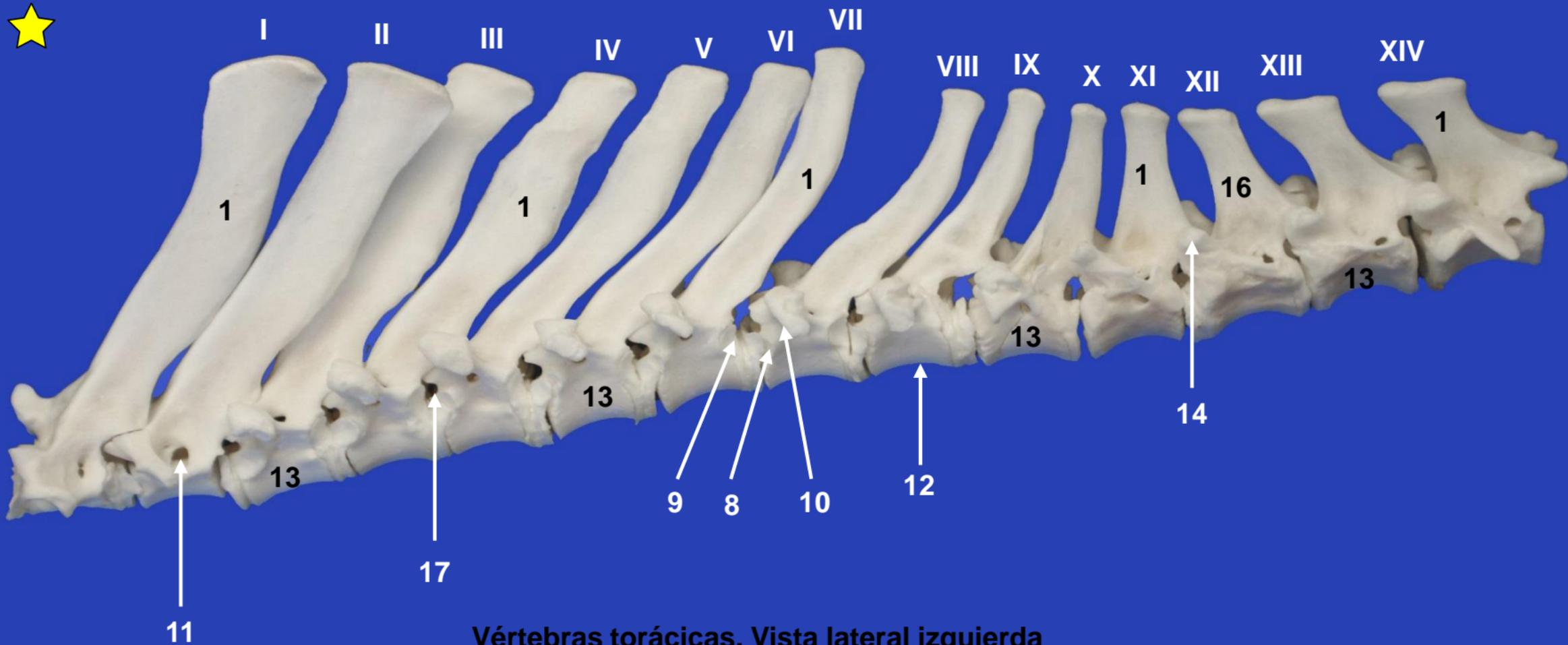

Vértebras torácicas. Vista lateral izquierda



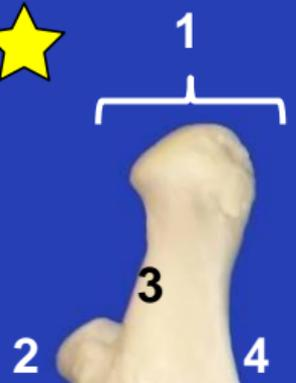

5

6

**Costilla. Vista lateral**



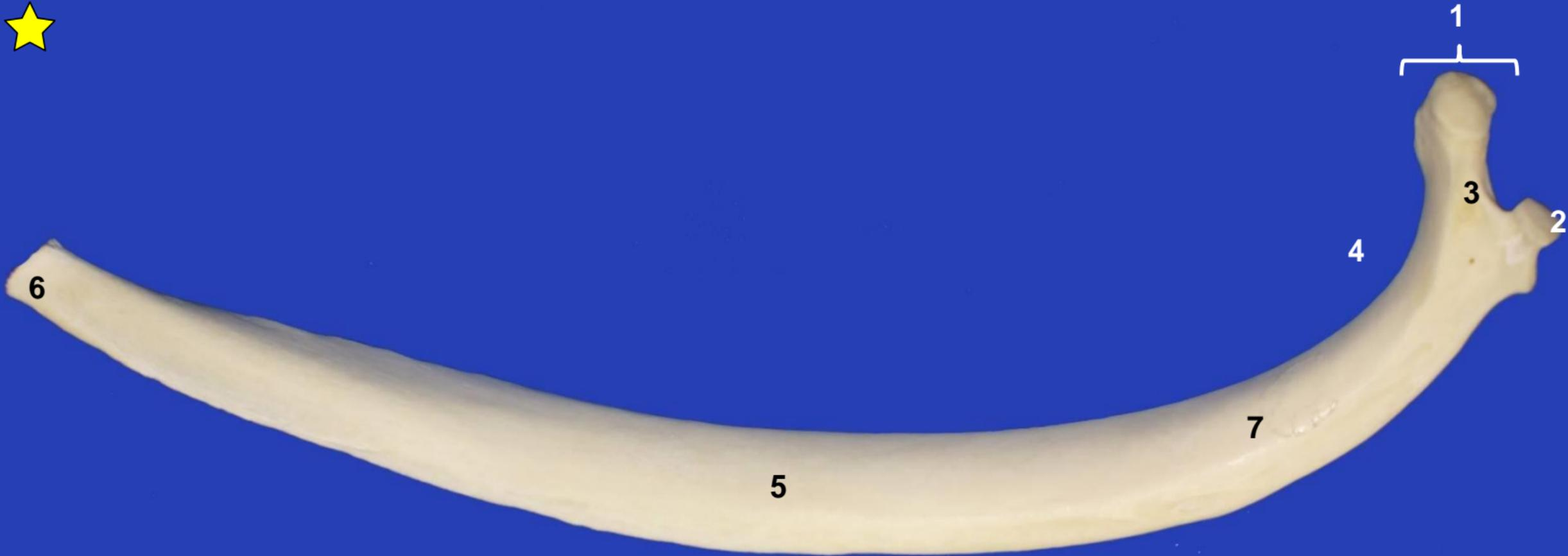

**Costilla. Vista medial**



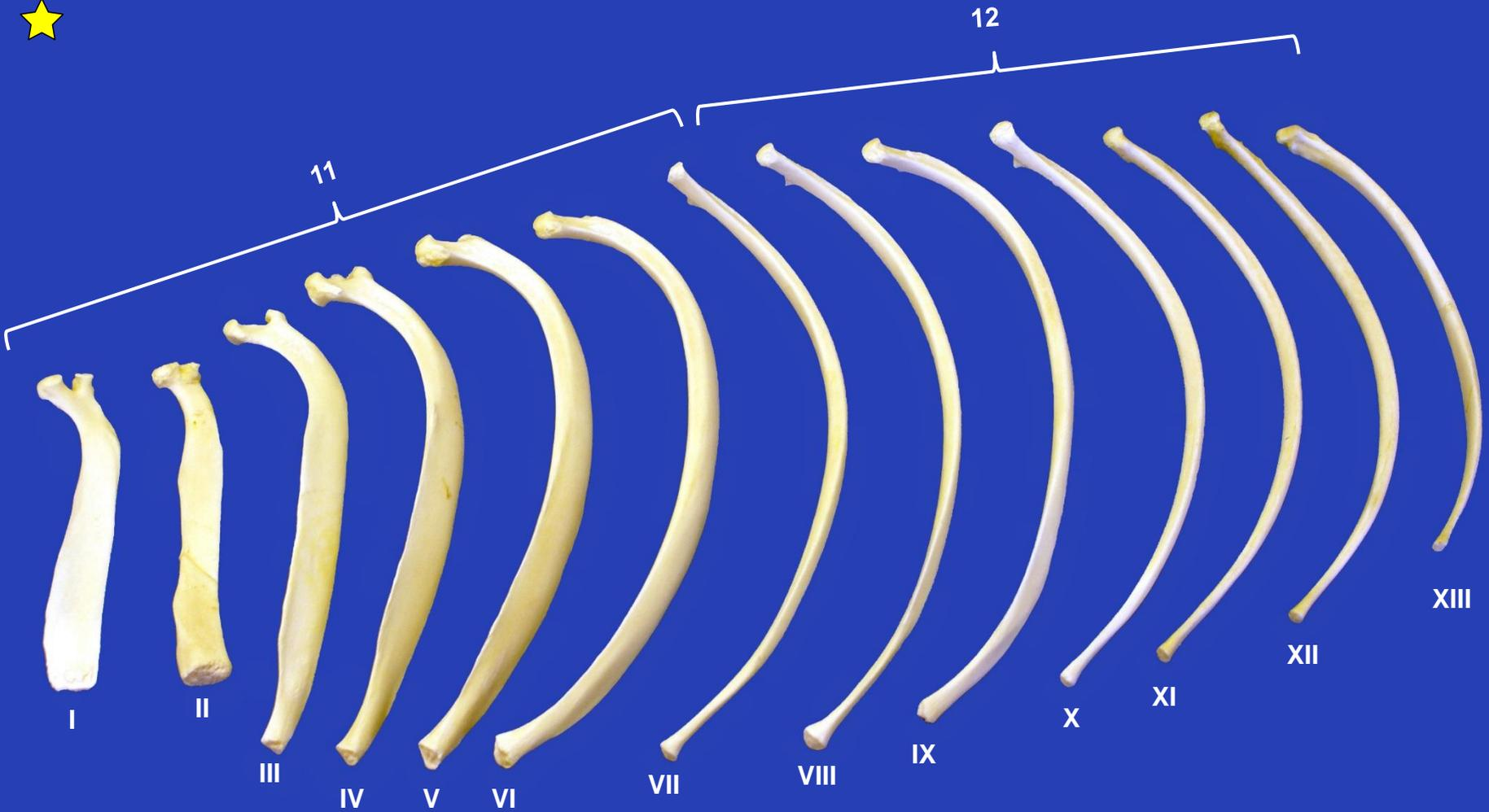

Secuencia de costillas. Vista lateral izquierda



1

2

3



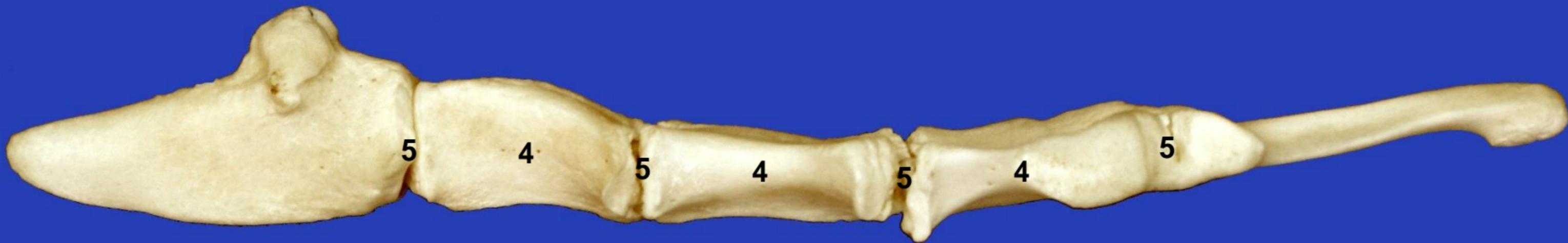

Esternón. Vista lateral izquierda



1

2

3



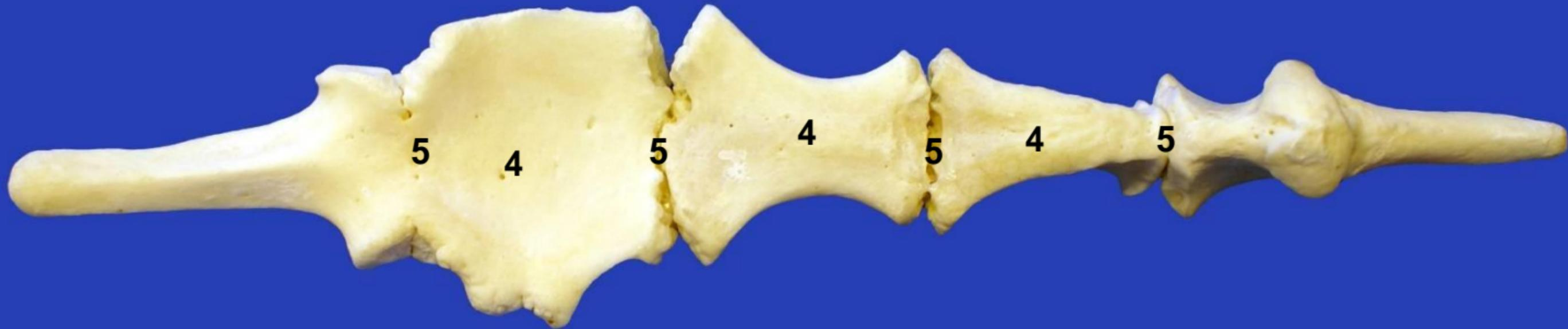

**Esternón. Vista dorsal**



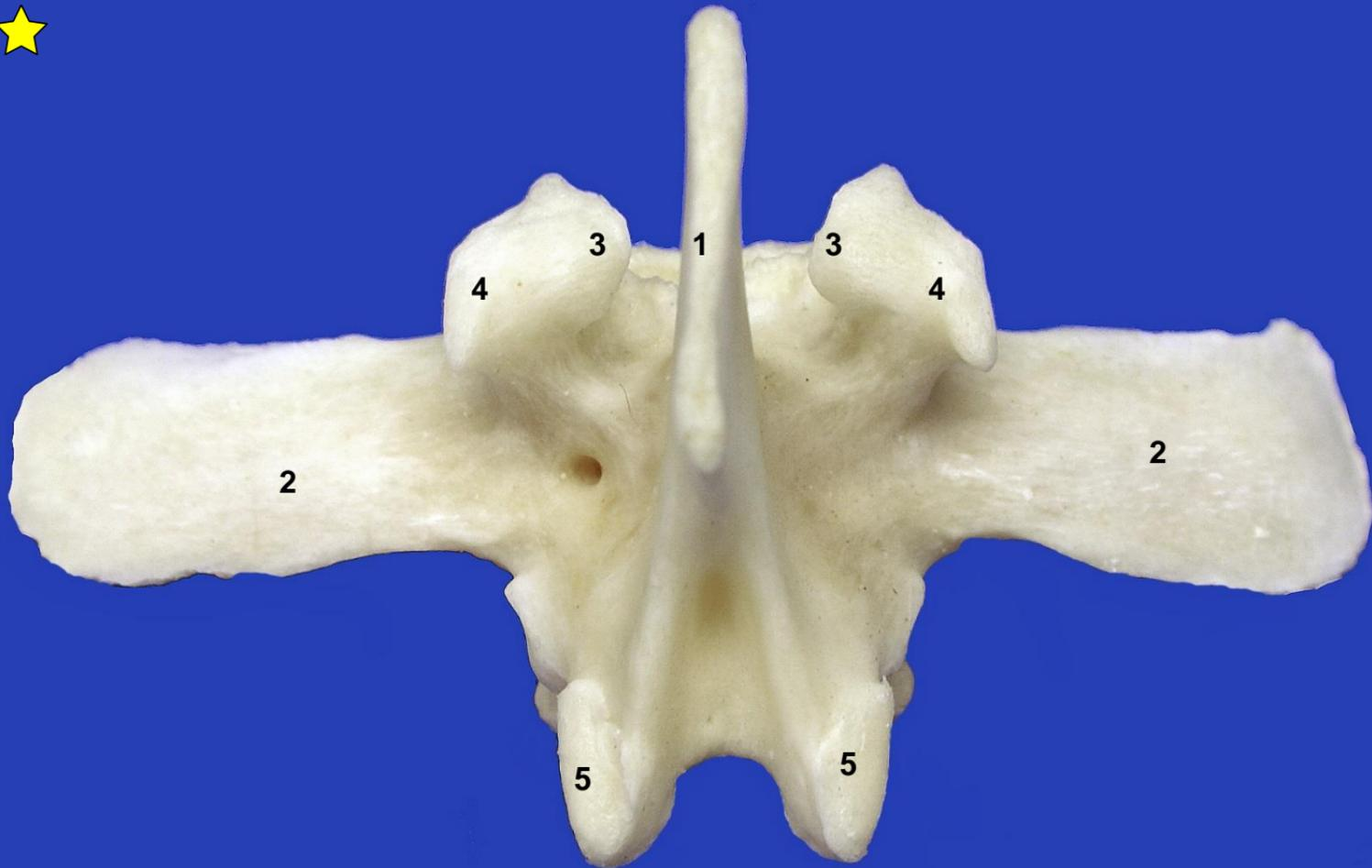

Vértebra lumbar. Vista dorsal



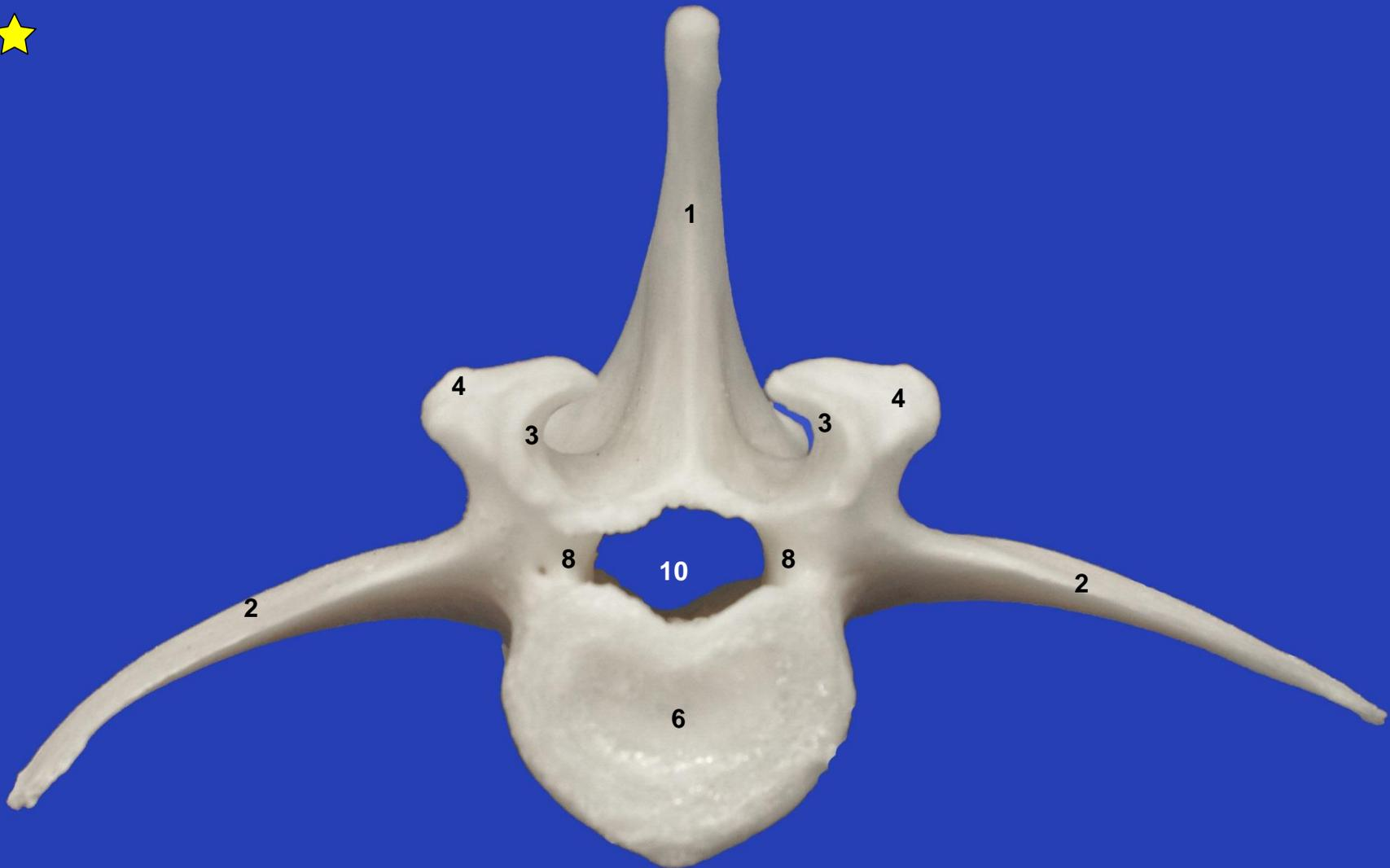

Vértebra lumbar. Vista craneal



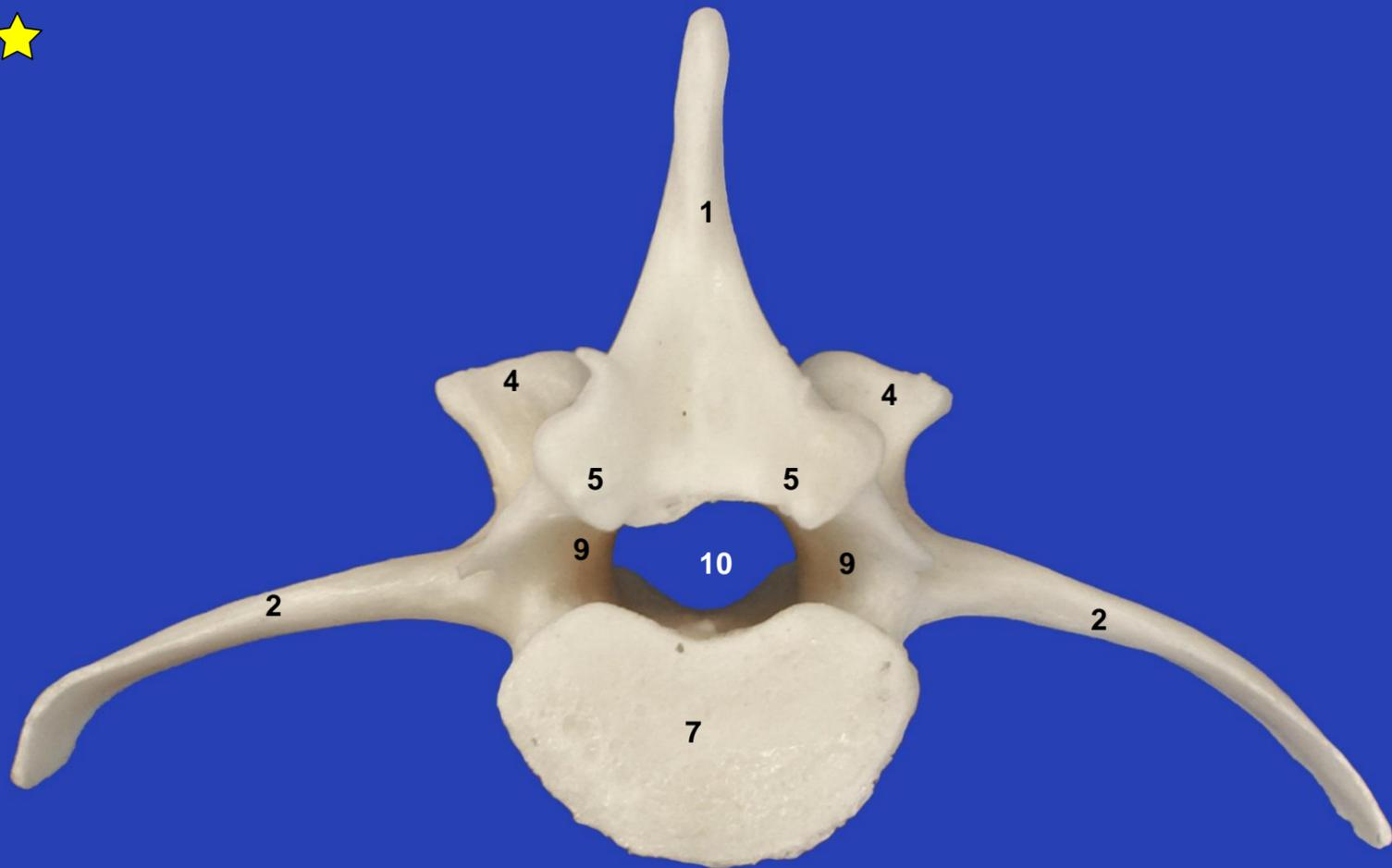

Vértebra lumbar. Vista caudal



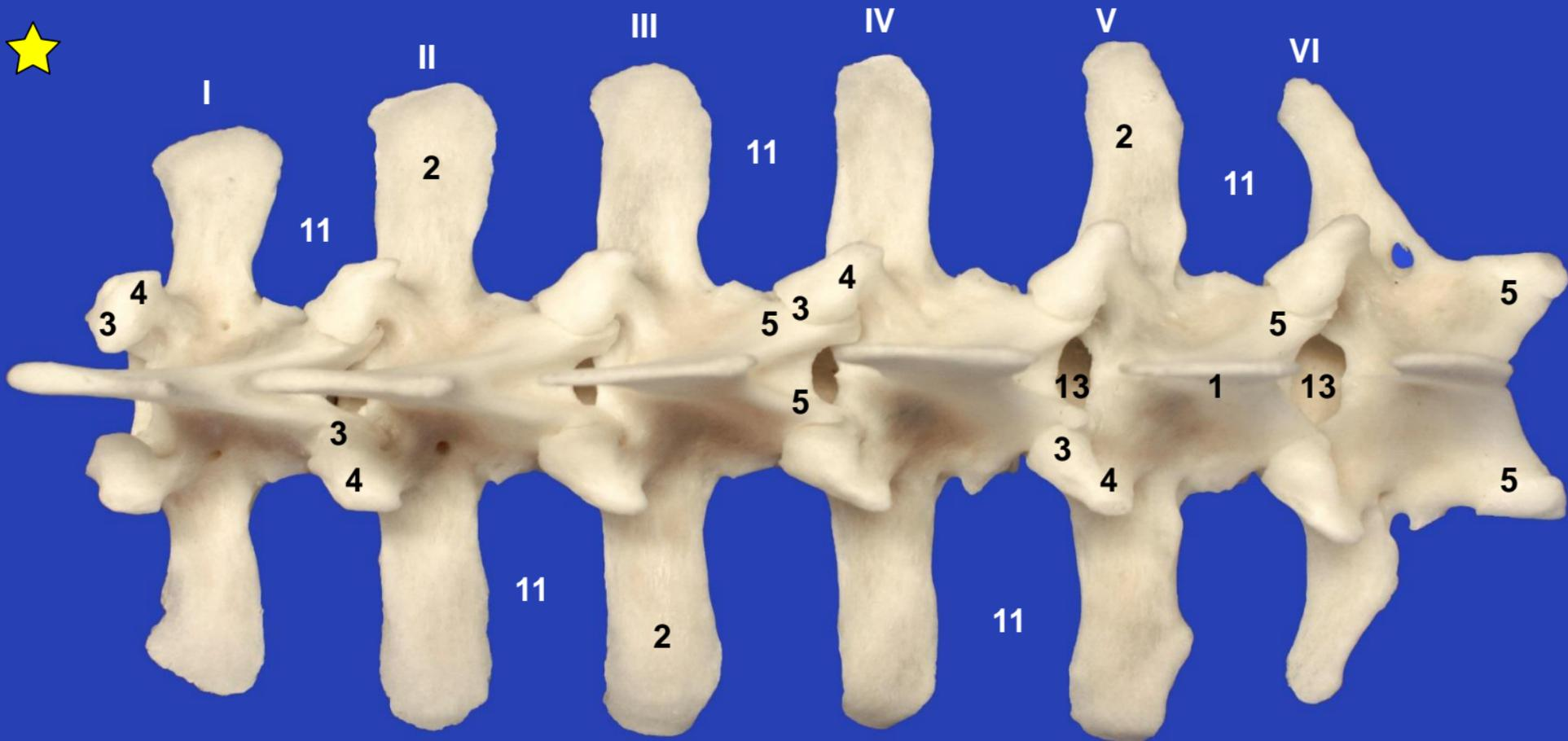

**Vértebras lumbares. Vista dorsal**



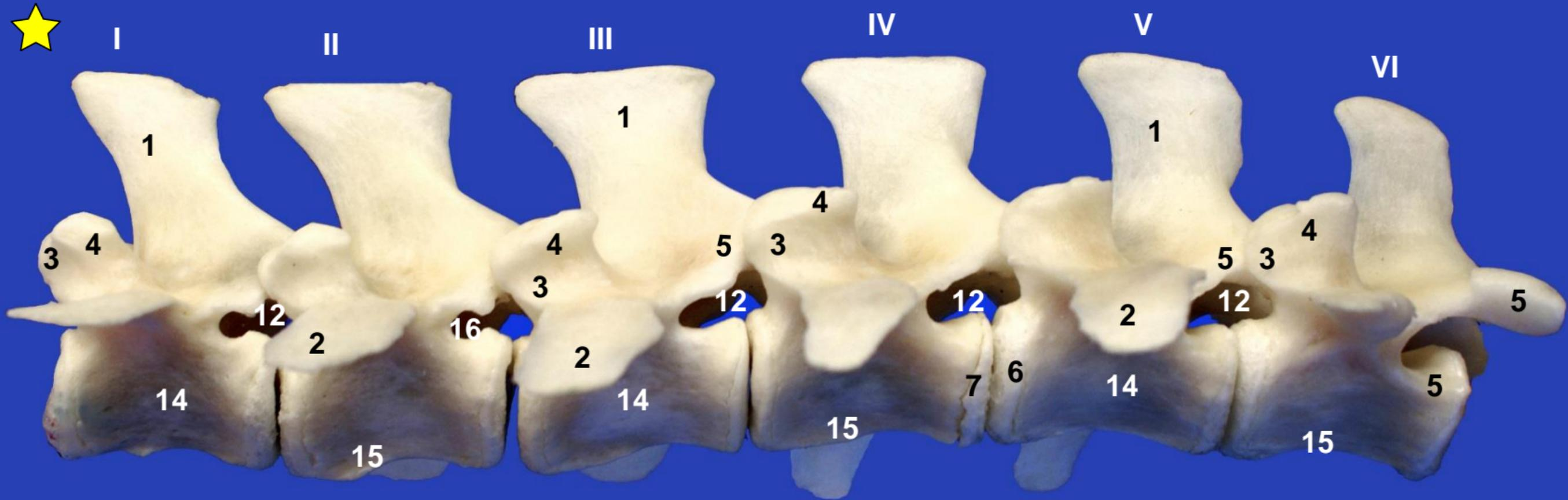

**Vértebras lumbares. Vista lateral izquierda**



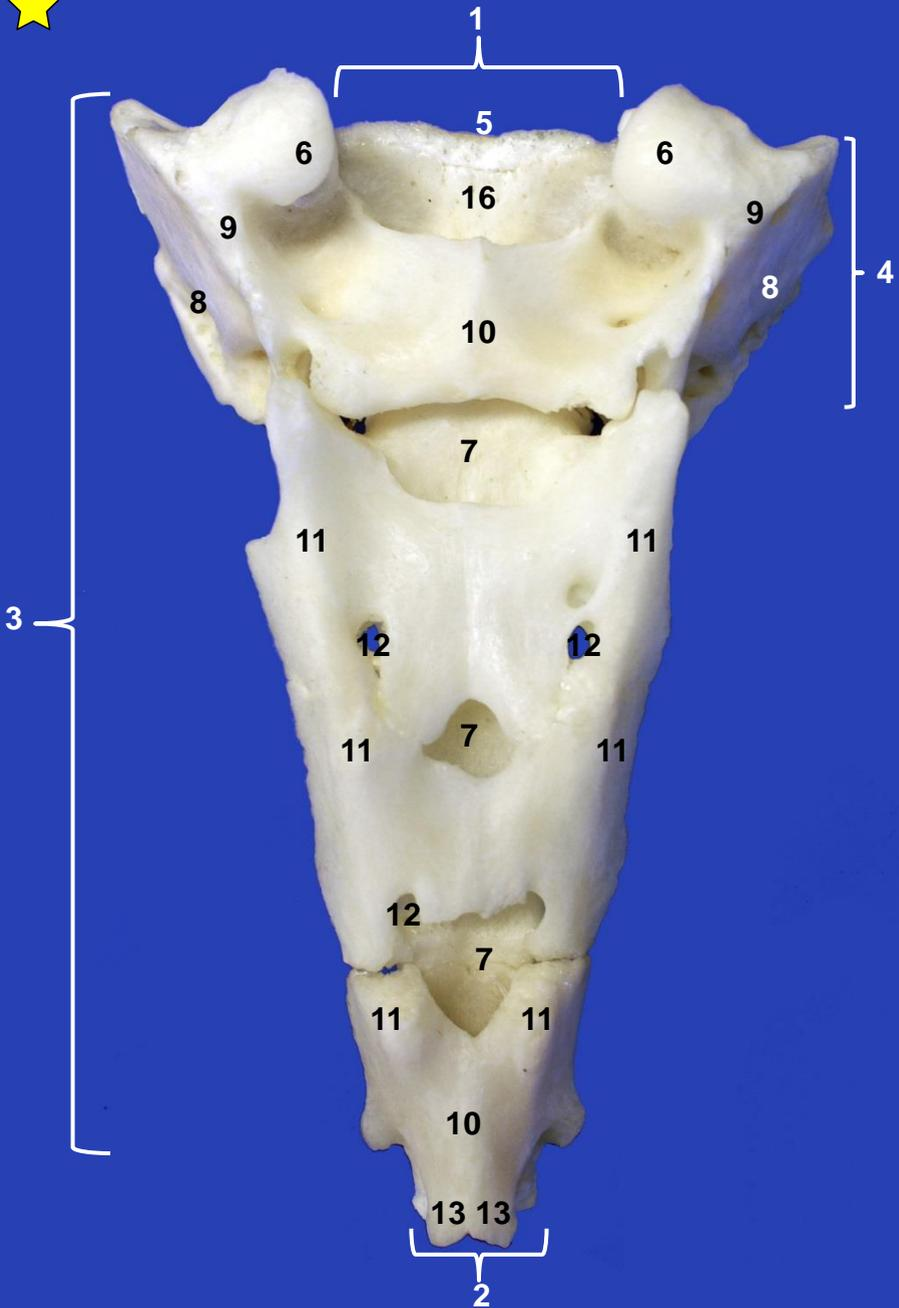

Sacro. Vista dorsal



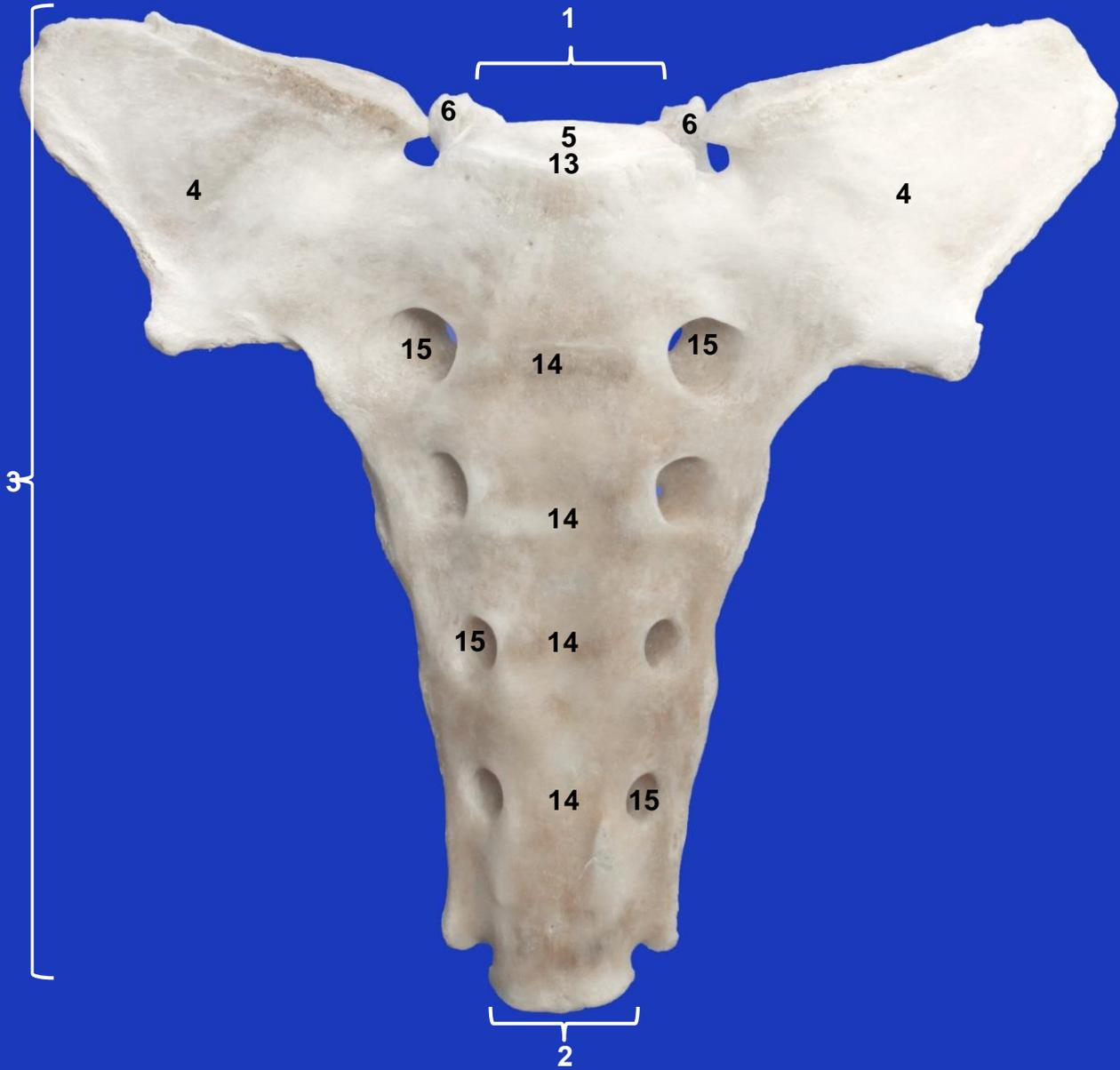

Sacro. Vista ventral



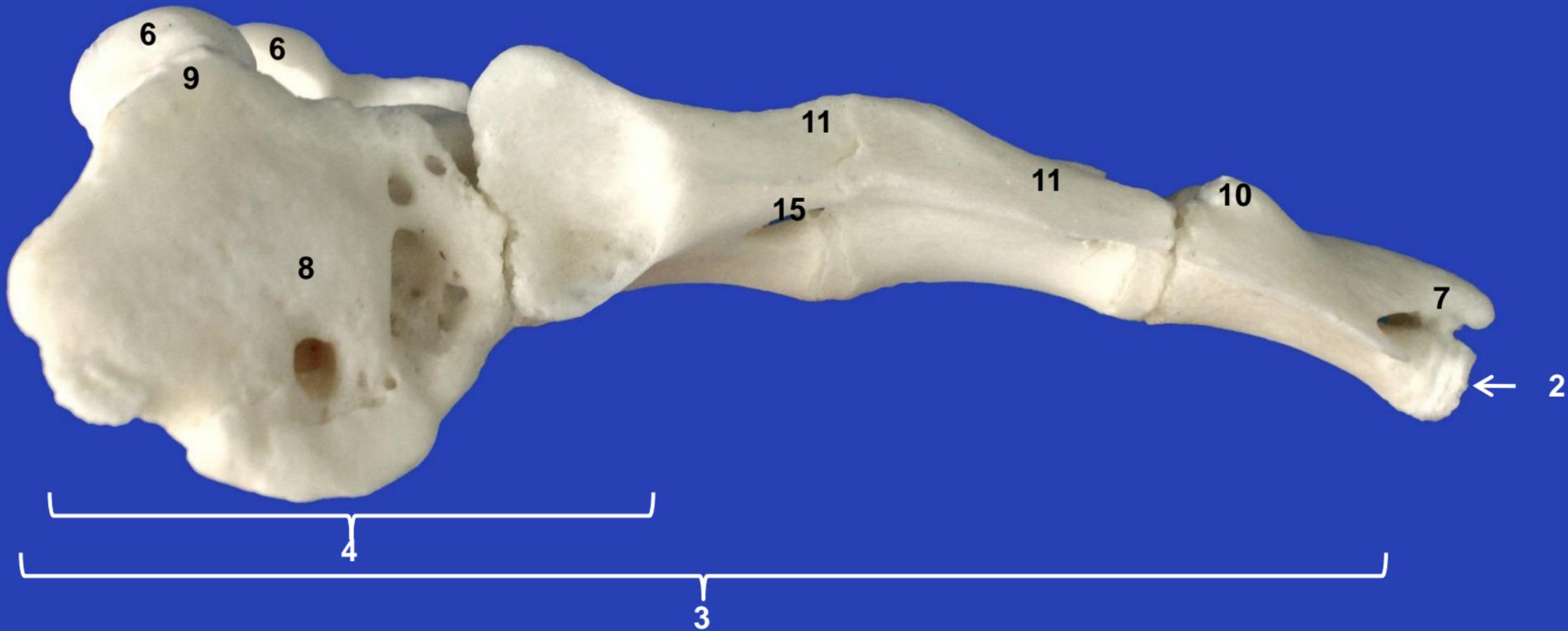

Sacro. Vista lateral izquierda





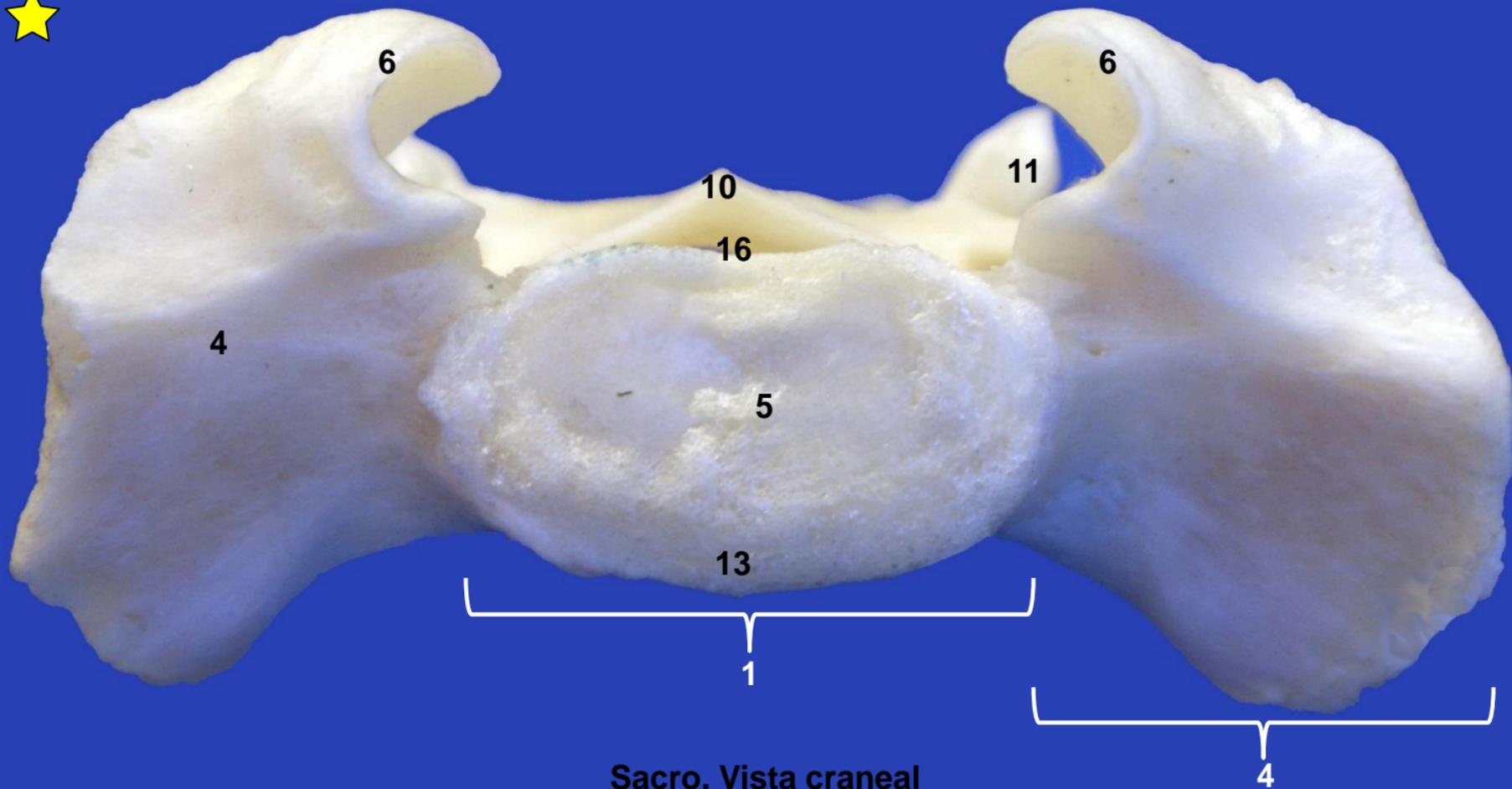

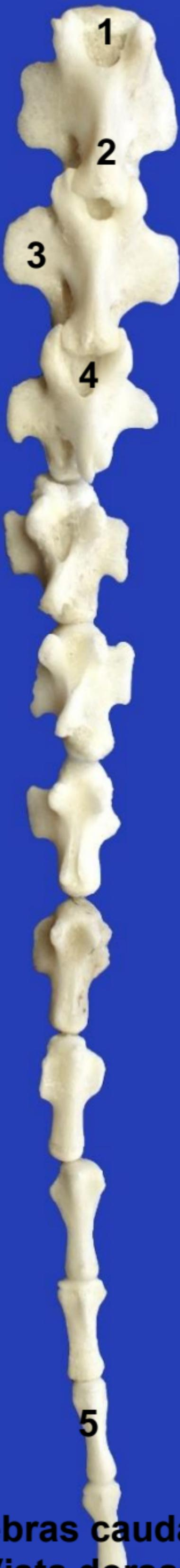

**Vértebras caudales.  
Vista dorsal**