Sección Departamental de Anatomía y Embriología
Facultad de Veterinaria UCM

ESQUELETO AXIAL
PERRO

Este obra está bajo una licencia de Creative Commons Reconocimiento-NoComercial-SinObraDerivada 4.0 Internacional.

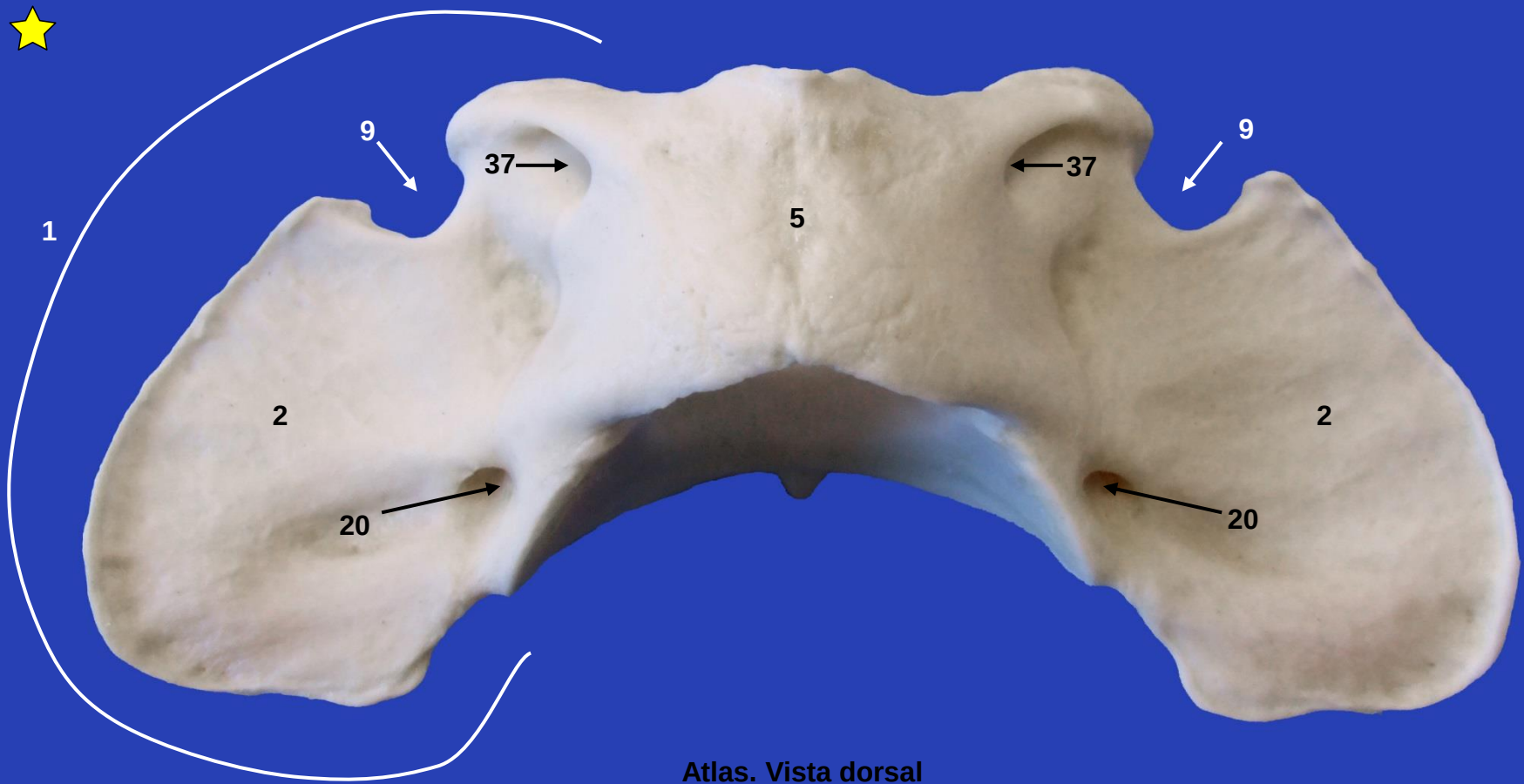

Atlas. Vista dorsal

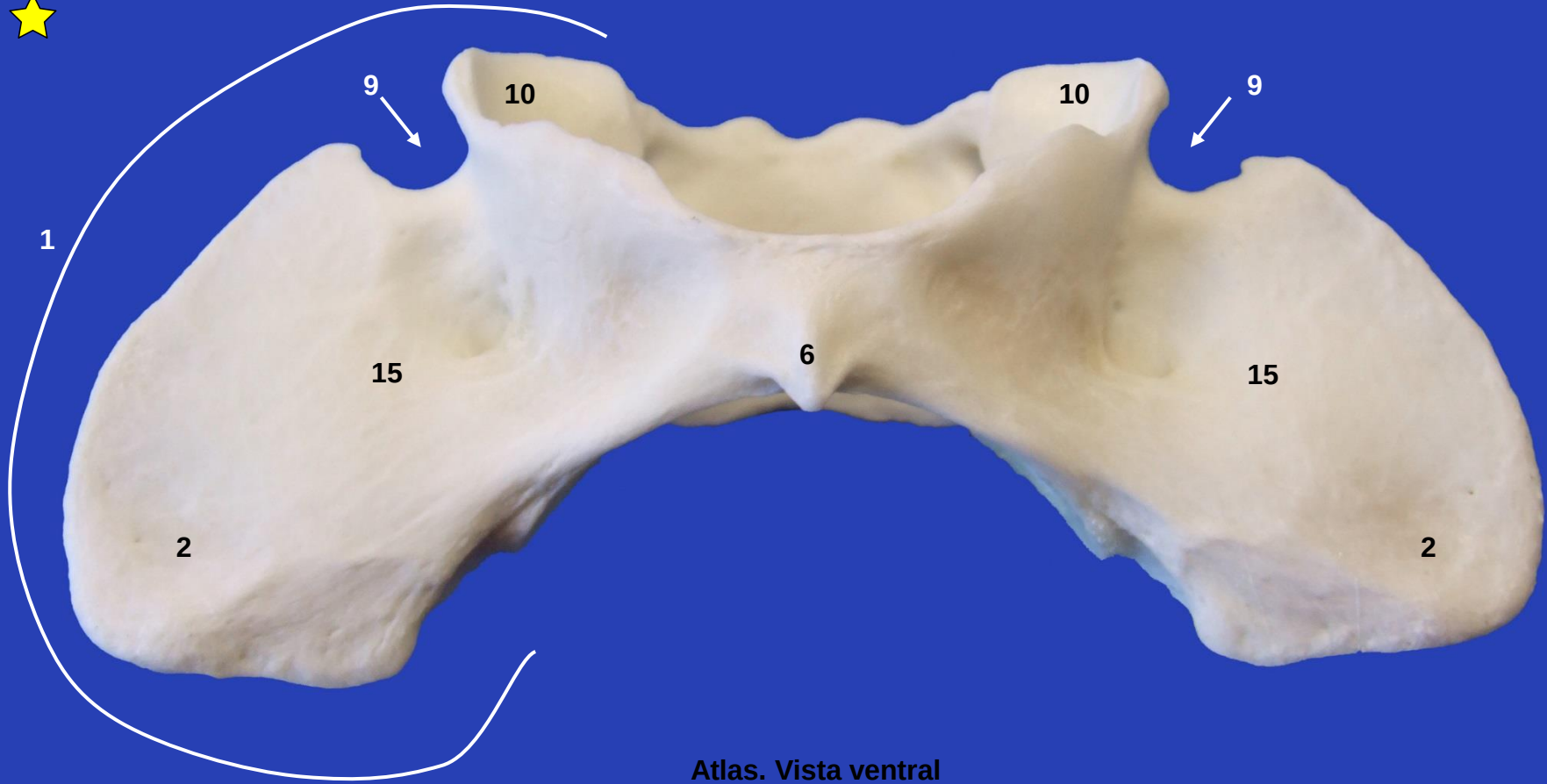

Atlas. Vista ventral

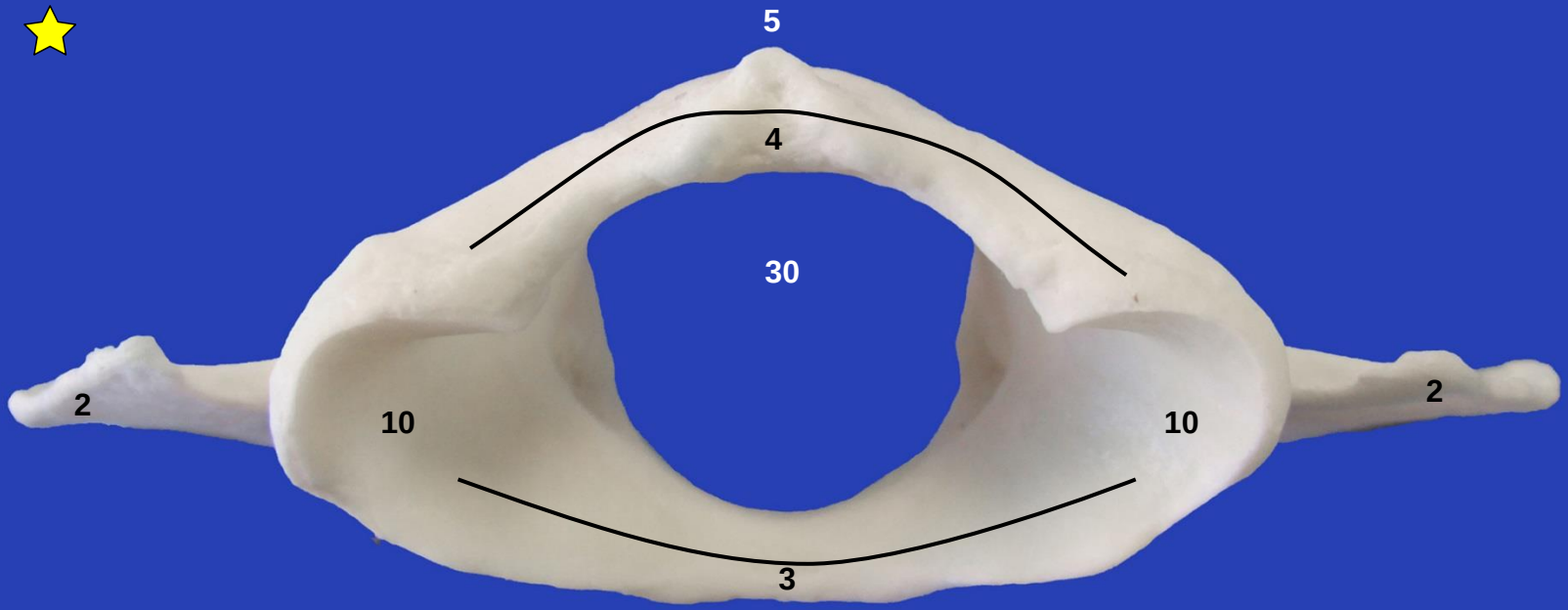

Atlas. Vista craneal

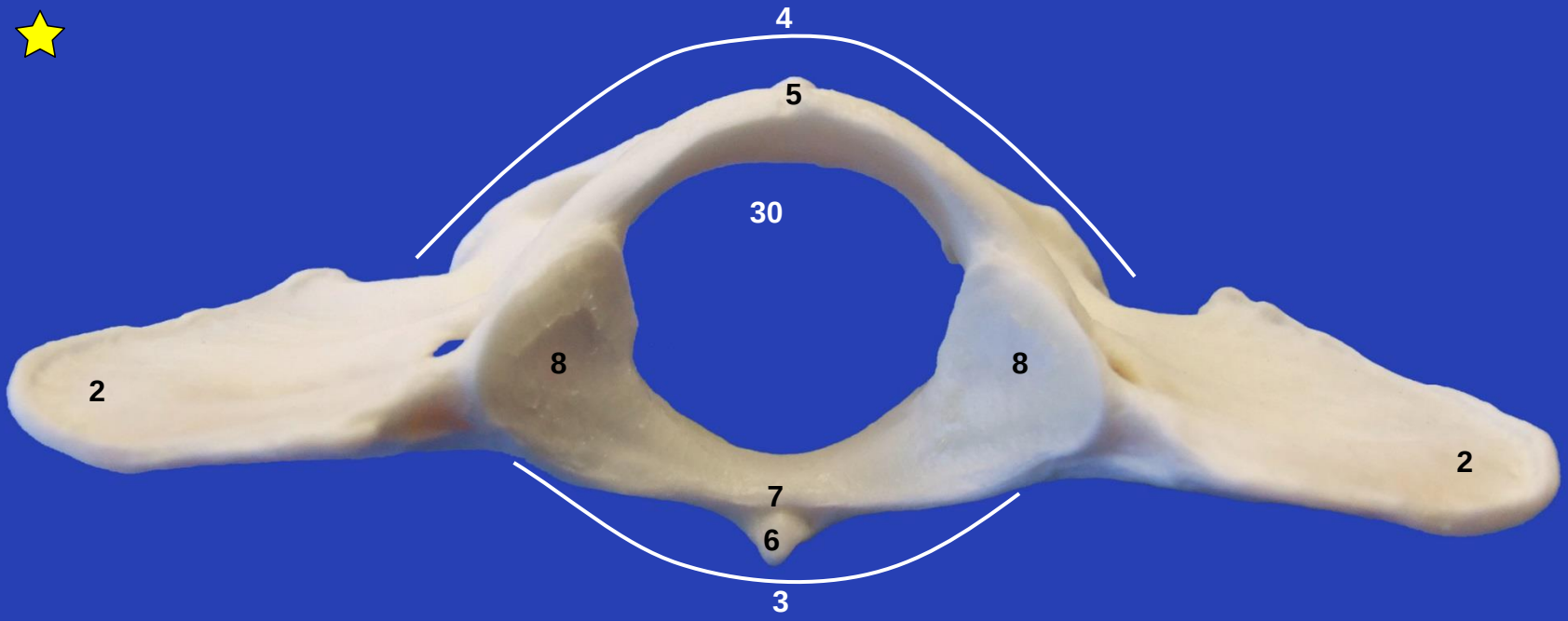

Atlas. Vista caudal

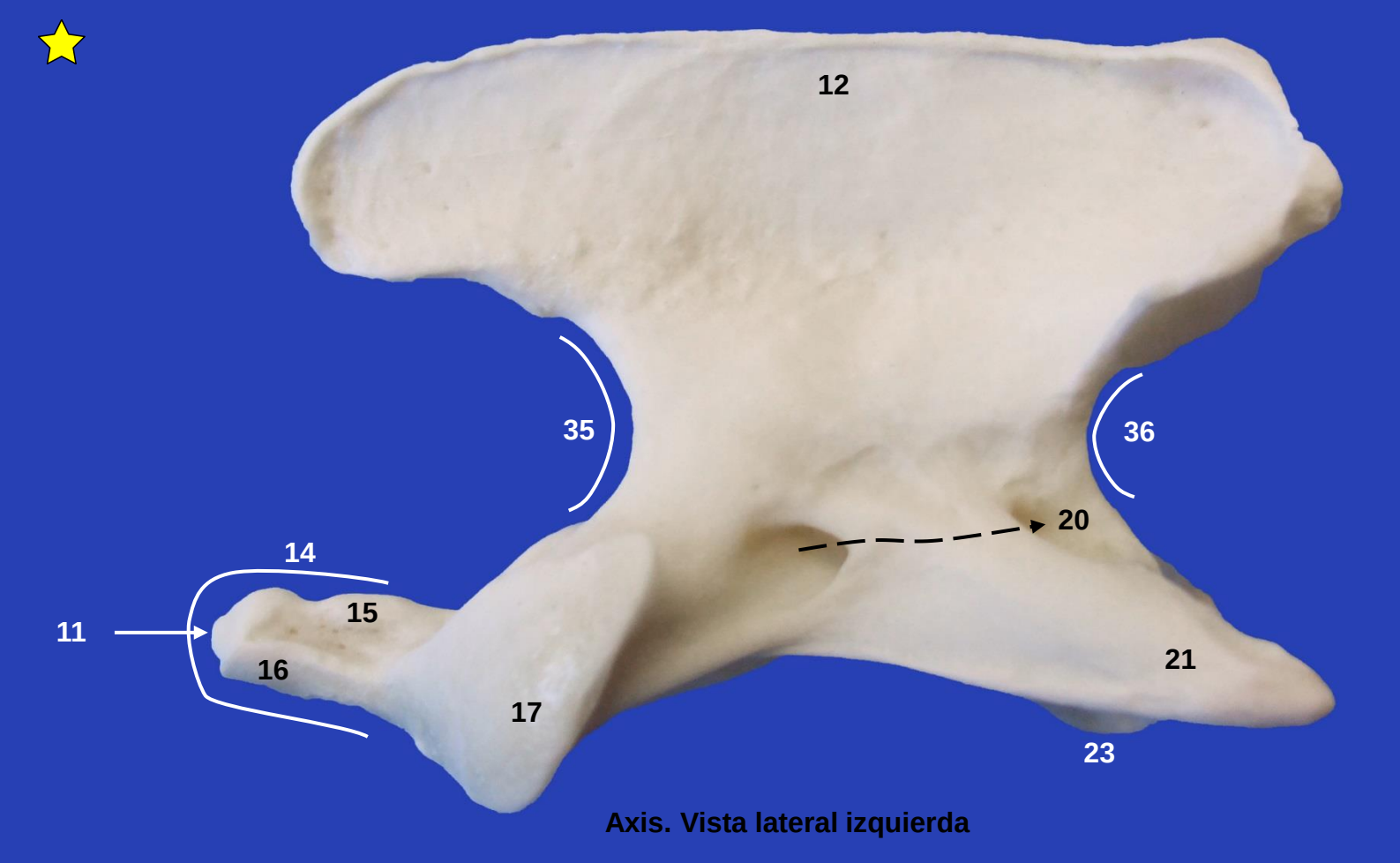

Axis. Vista lateral izquierda

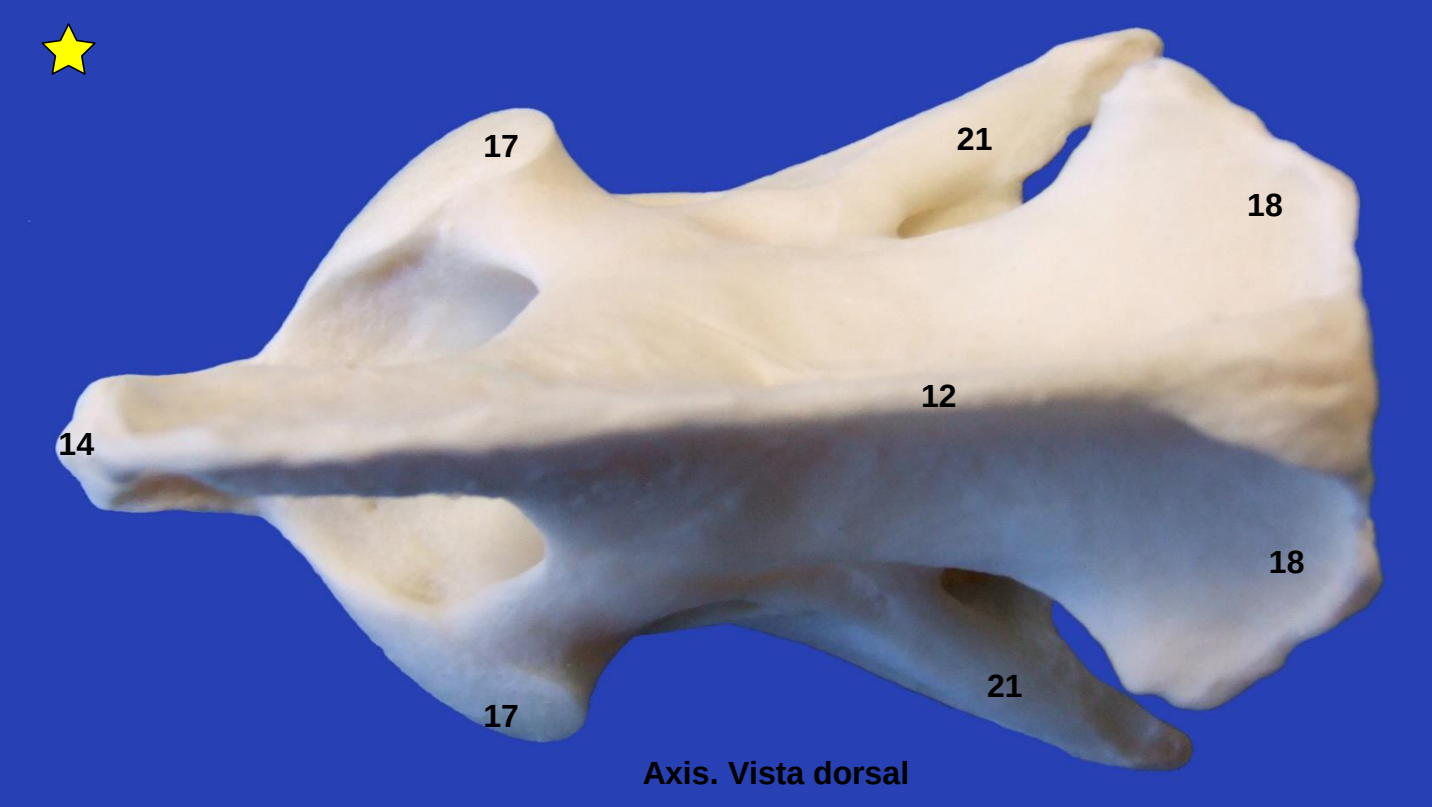

Axis. Vista dorsal

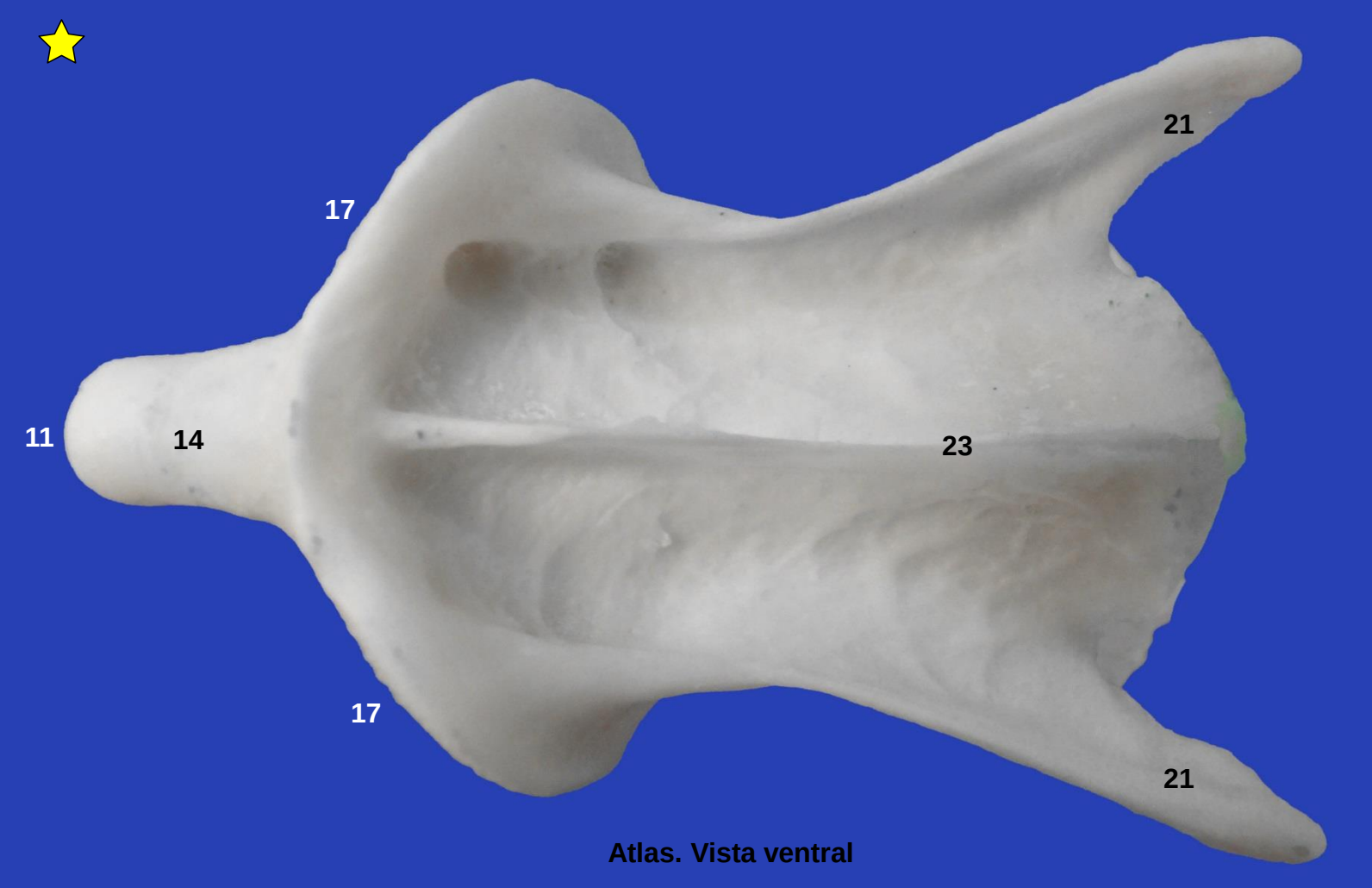

Atlas. Vista ventral

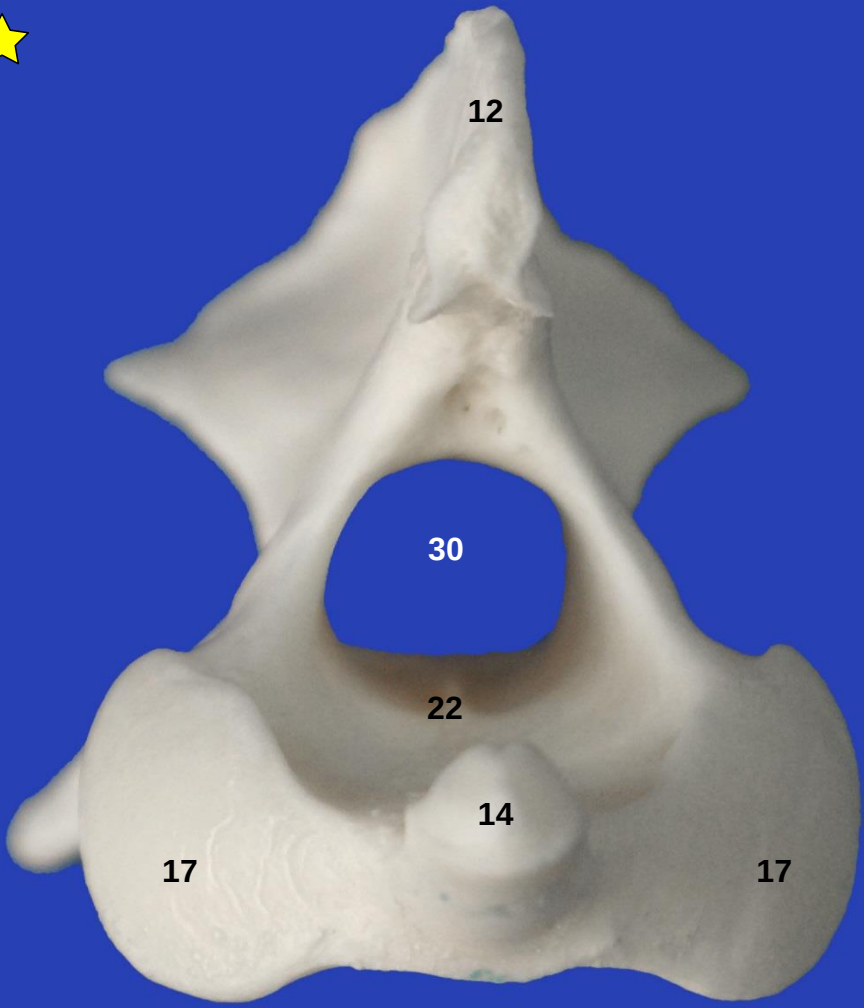

Axis. Vista craneal

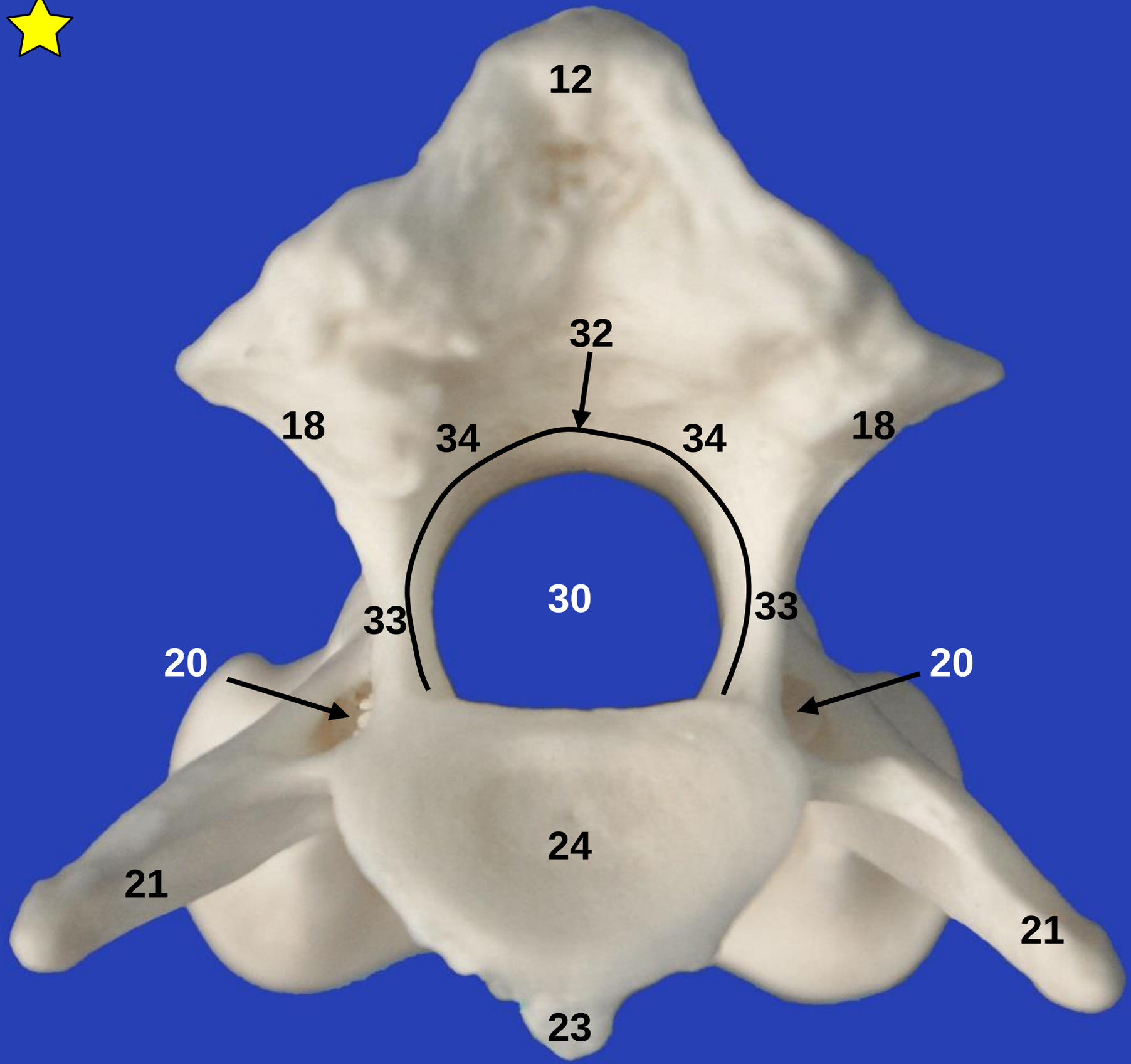

Axis. Vista caudal

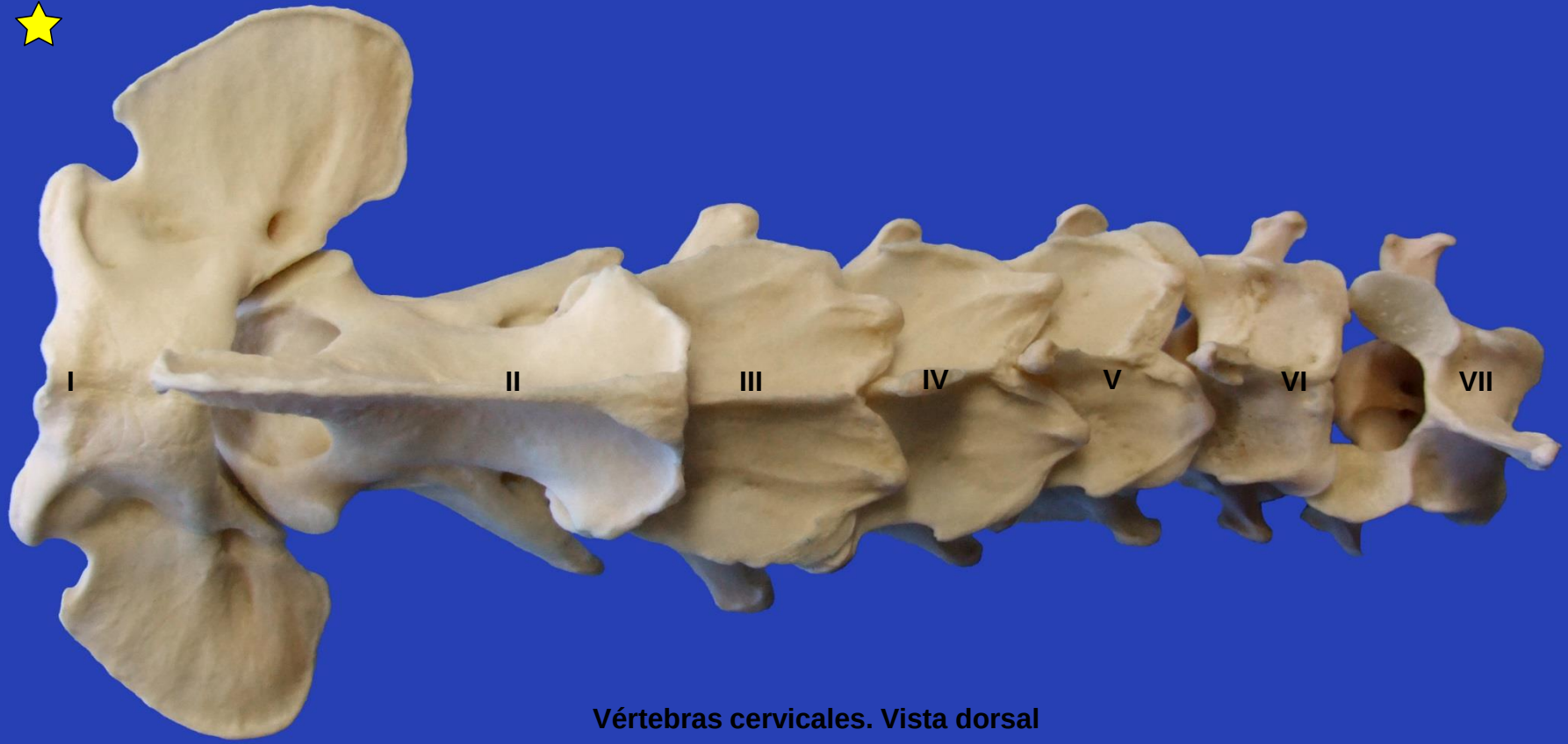

Vértebras cervicales. Vista dorsal

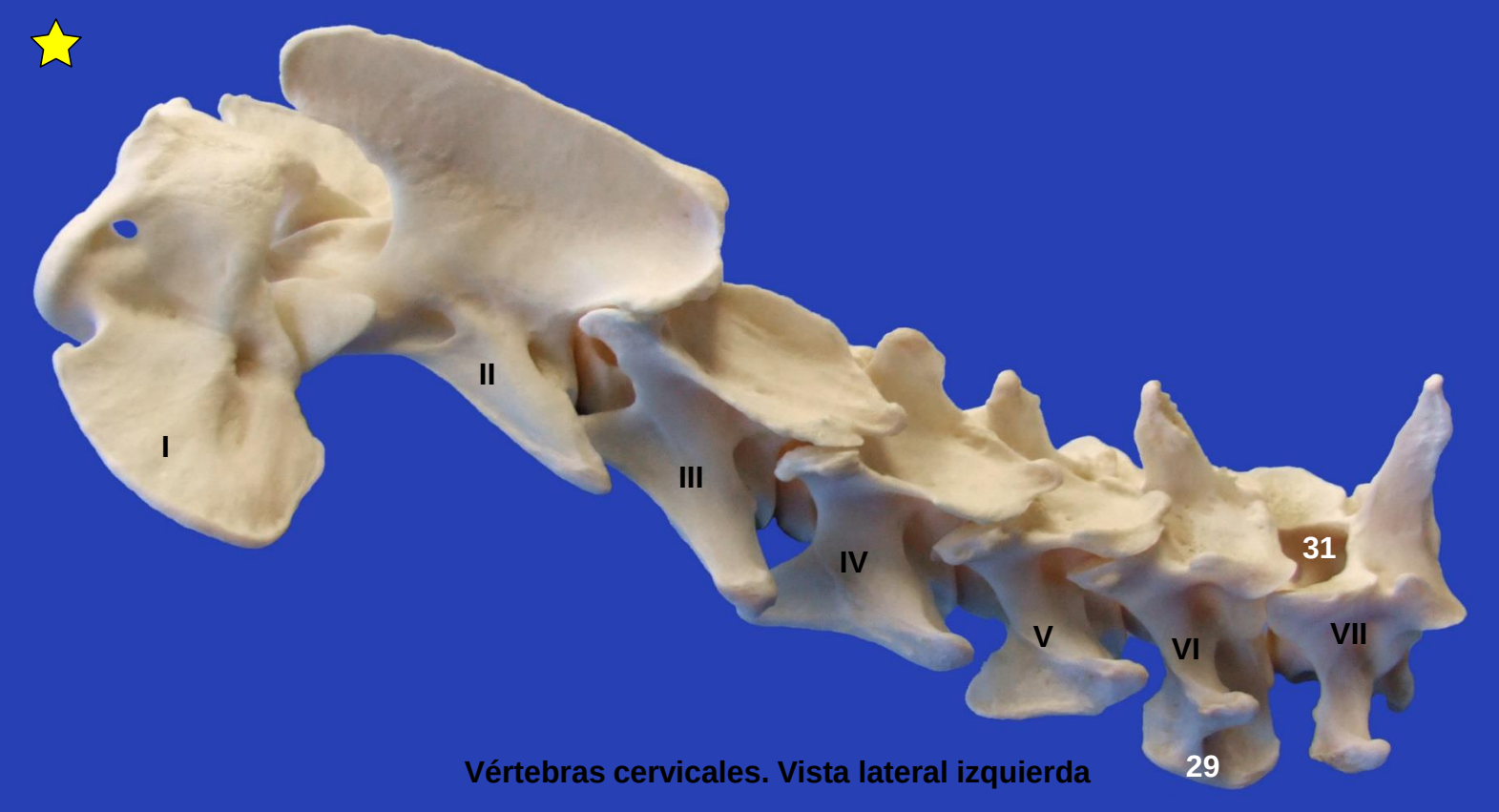

Vértebras cervicales. Vista lateral izquierda

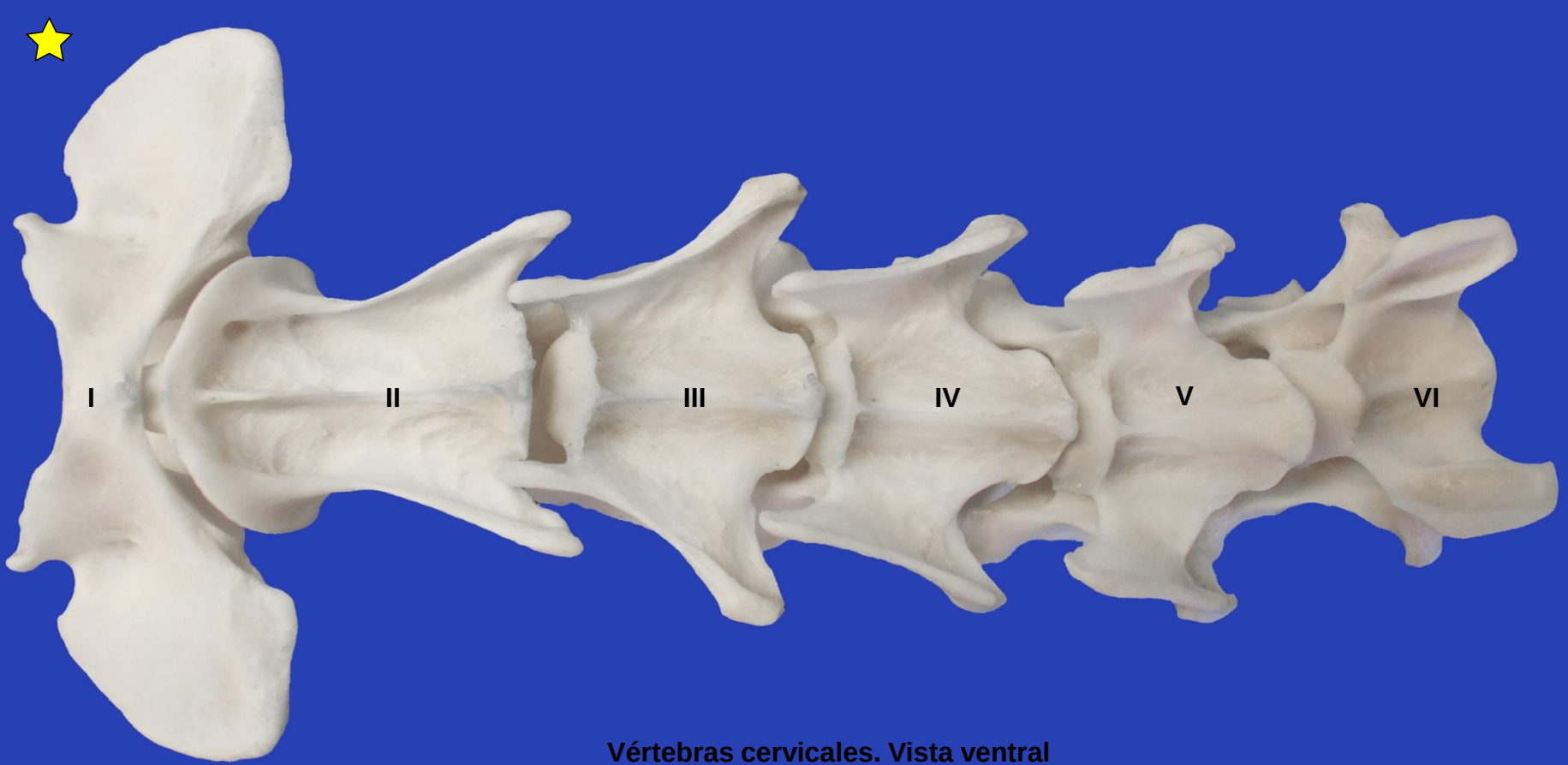

Vértebras cervicales. Vista ventral

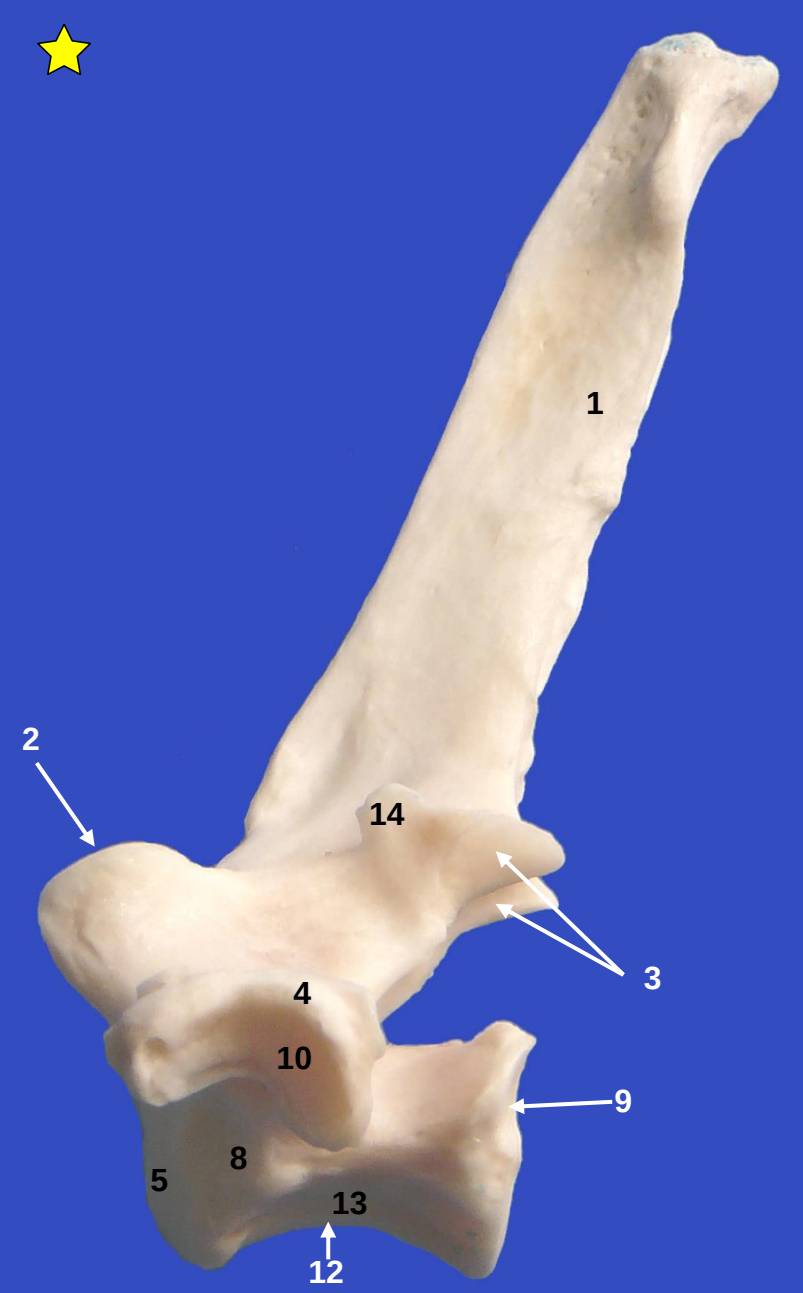

Vértebra torácica. Vista lateral izquierda

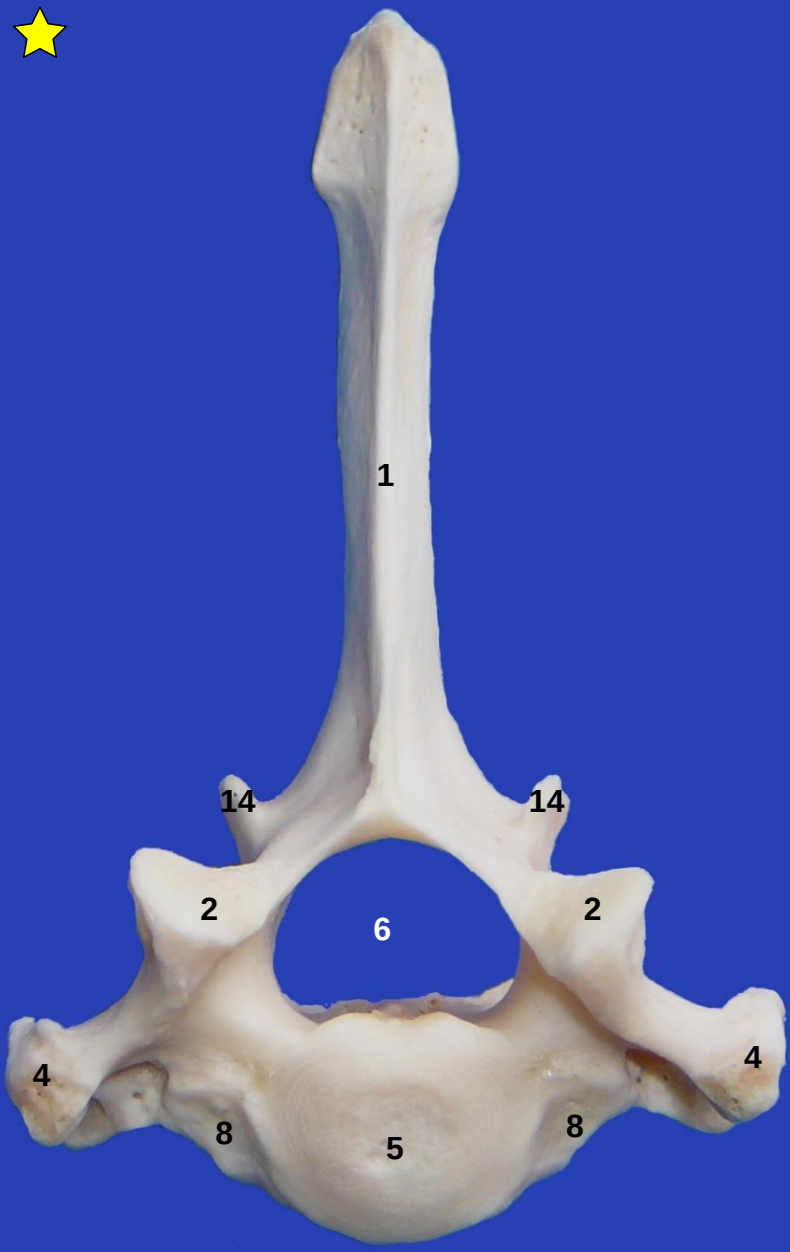

Vértebra torácica. Vista craneal

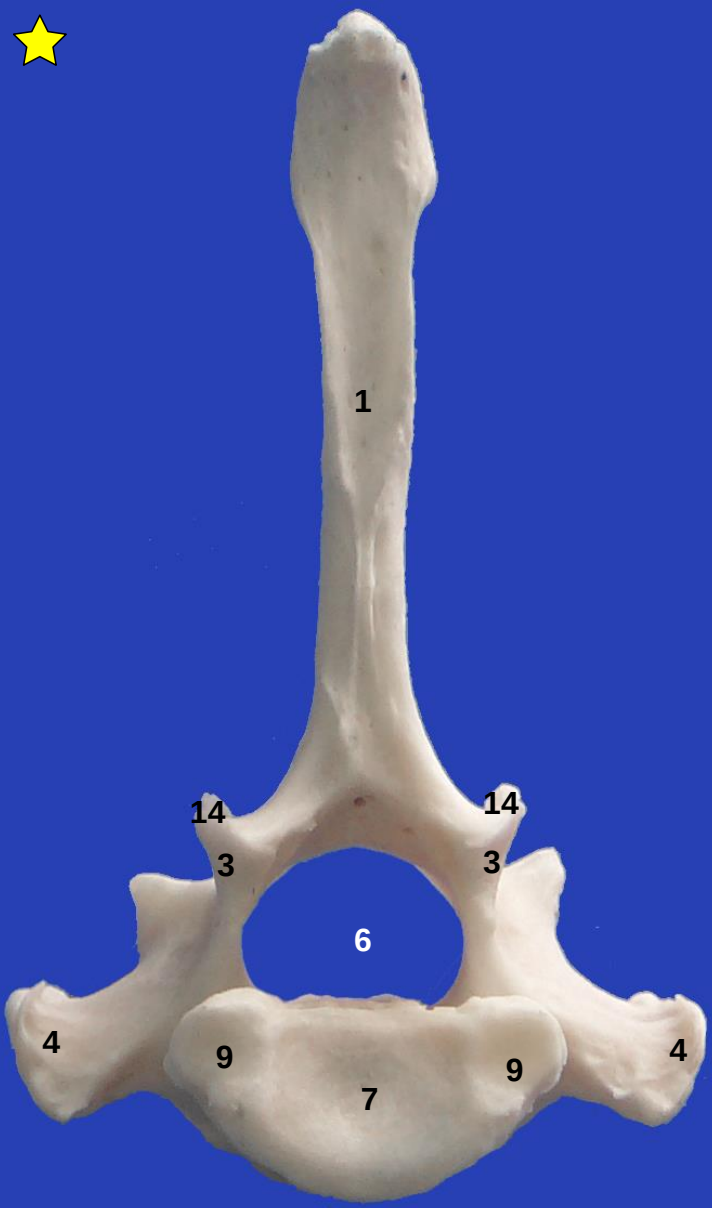

Vértebra torácica. Vista caudal

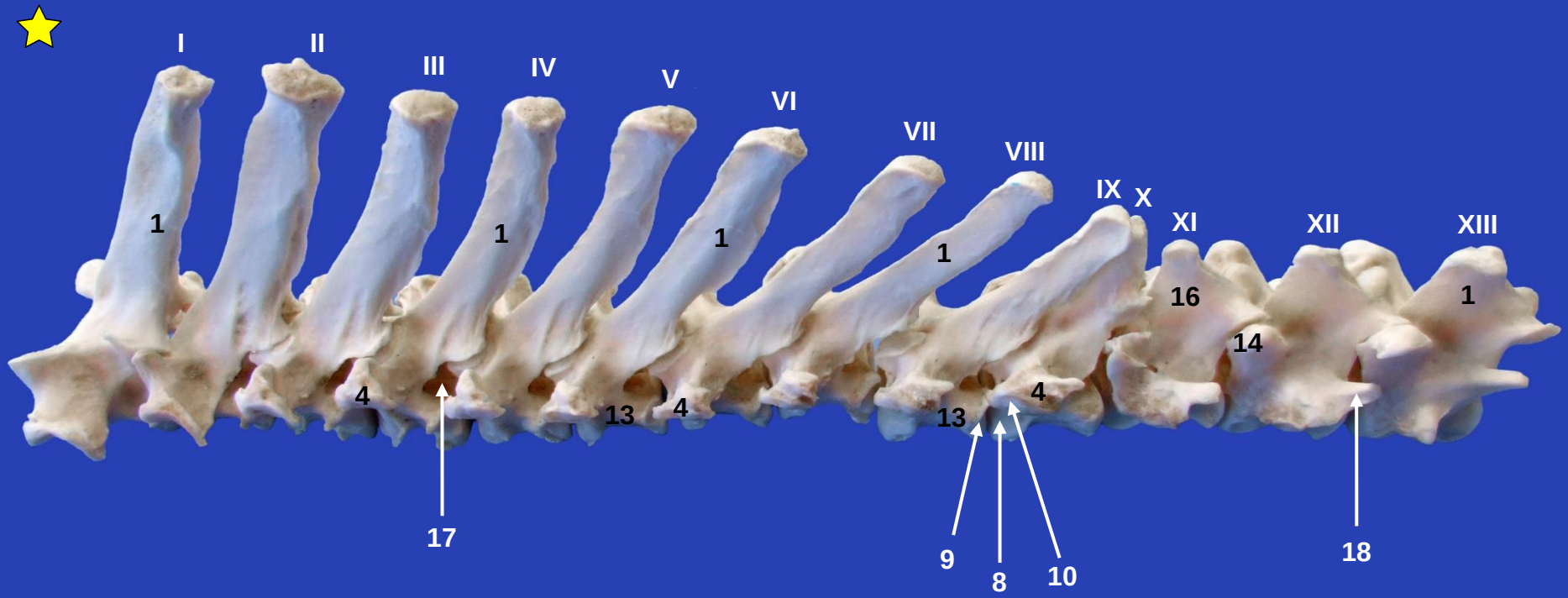

Vértebras torácicas. Vista lateral izquierda

Costilla. Vista lateral

Costilla. Vista medial

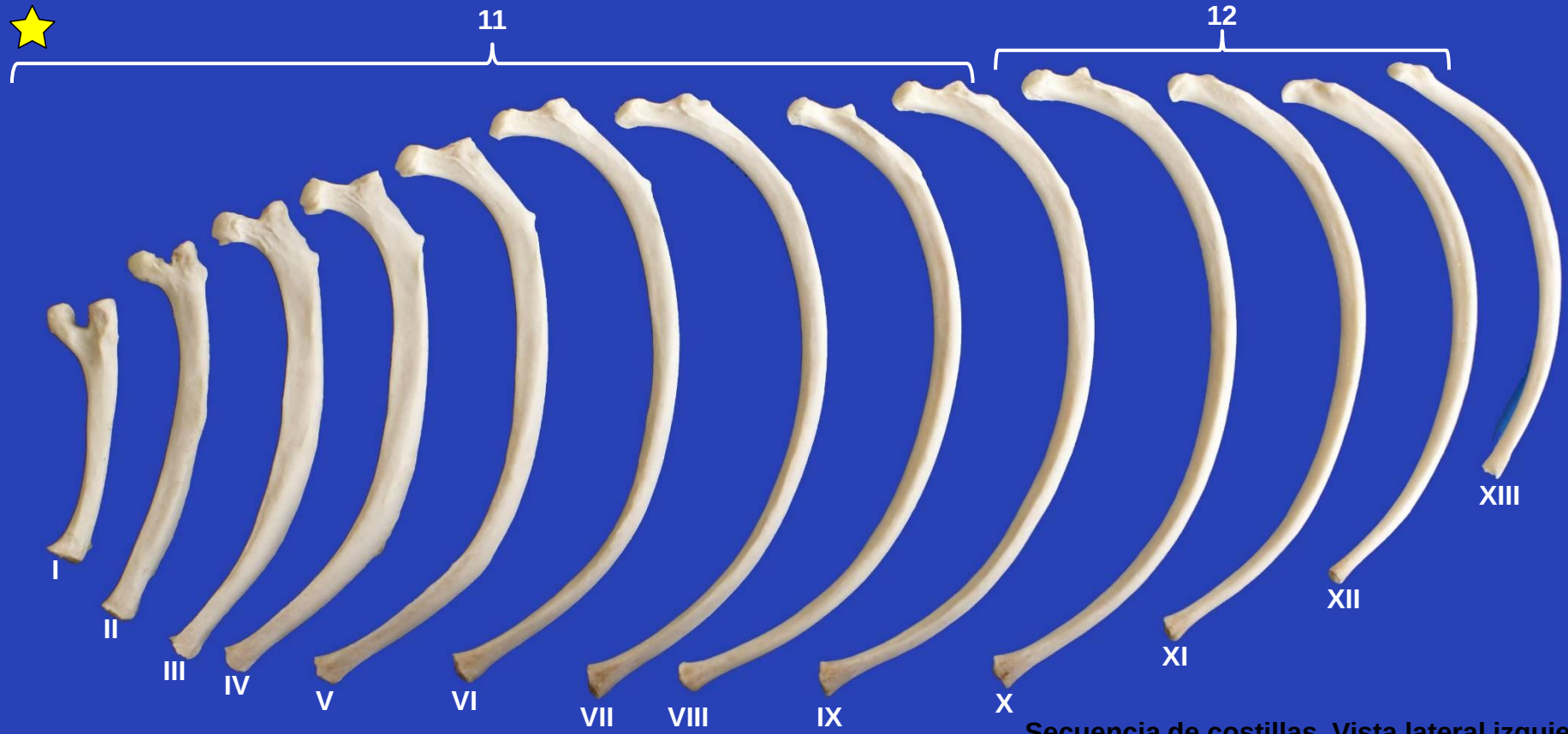

Secuencia de costillas. Vista lateral izquierda

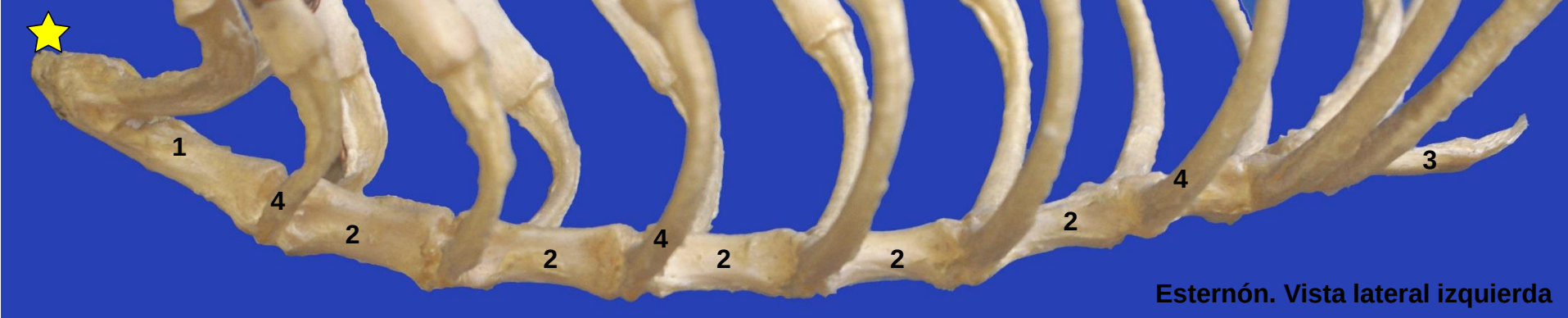

Esternón. Vista lateral izquierda

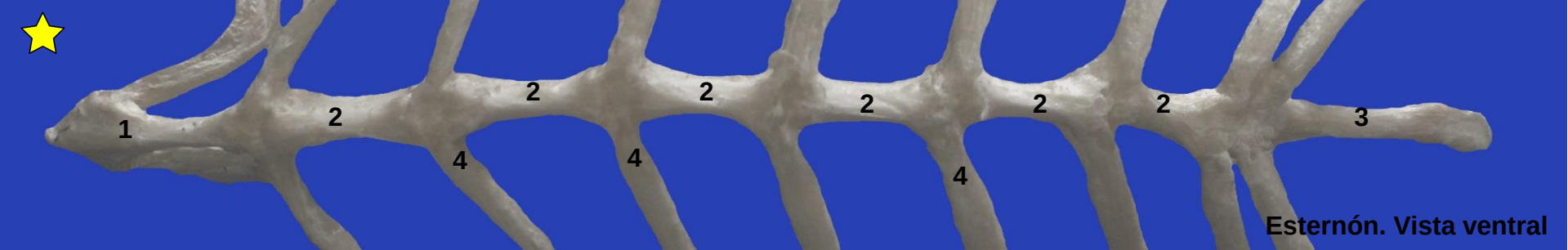

Esternón. Vista ventral

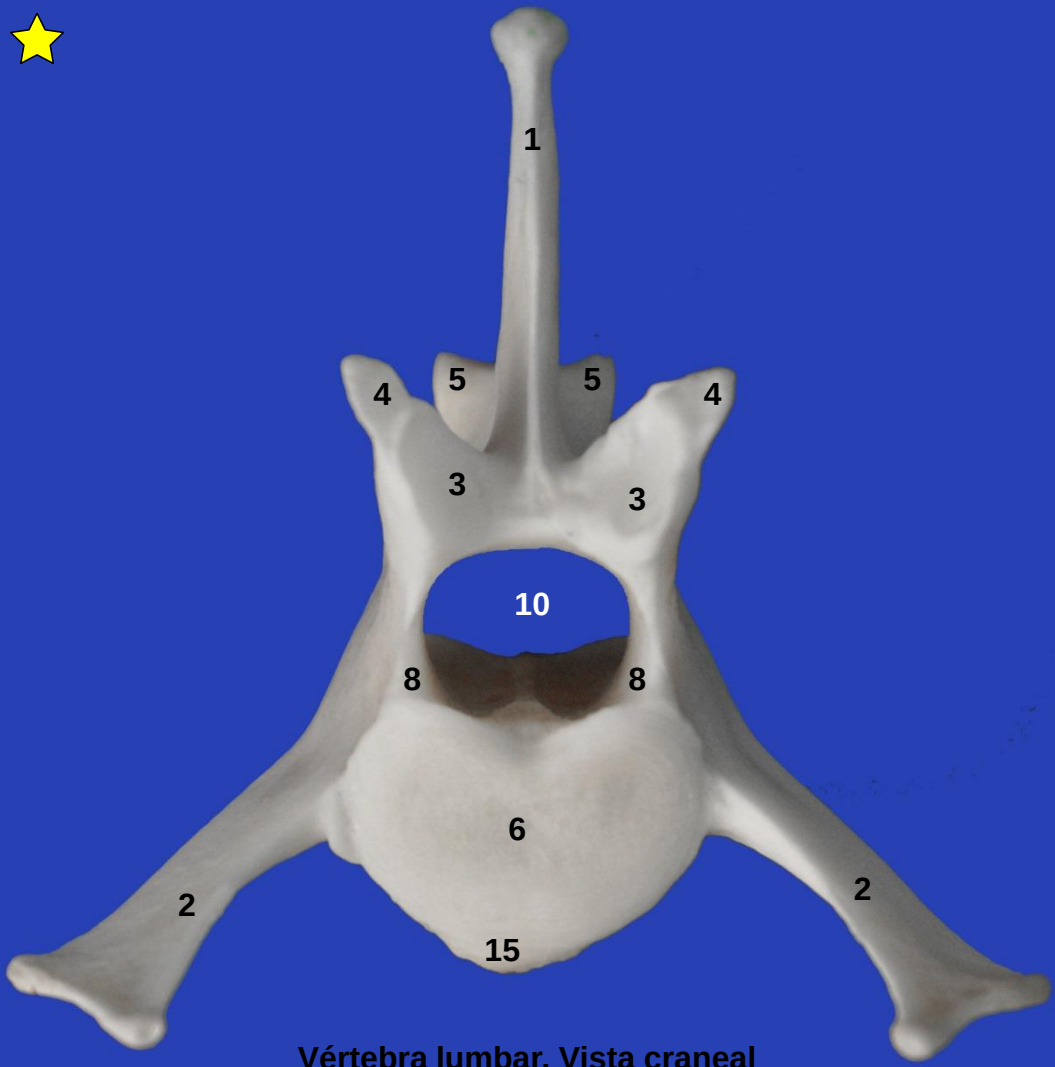

Vértebra lumbar. Vista craneal

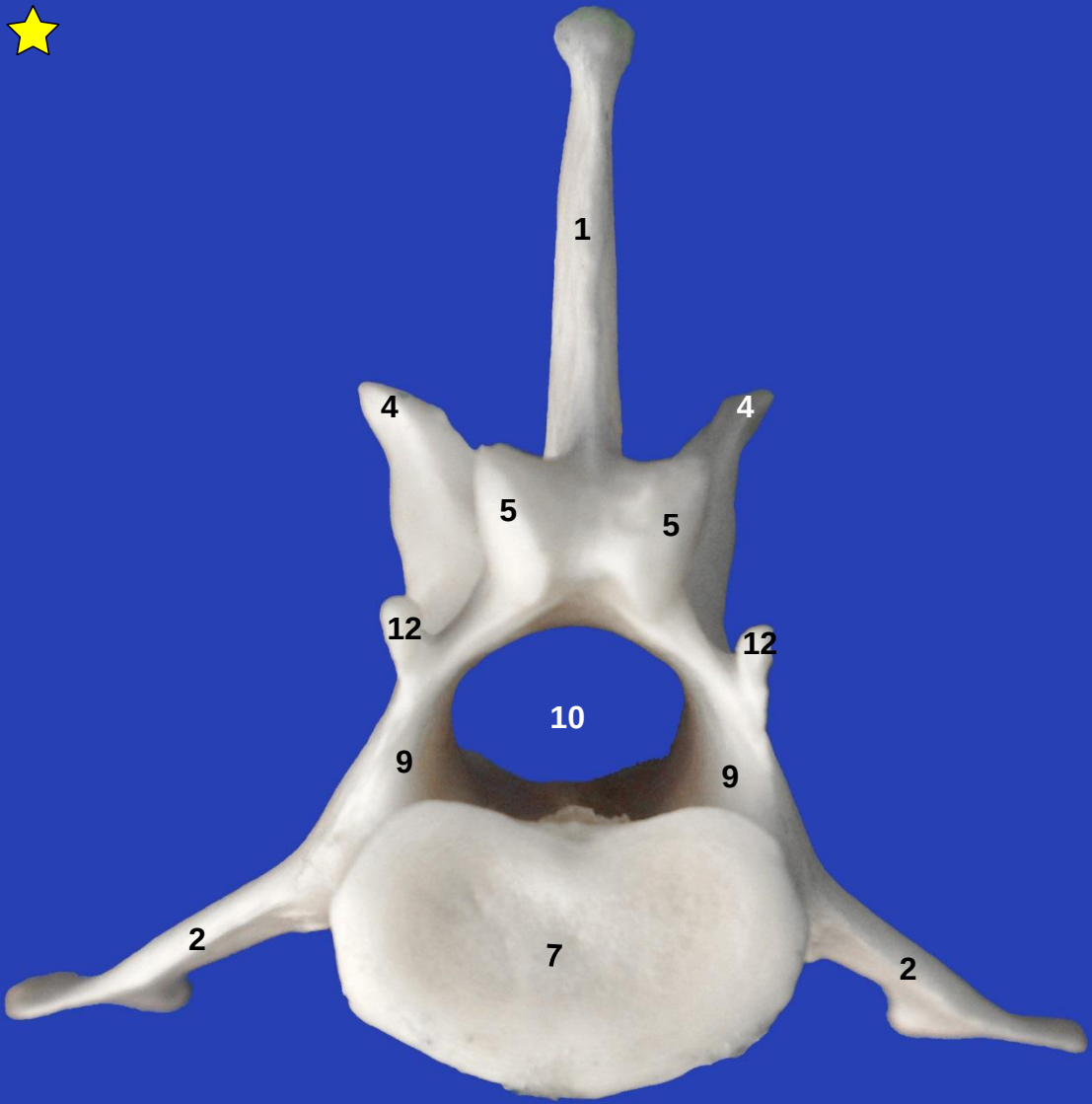

Vértebra lumbar. Vista caudal

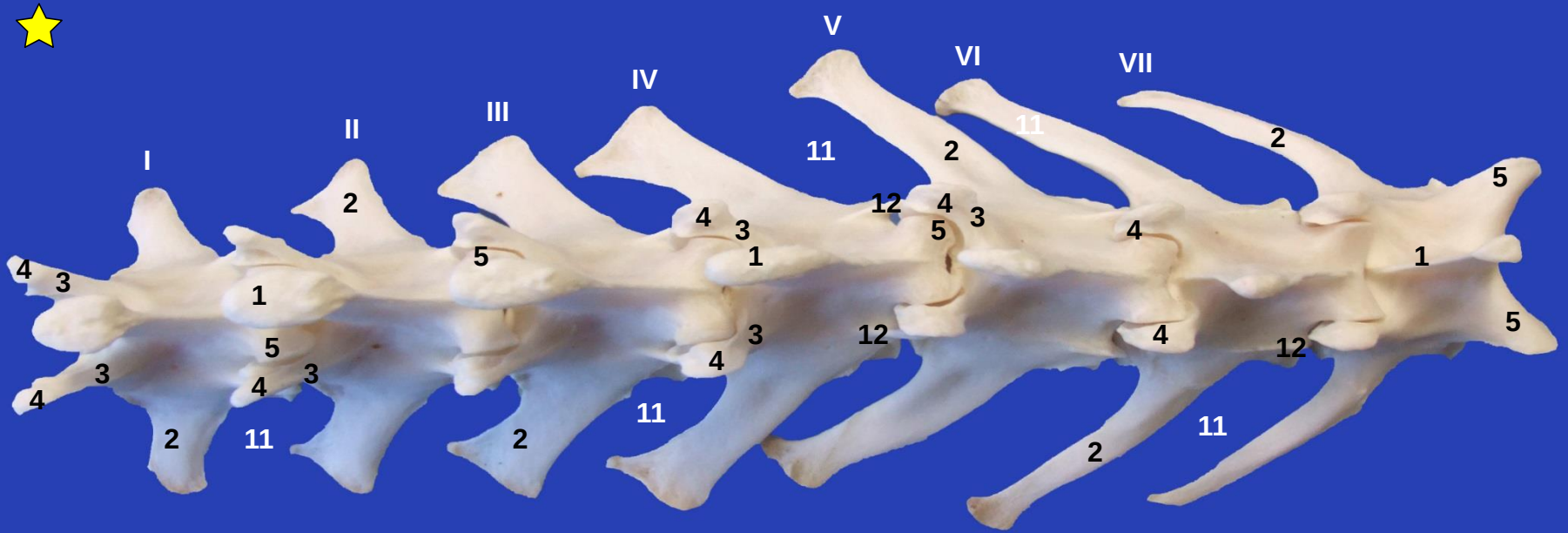

Vértebras lumbares. Vista dorsal

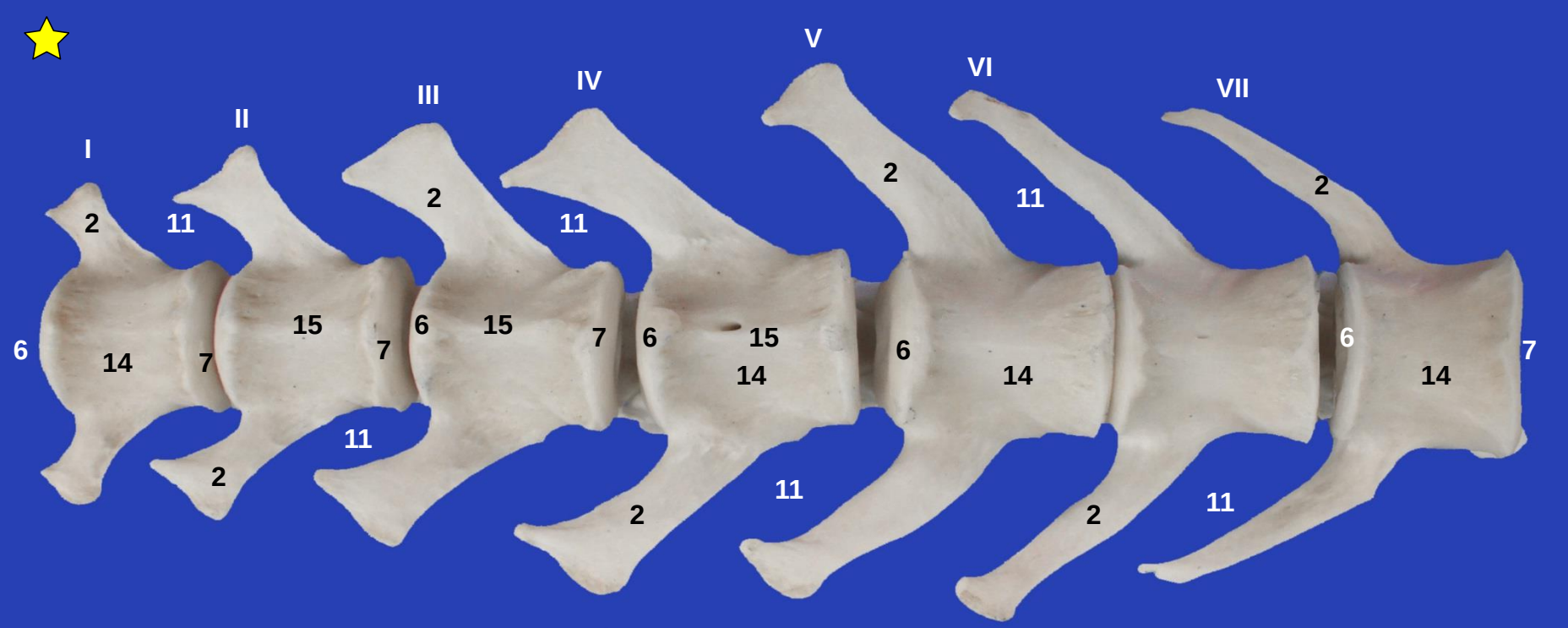

Vértebras lumbares. Vista ventral

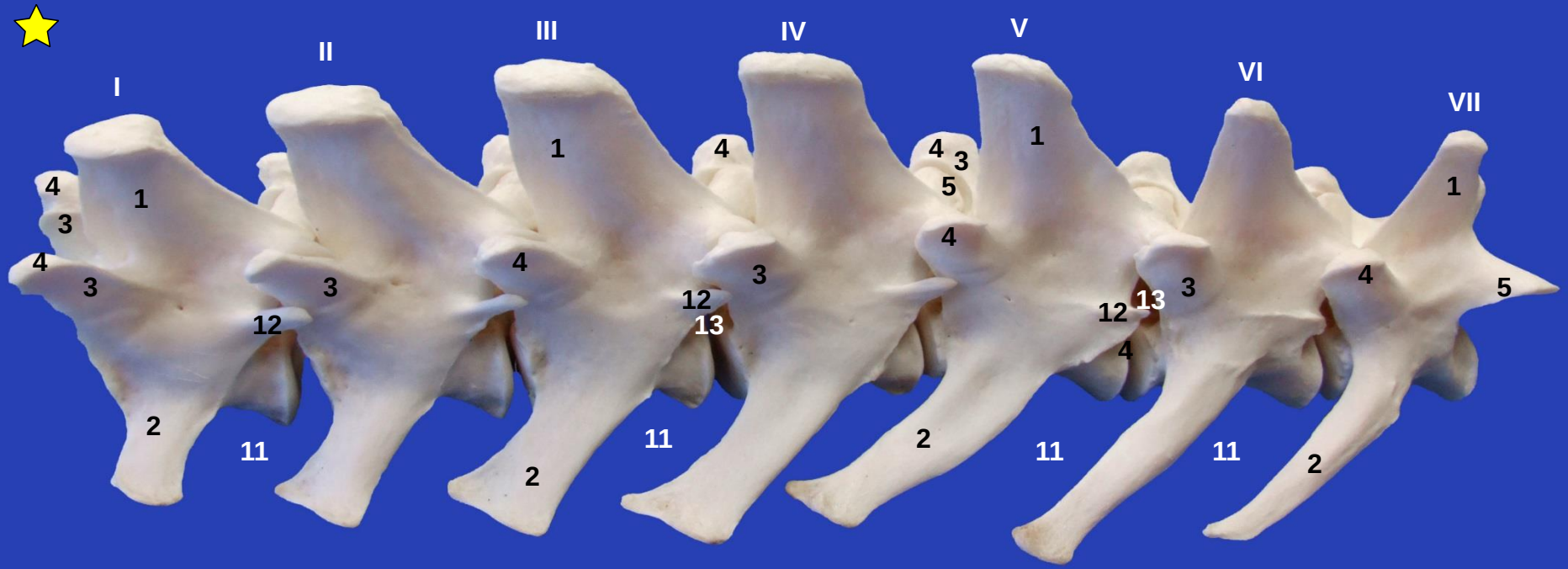

Vértebras lumbares. Vista laterodorsal izquierda

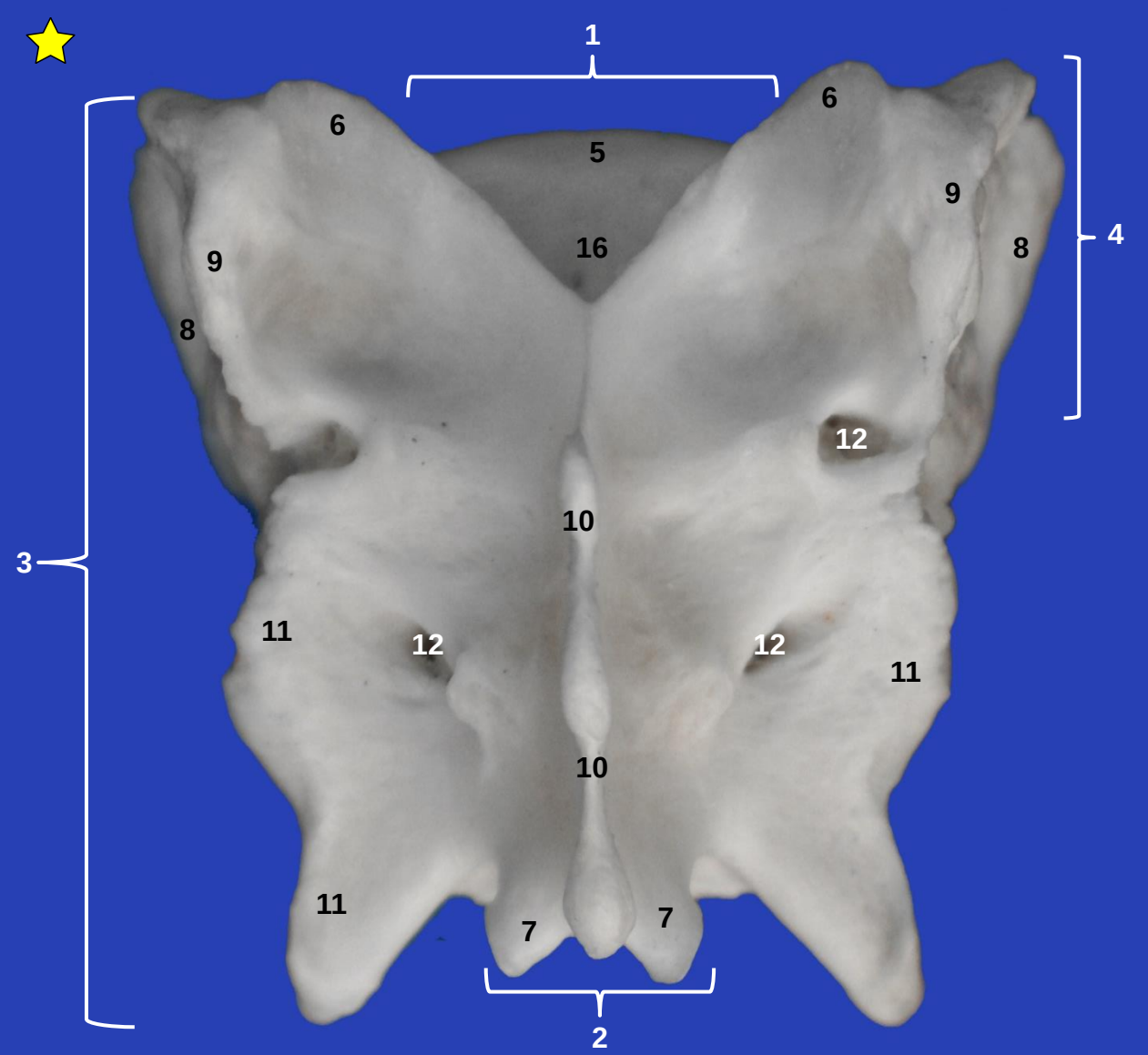

Sacro. Vista dorsal

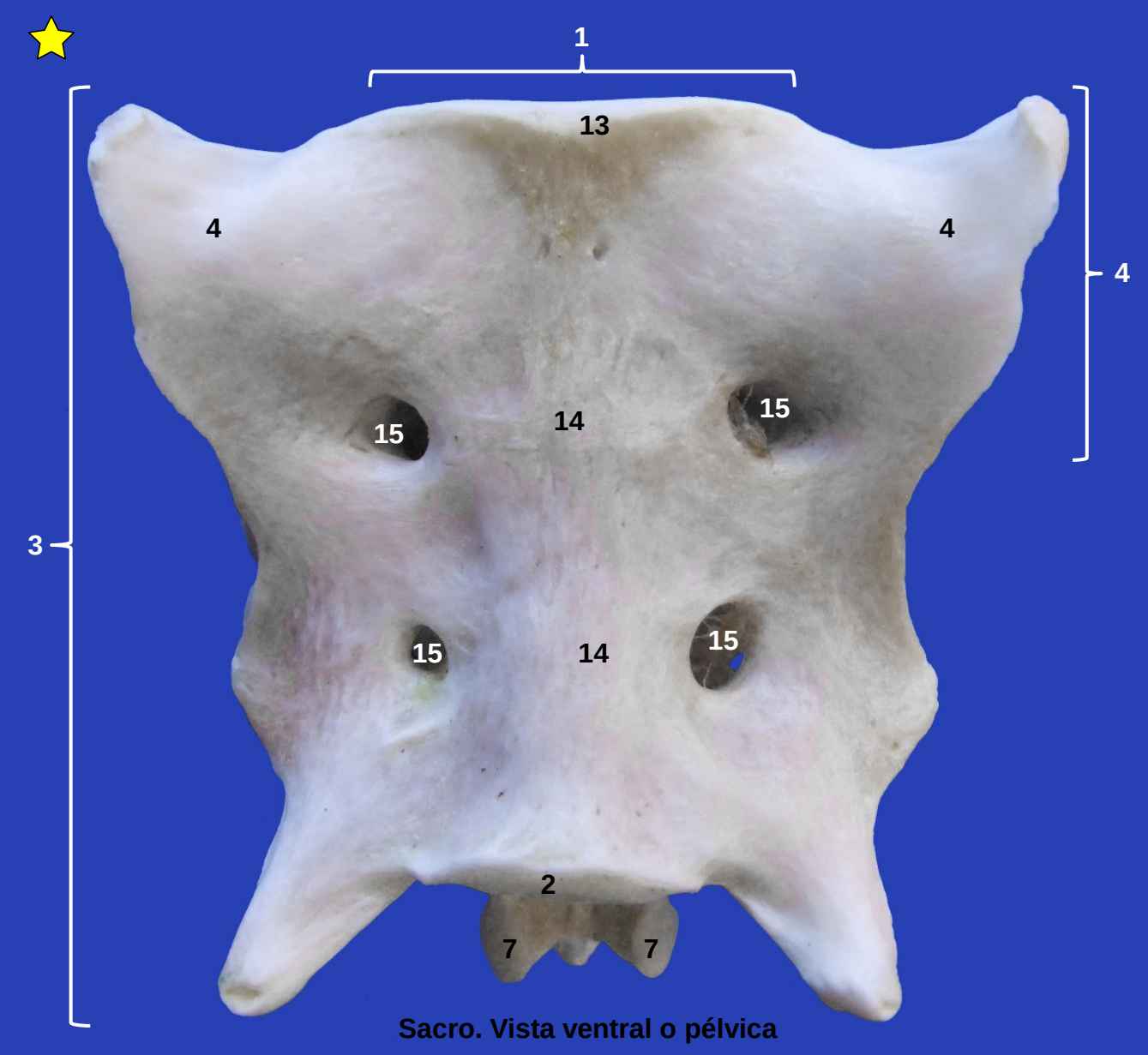

Sacro. Vista ventral o pélvica

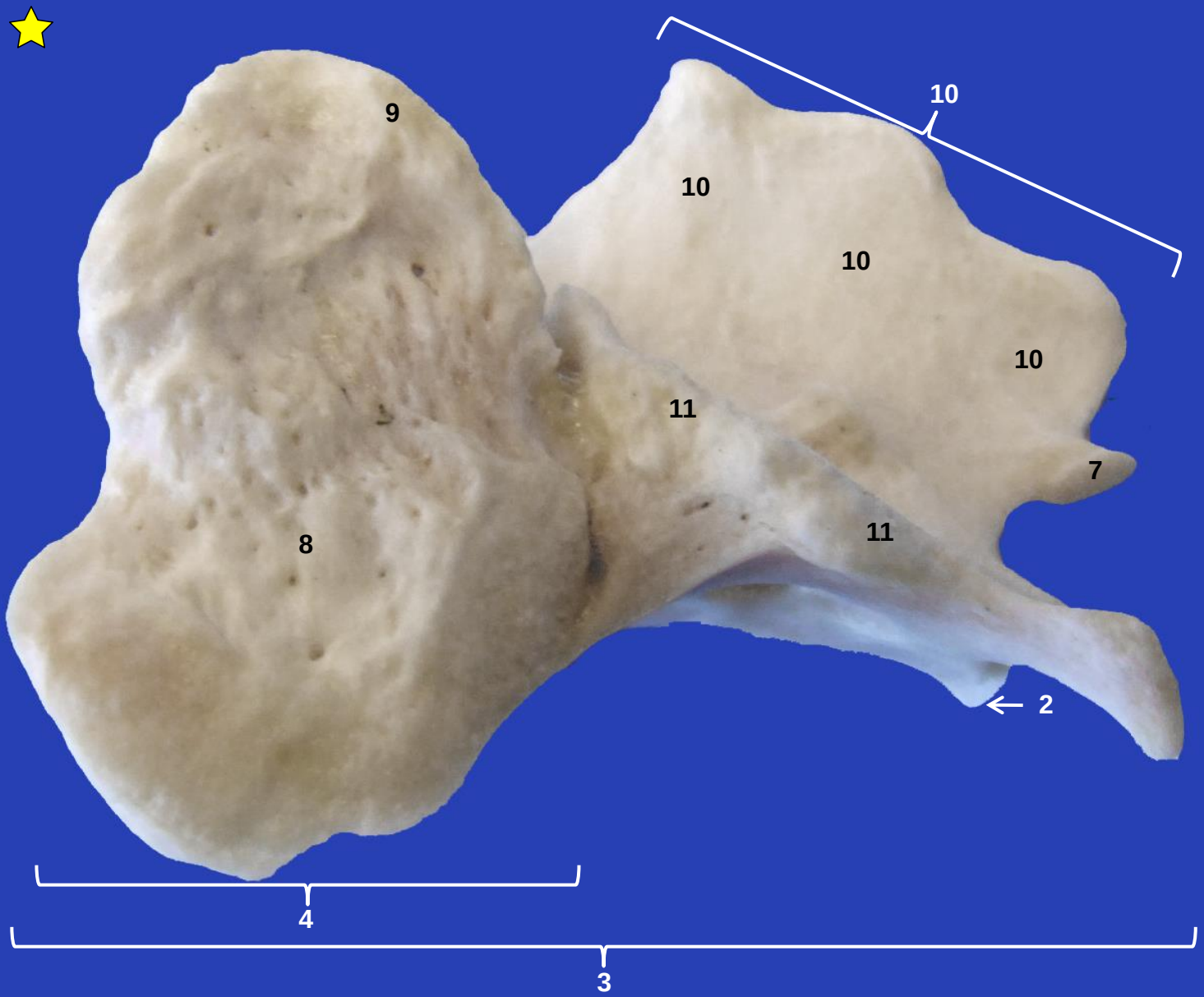

Sacro. Vista lateral

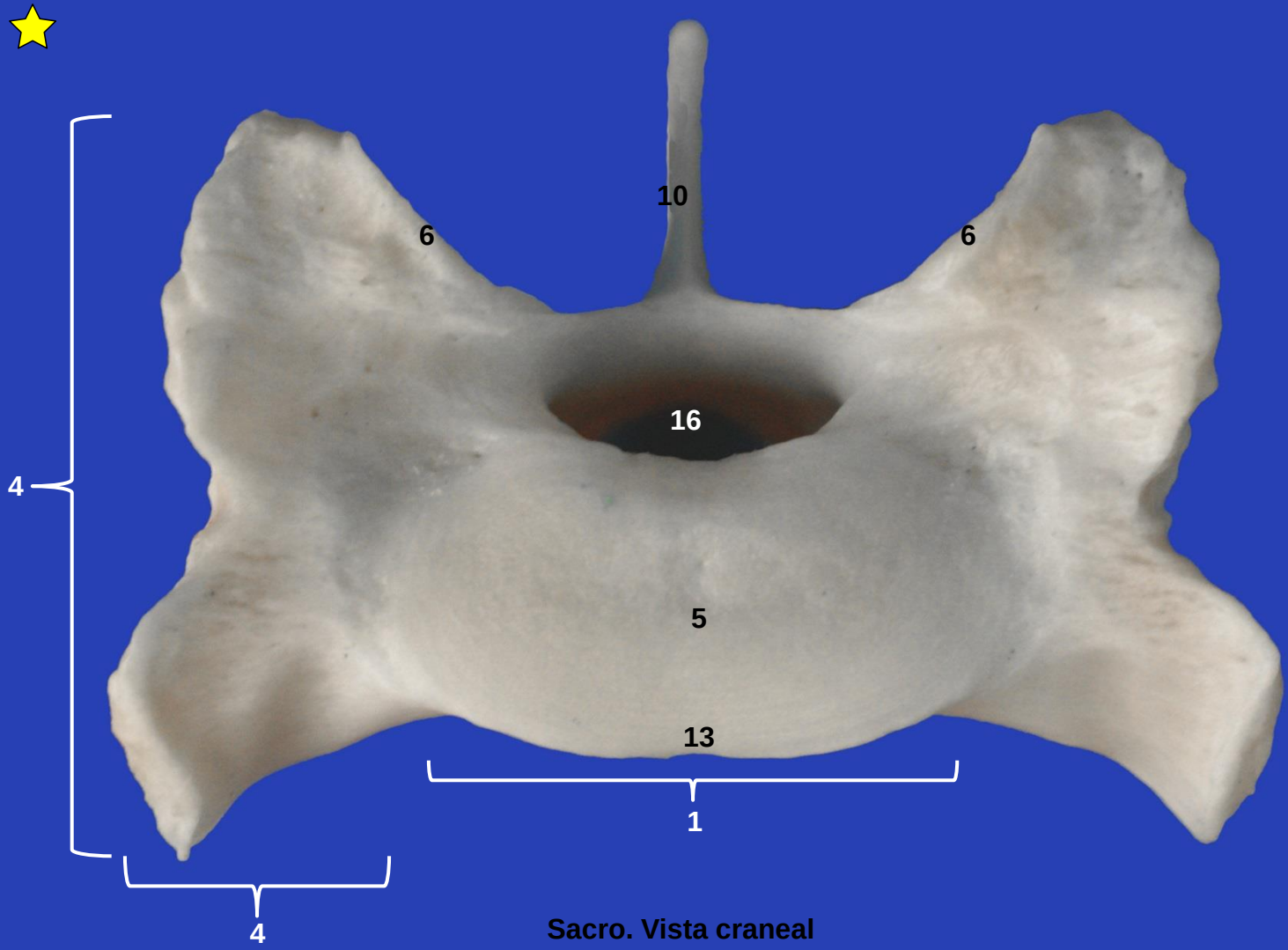

Sacro. Vista craneal

Vértebras caudales.
Vista dorsal