

## Sección Departamental de Anatomía y Embriología Facultad de Veterinaria UCM

## ESQUELETO AXIAL ÉQUIDO

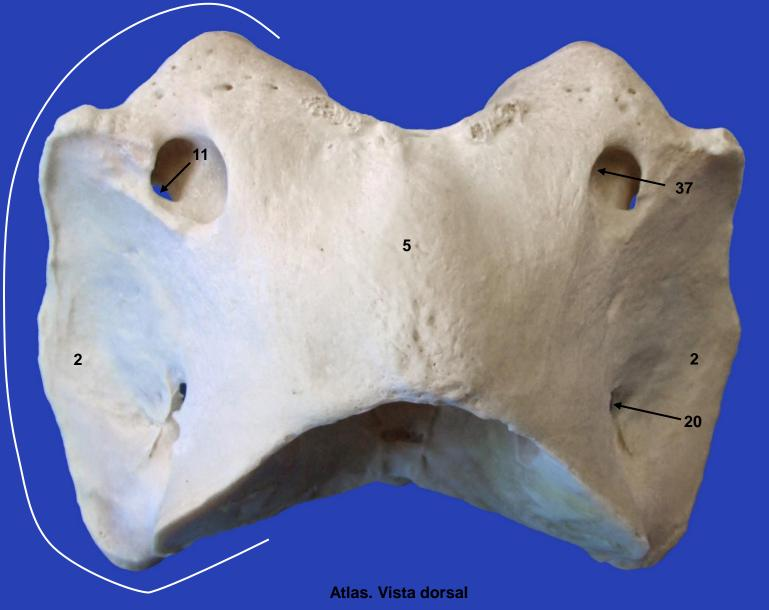

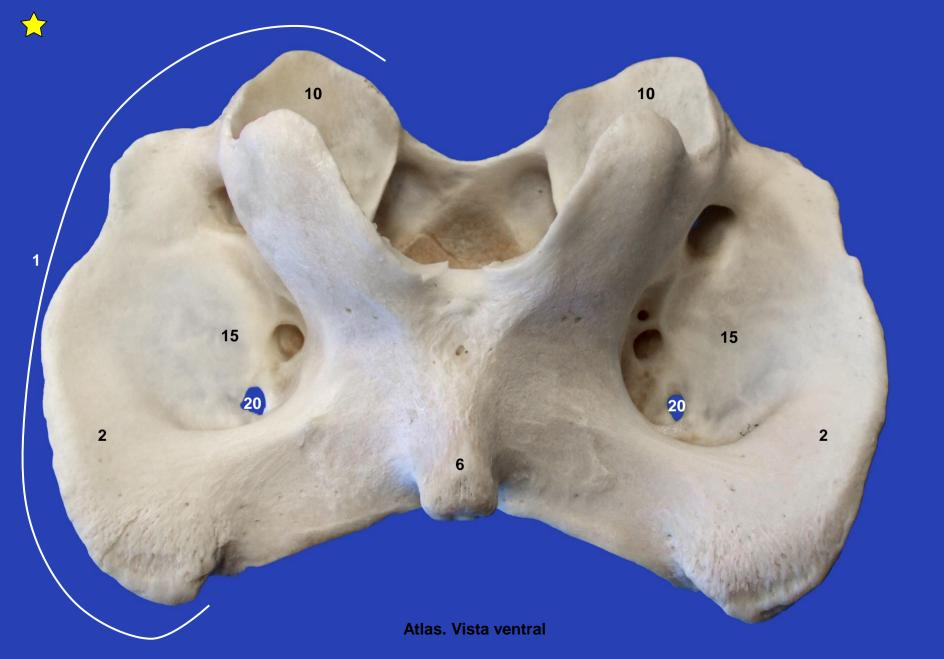

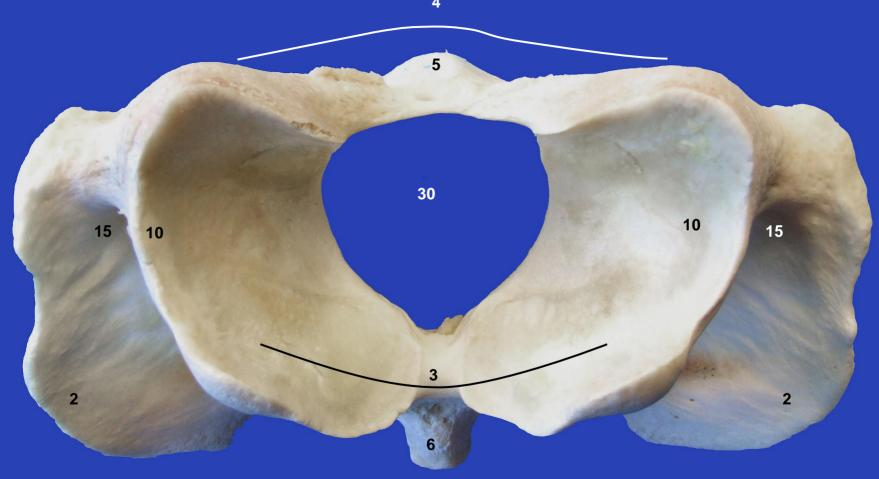

Atlas. Vista craneal

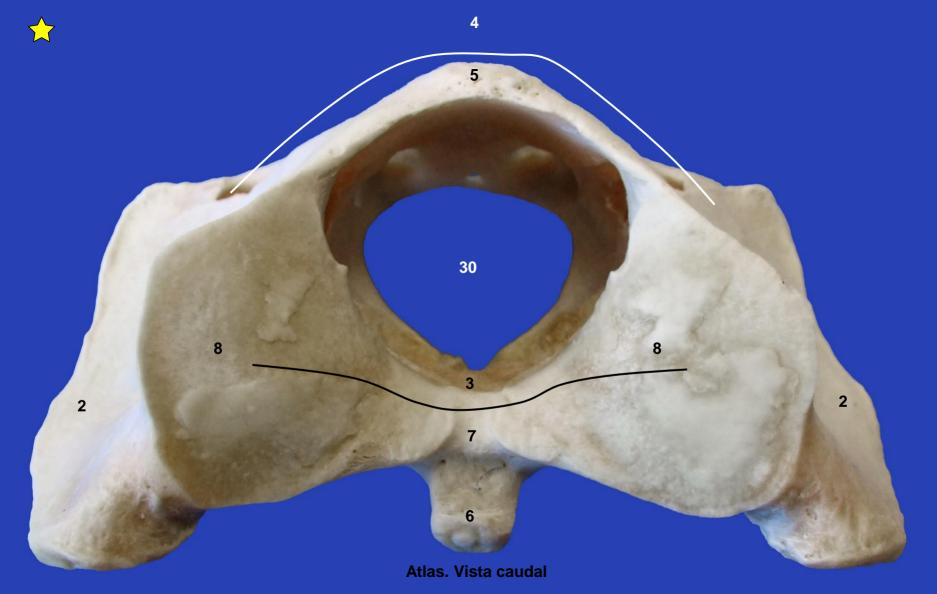

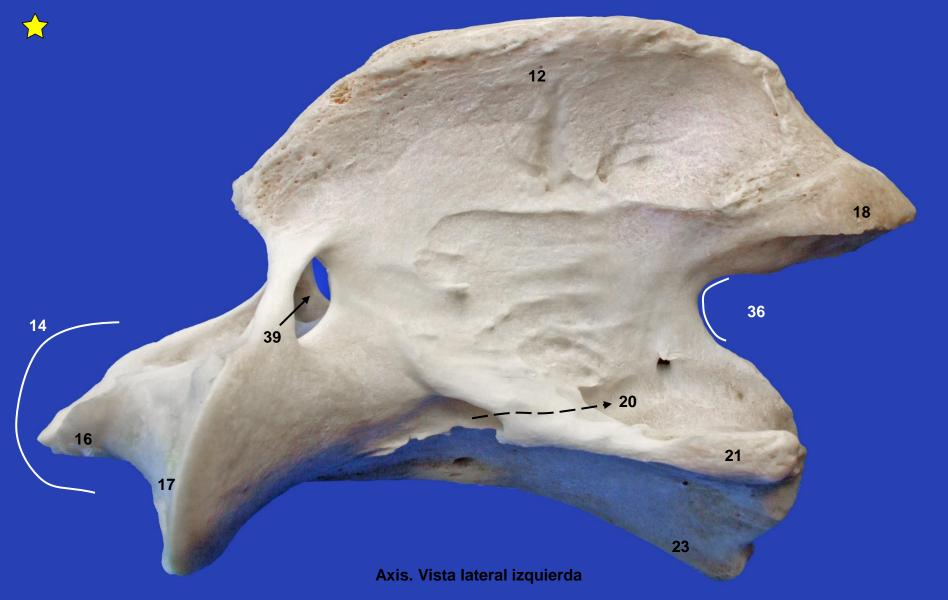

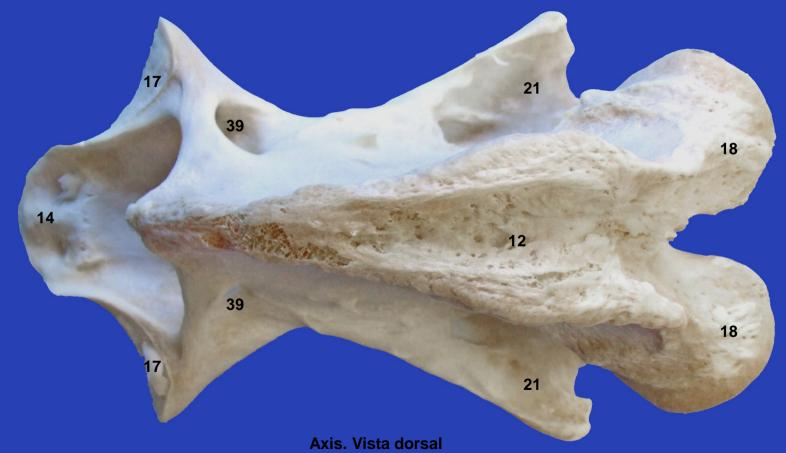

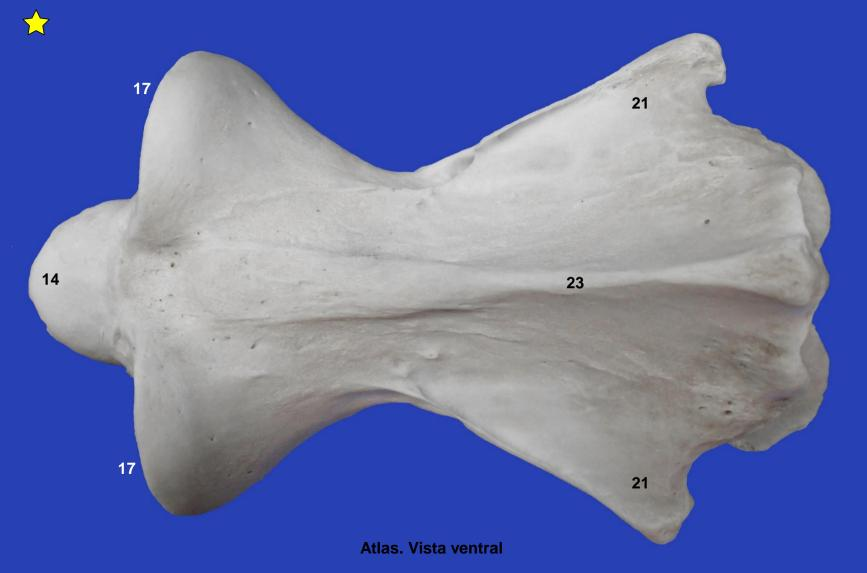

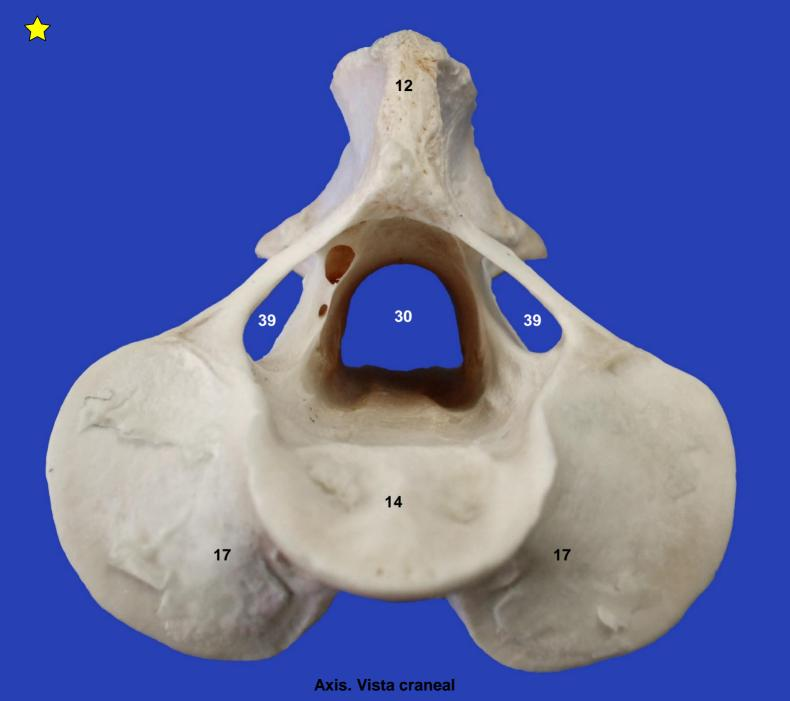

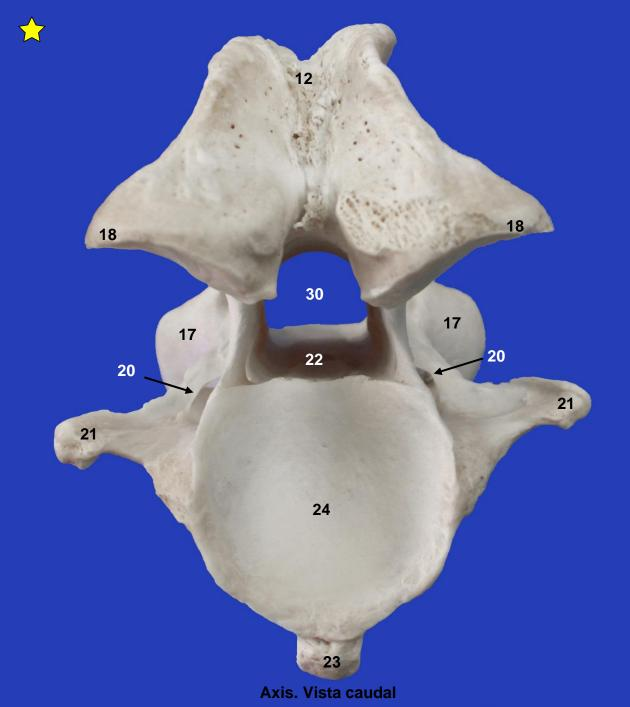

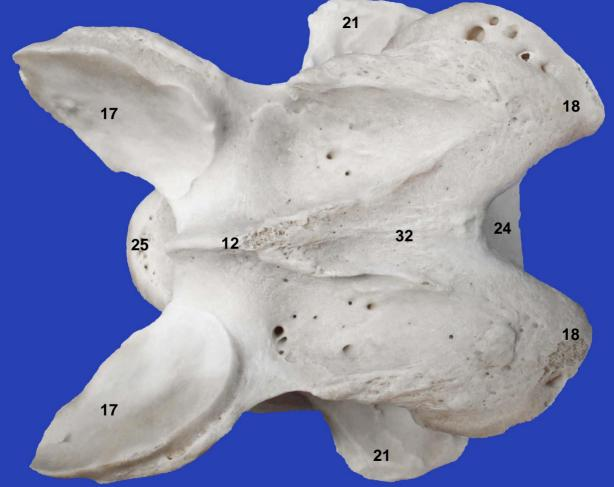

IV vértebra cervical. Vista dorsal

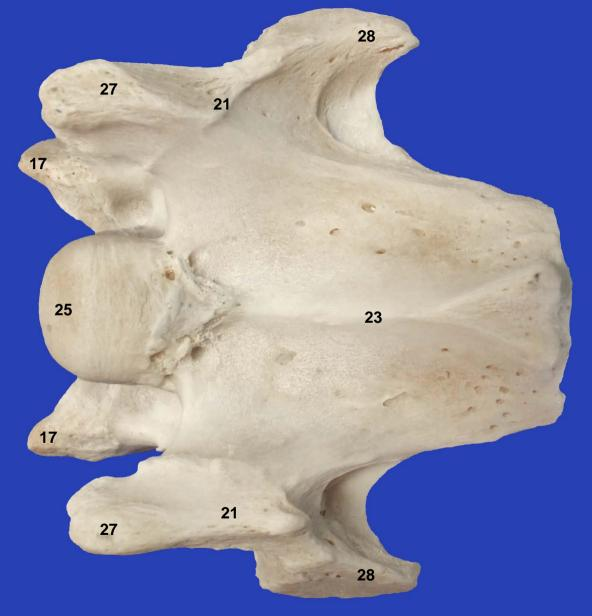

IV vértebra cervical. Vista ventral











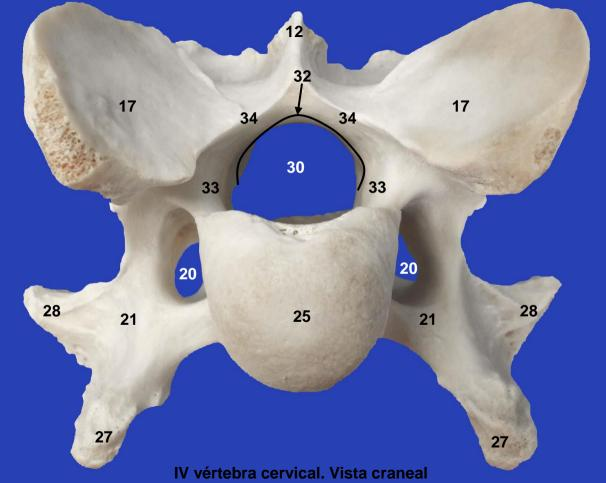

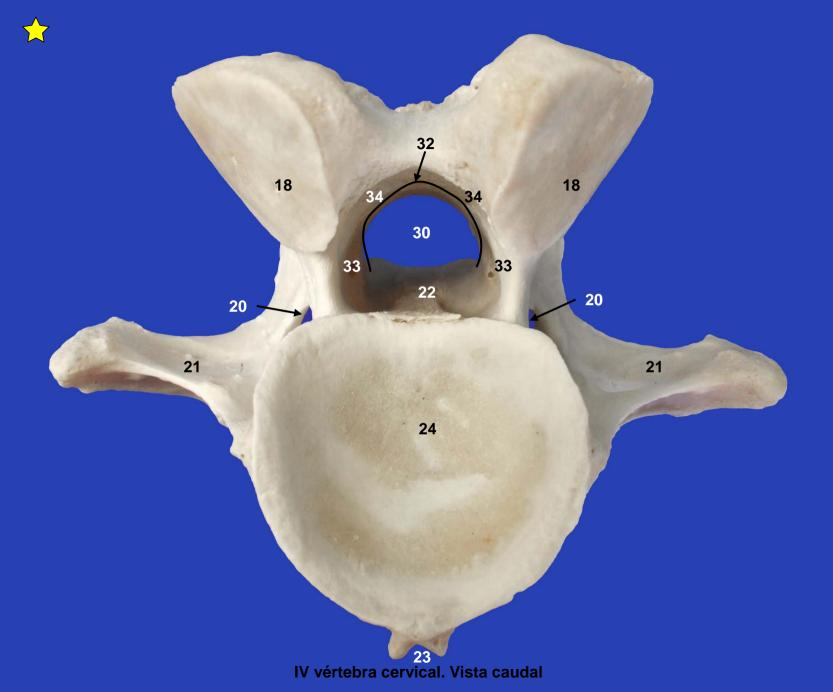

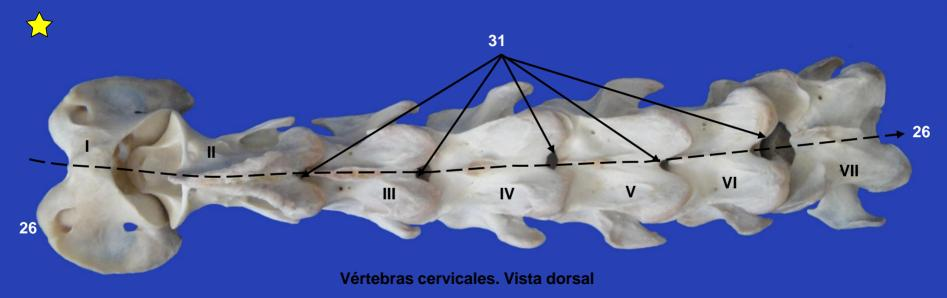

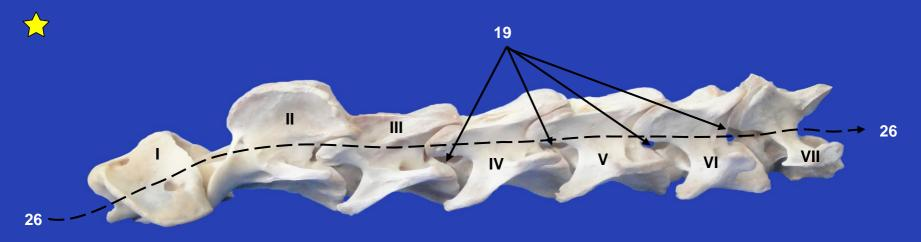

Vértebras cervicales. Vista lateral izquierda



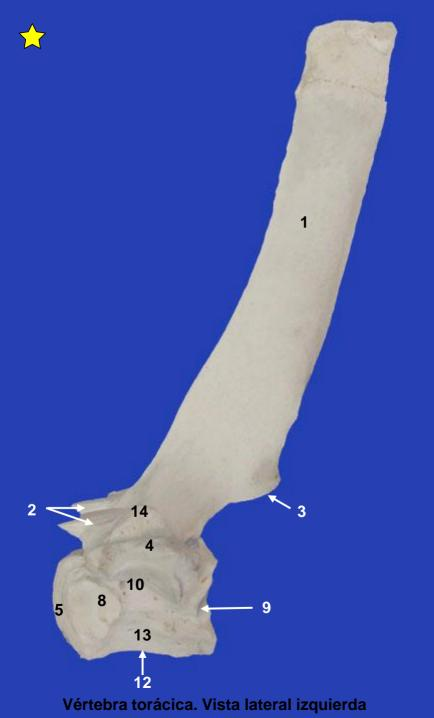

Vértebra torácica. Vista craneal

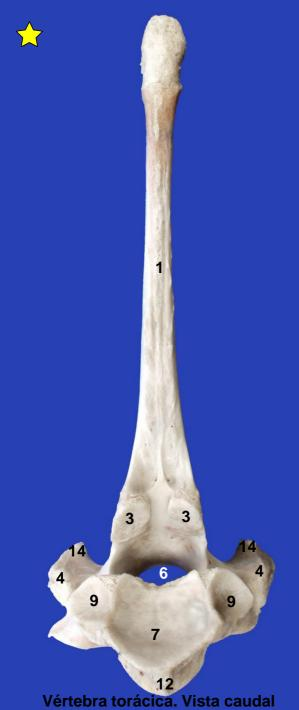

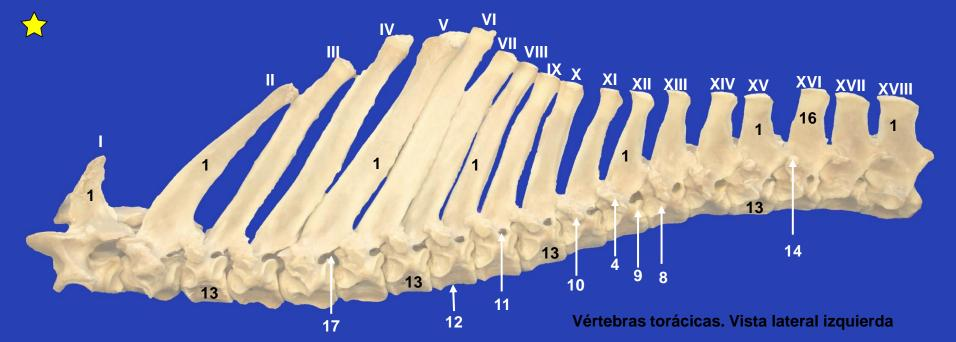

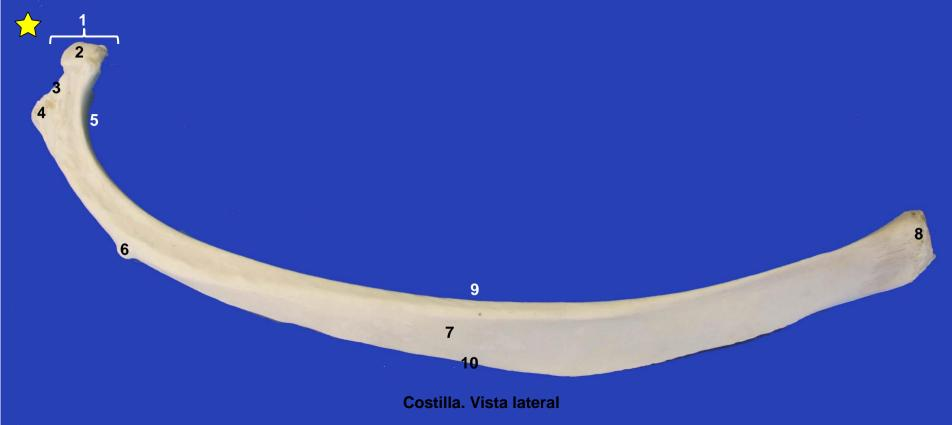

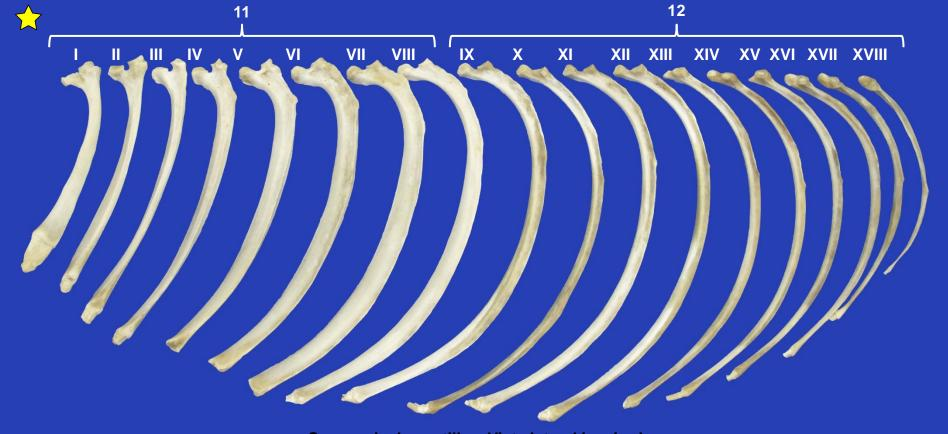

Secuencia de costillas. Vista lateral izquierda

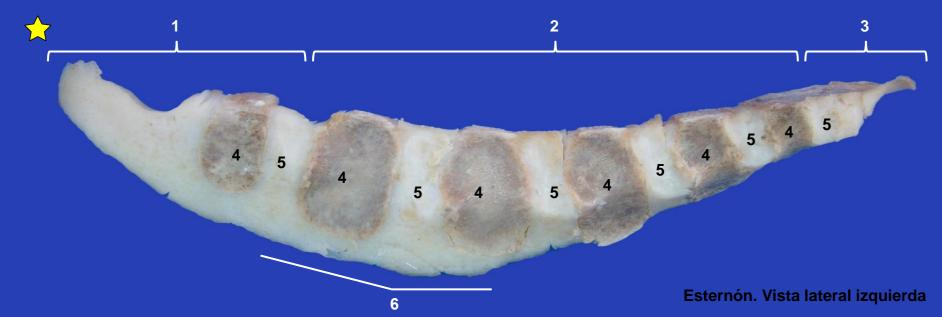

Esternón. Vista dorsal

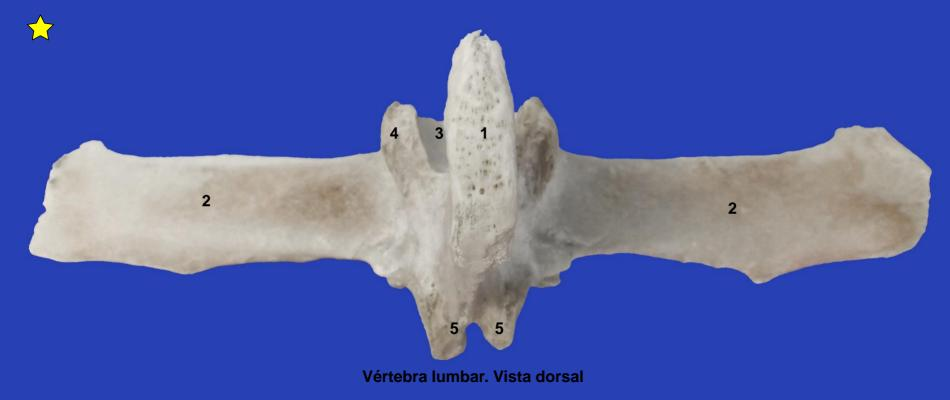

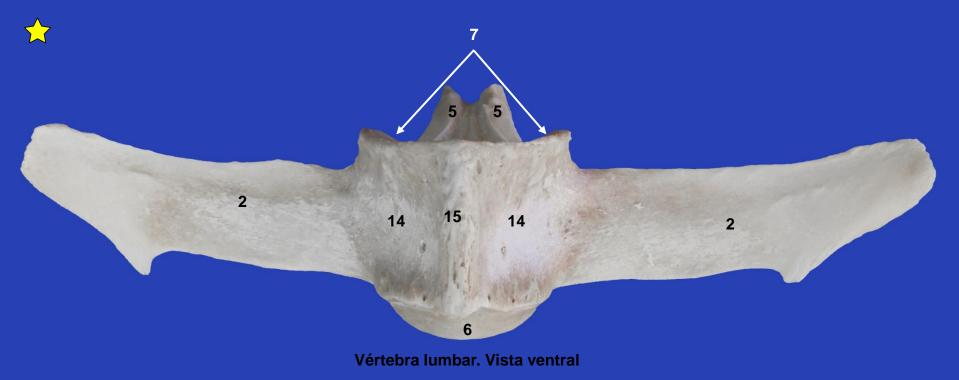

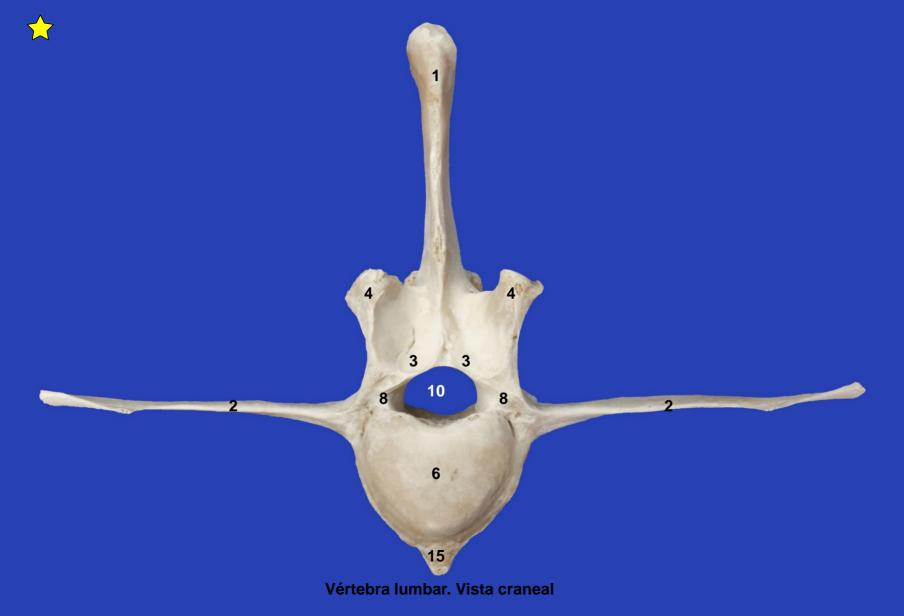

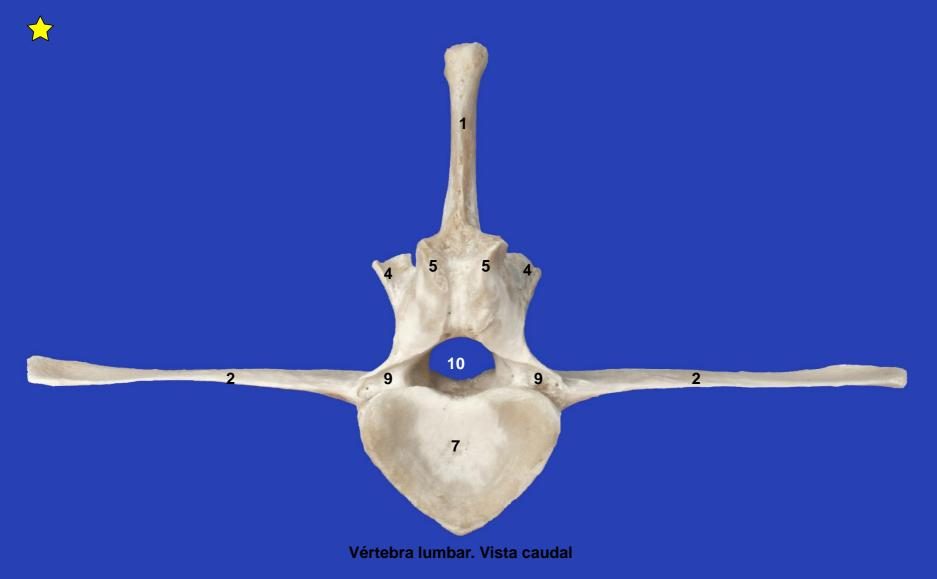

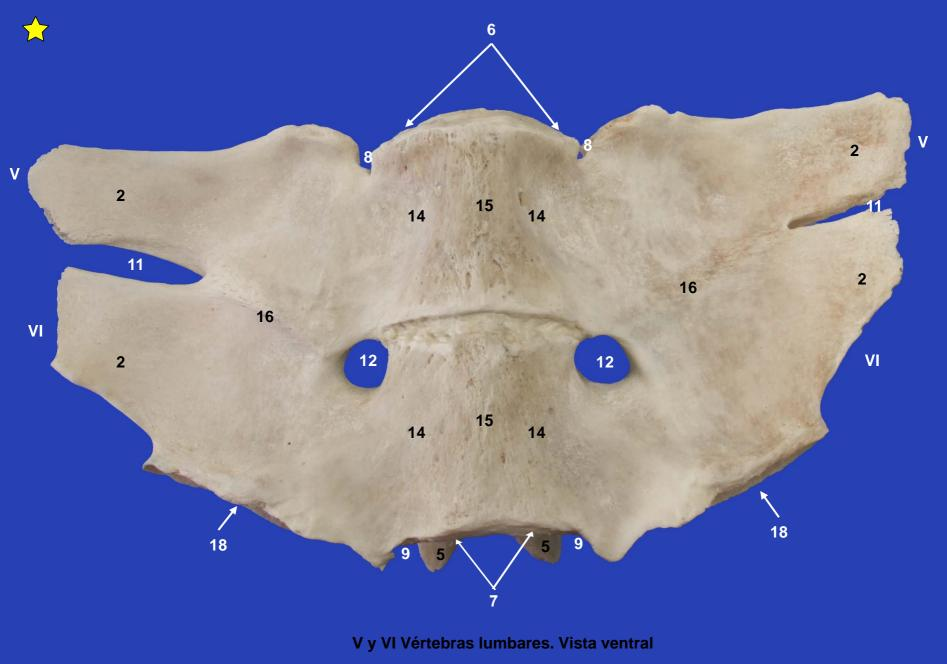

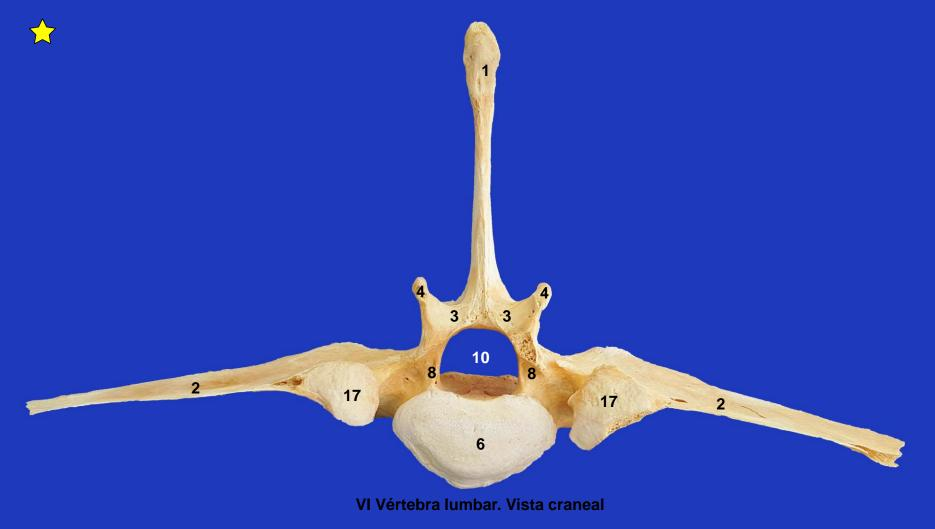

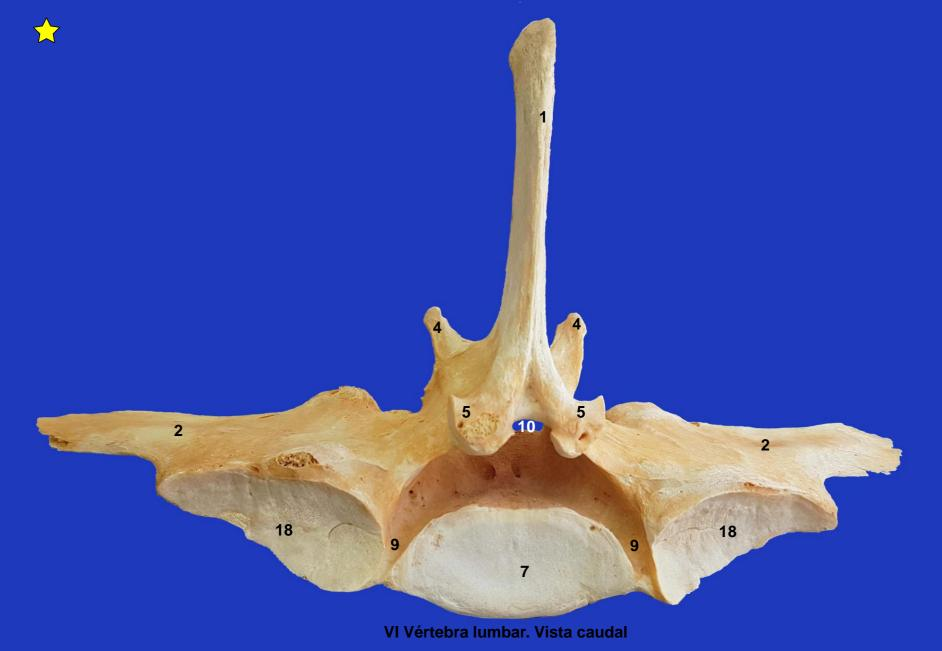

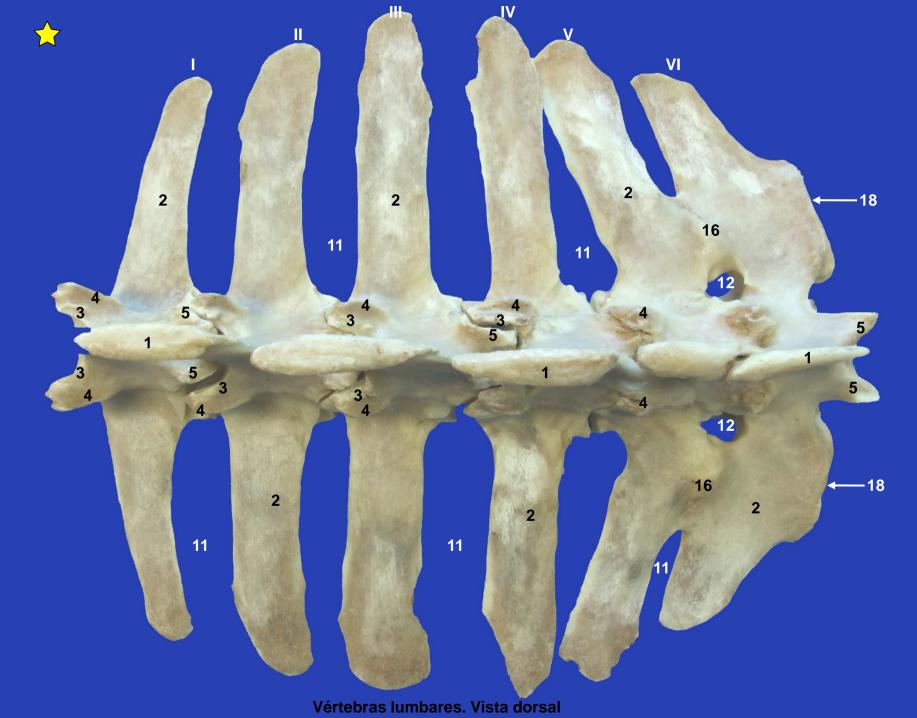

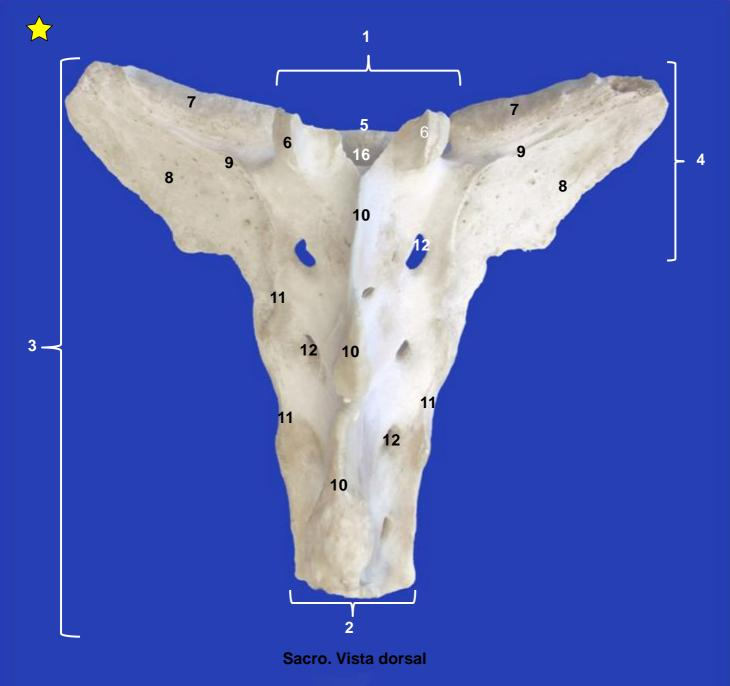

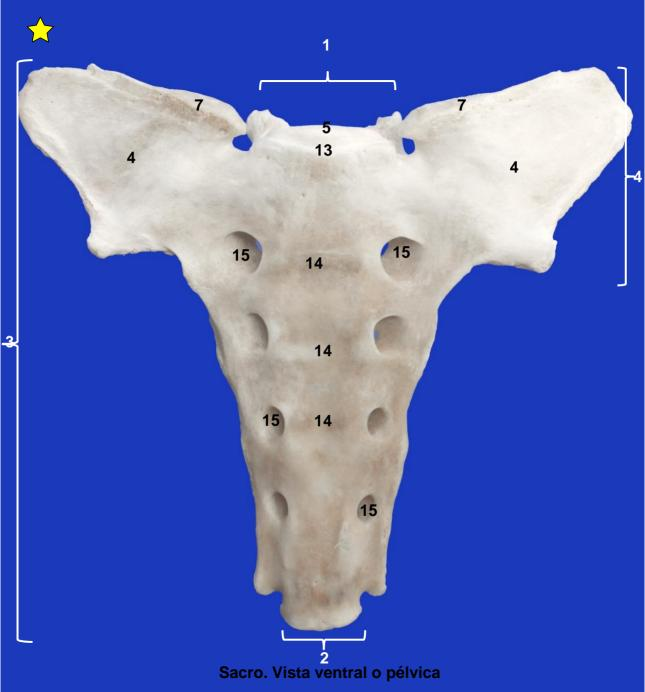

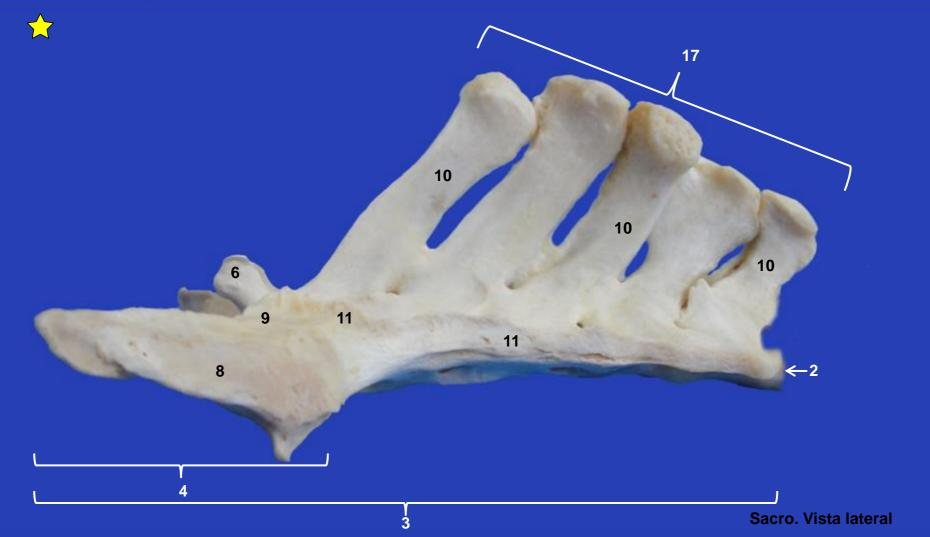

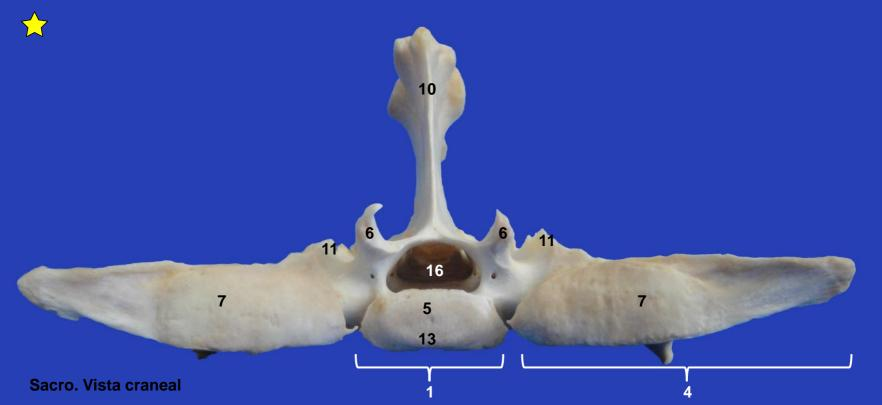

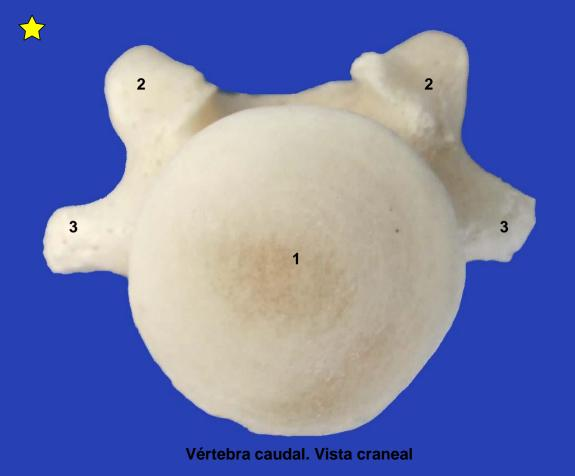

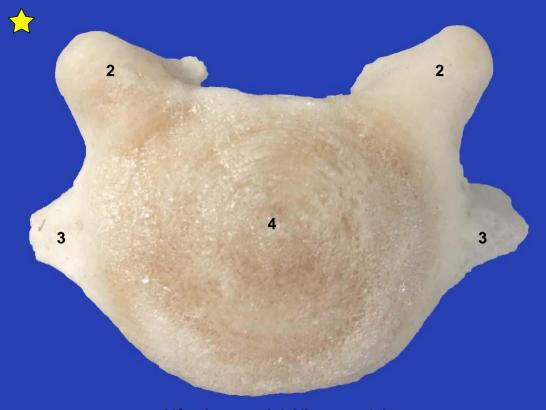

Vértebra caudal. Vista caudal





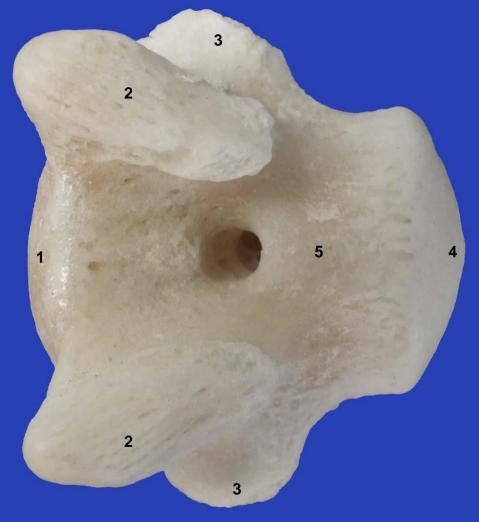

Vértebra caudal. Vista dorsal





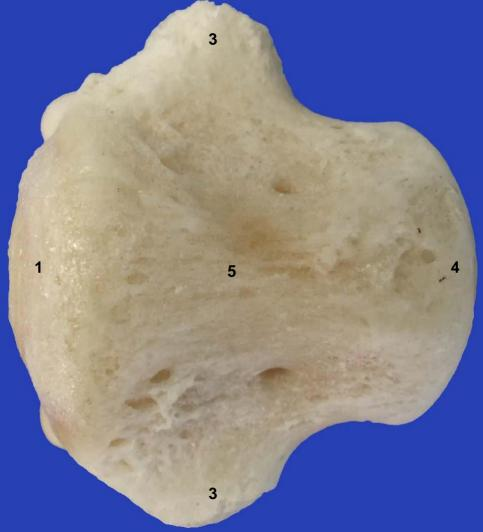

Vértebra caudal. Vista ventral