



Sección Departamental de Anatomía y Embriología  
Facultad de Veterinaria UCM

# ESQUELETO AXIAL BÓVIDO



Este obra está bajo una licencia de Creative Commons Reconocimiento-NoComercial-SinObraDerivada 4.0 Internacional.



1



11

5



37

2

Atlas. Vista dorsal



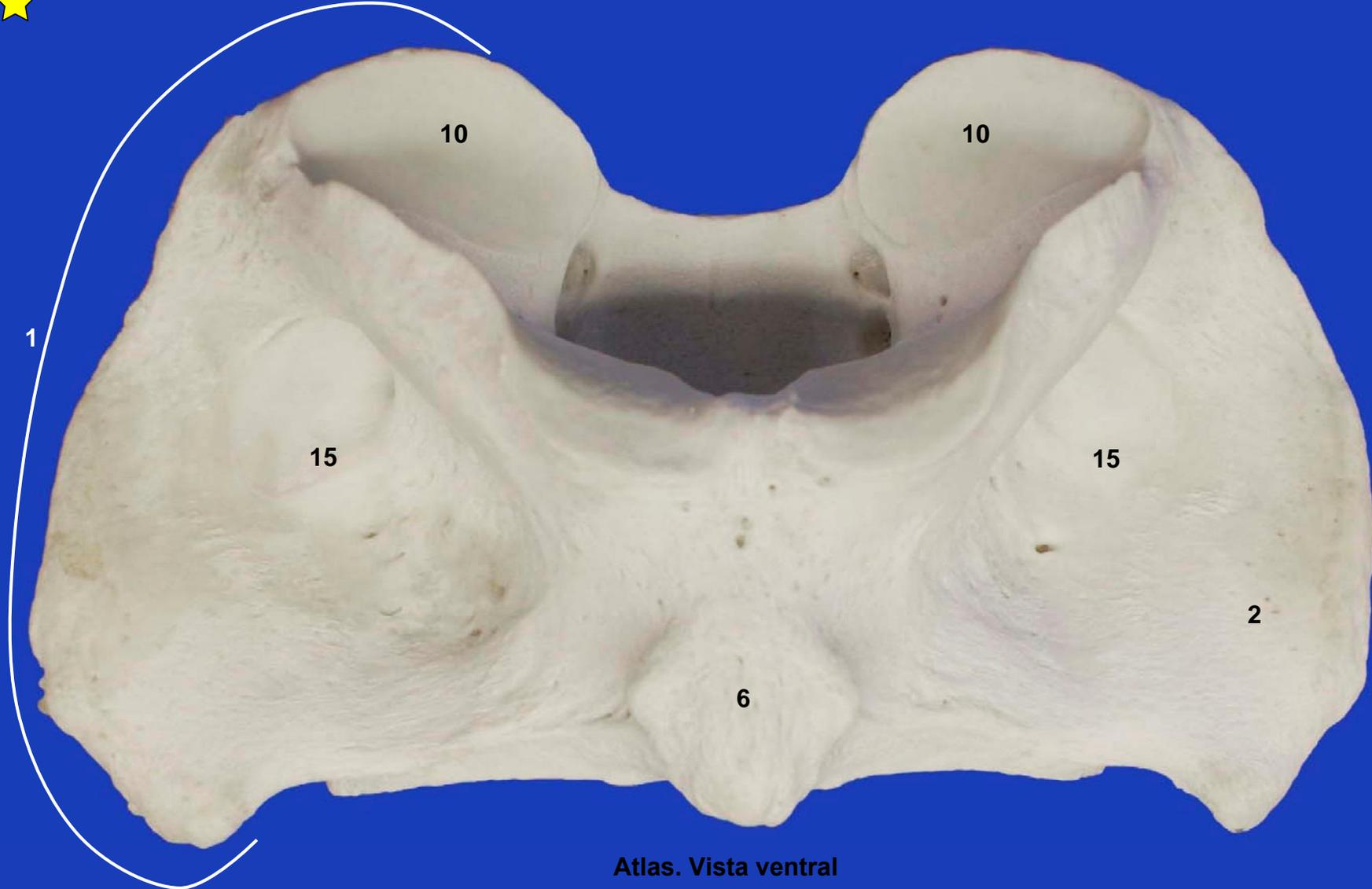

Atlas. Vista ventral



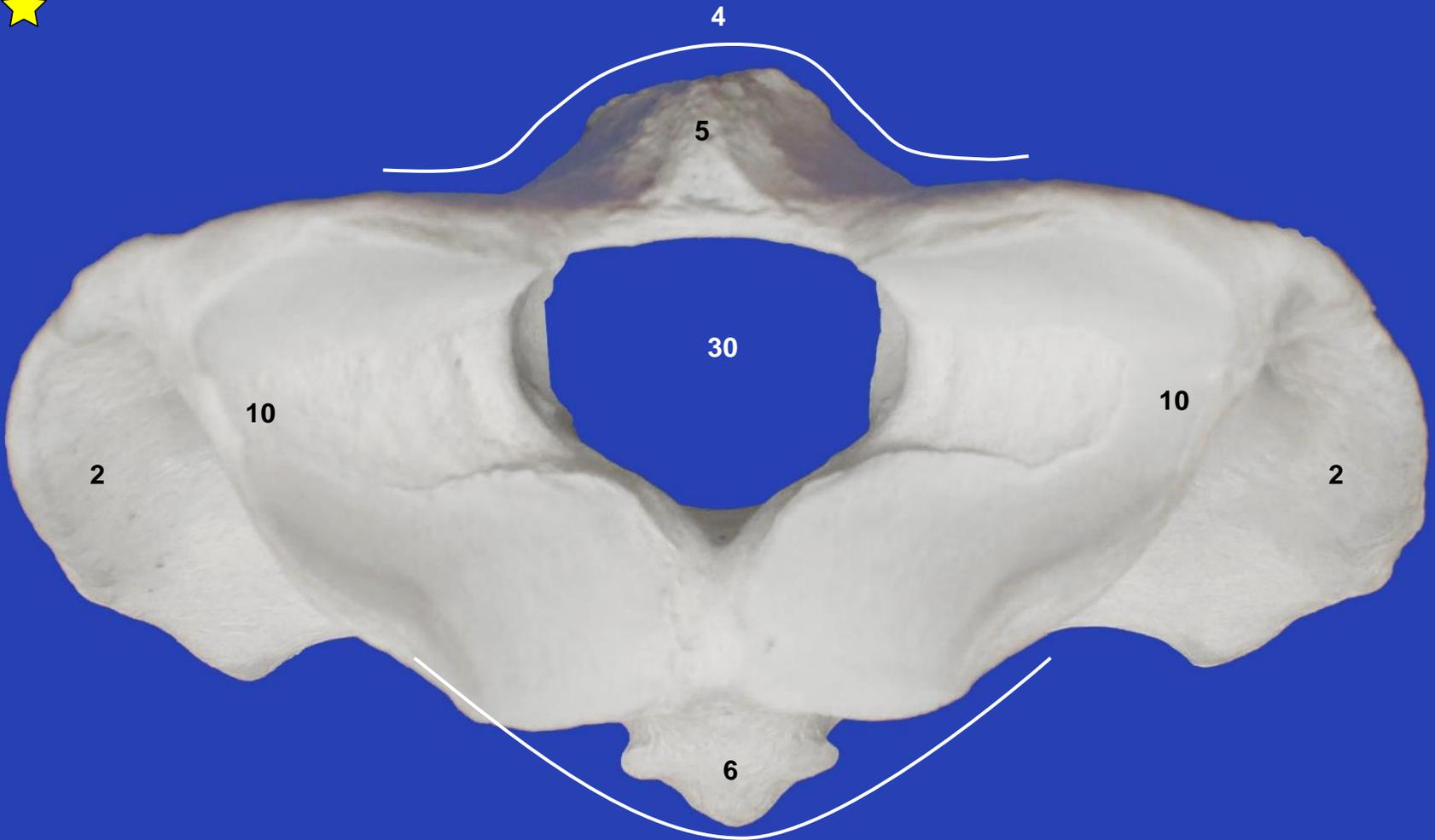

3  
Atlas. Vista craneal



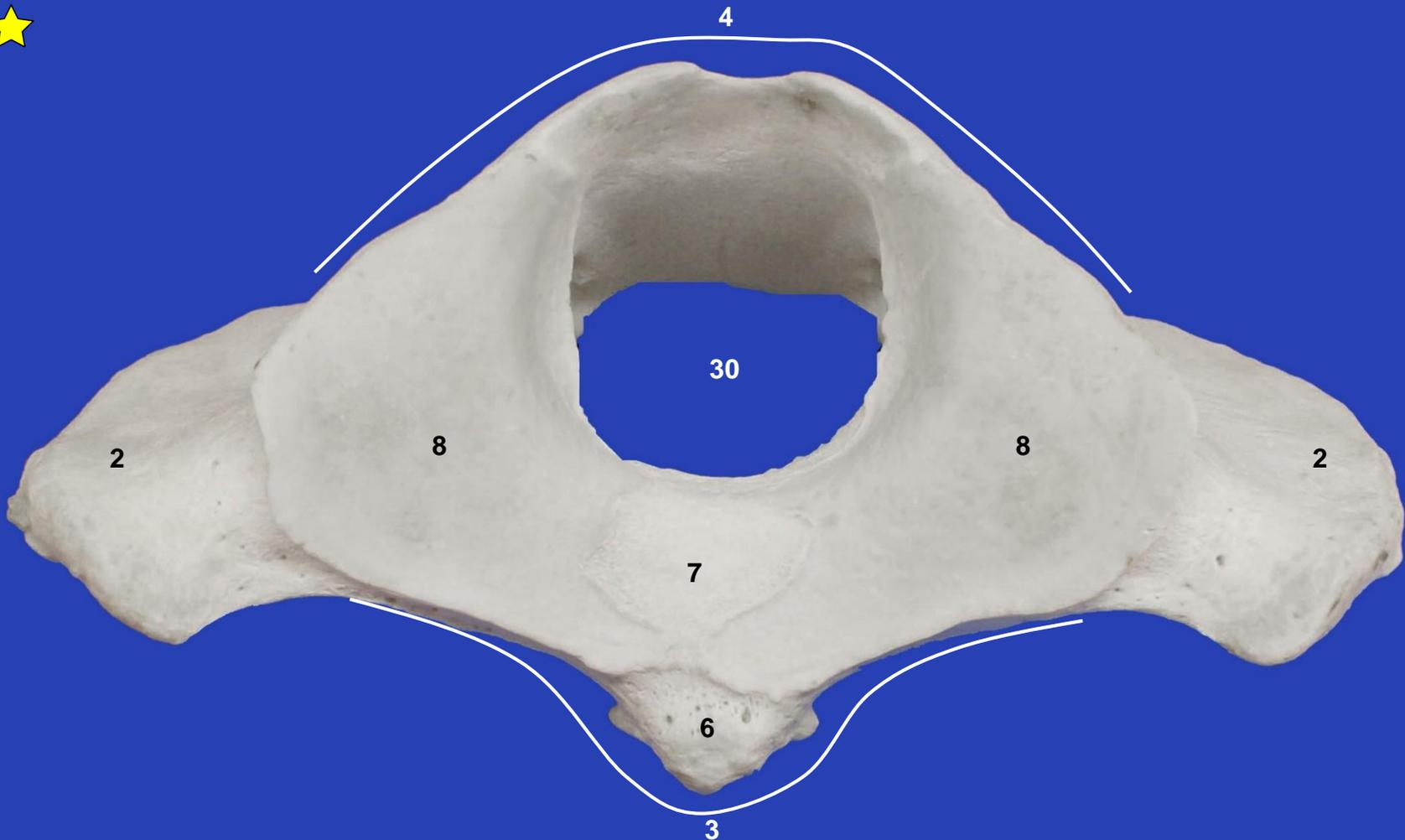

**Atlas. Vista caudal**



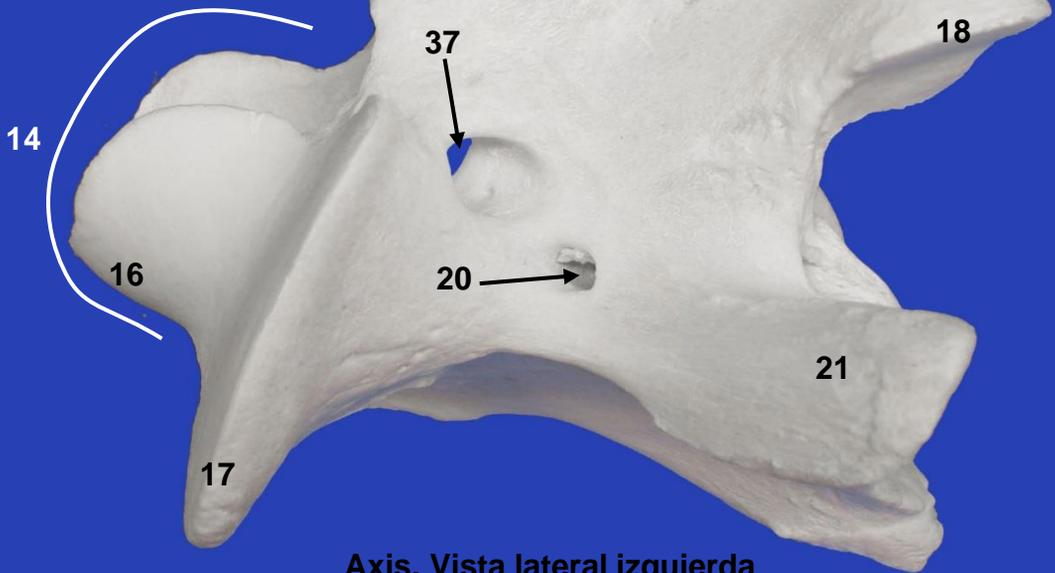

**Axis. Vista lateral izquierda**



12

30

14

17

17

Axis. Vista craneal



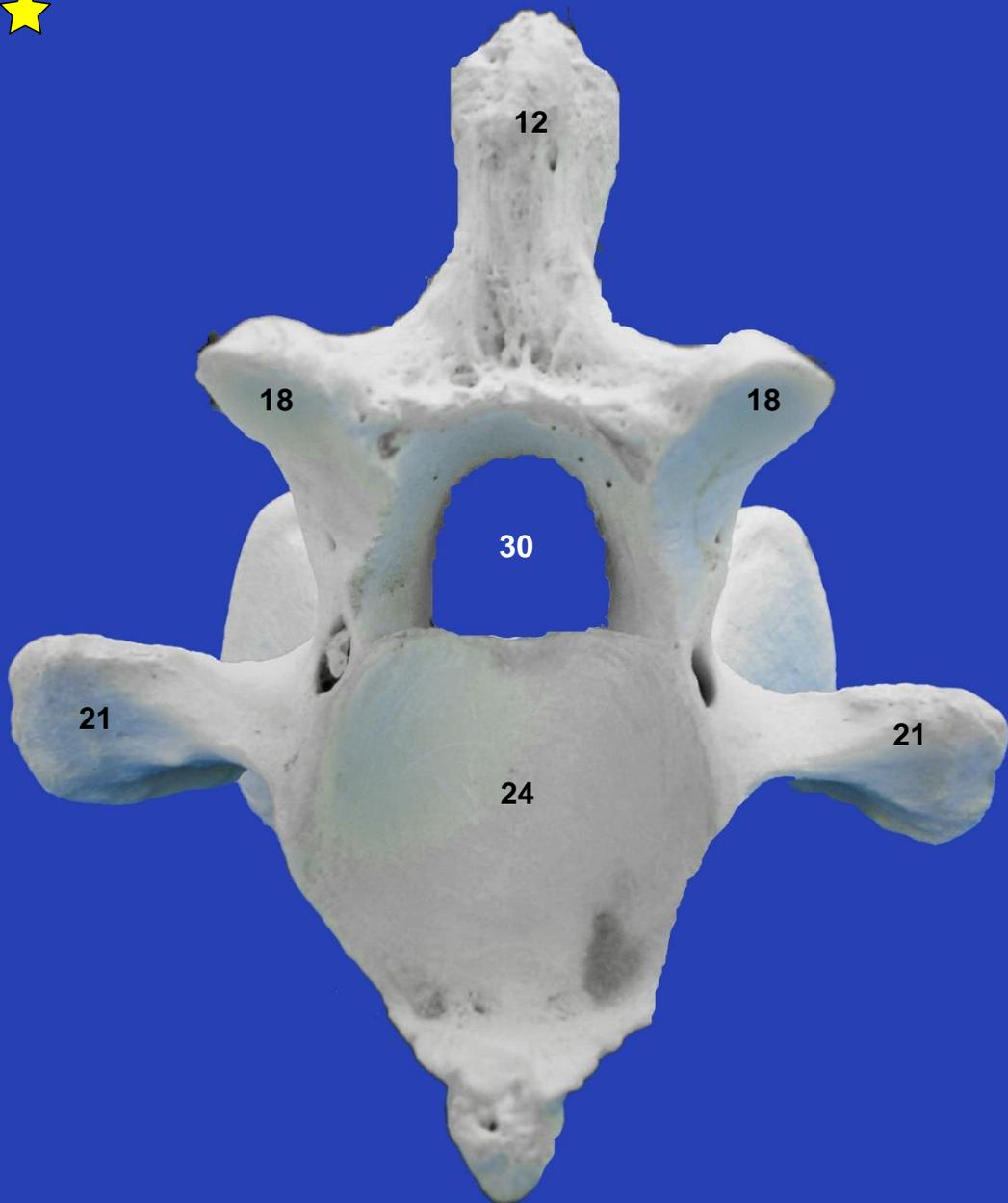

**Axis. Vista caudal**



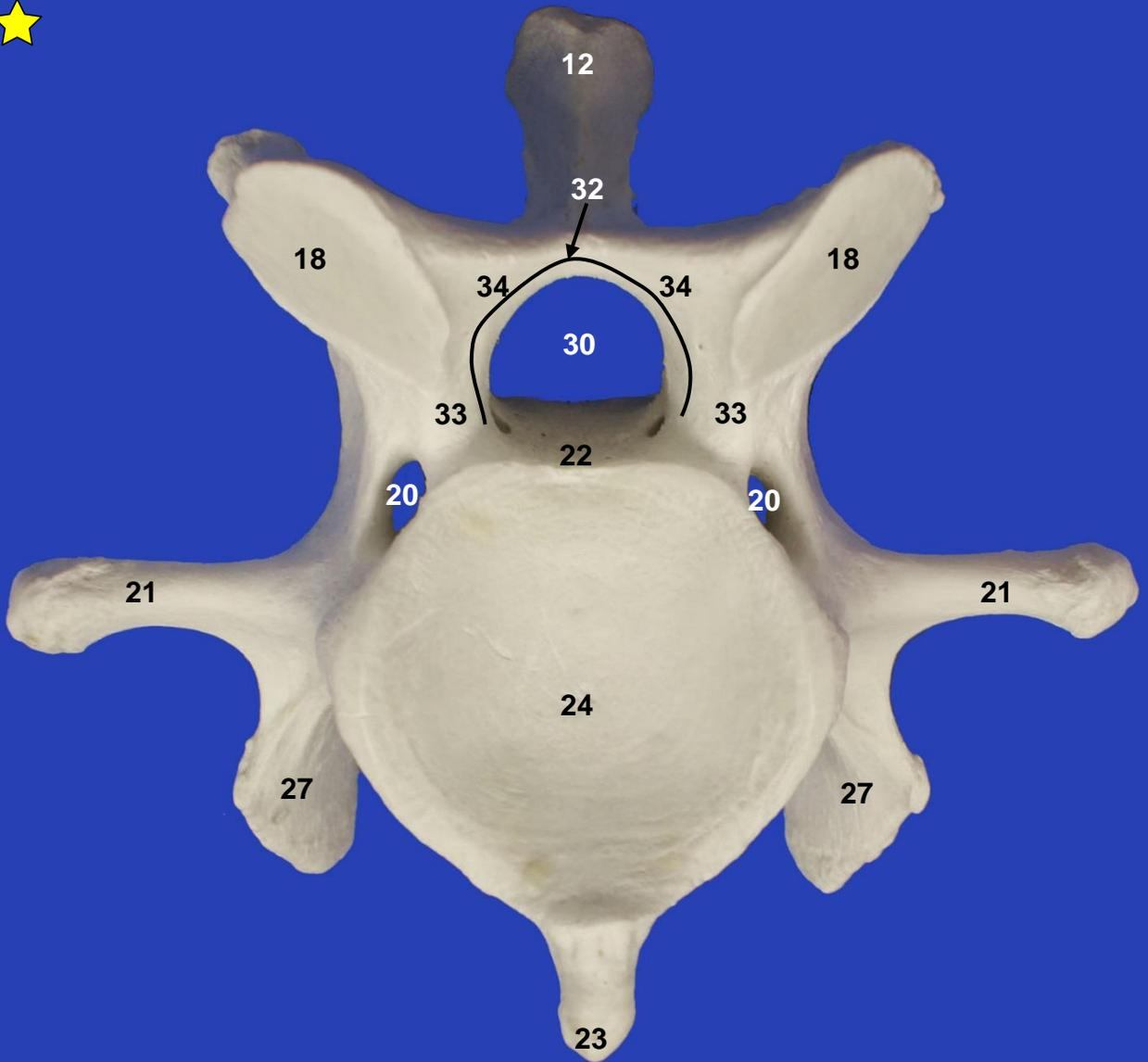

**Vértebra cervical. Vista caudal**

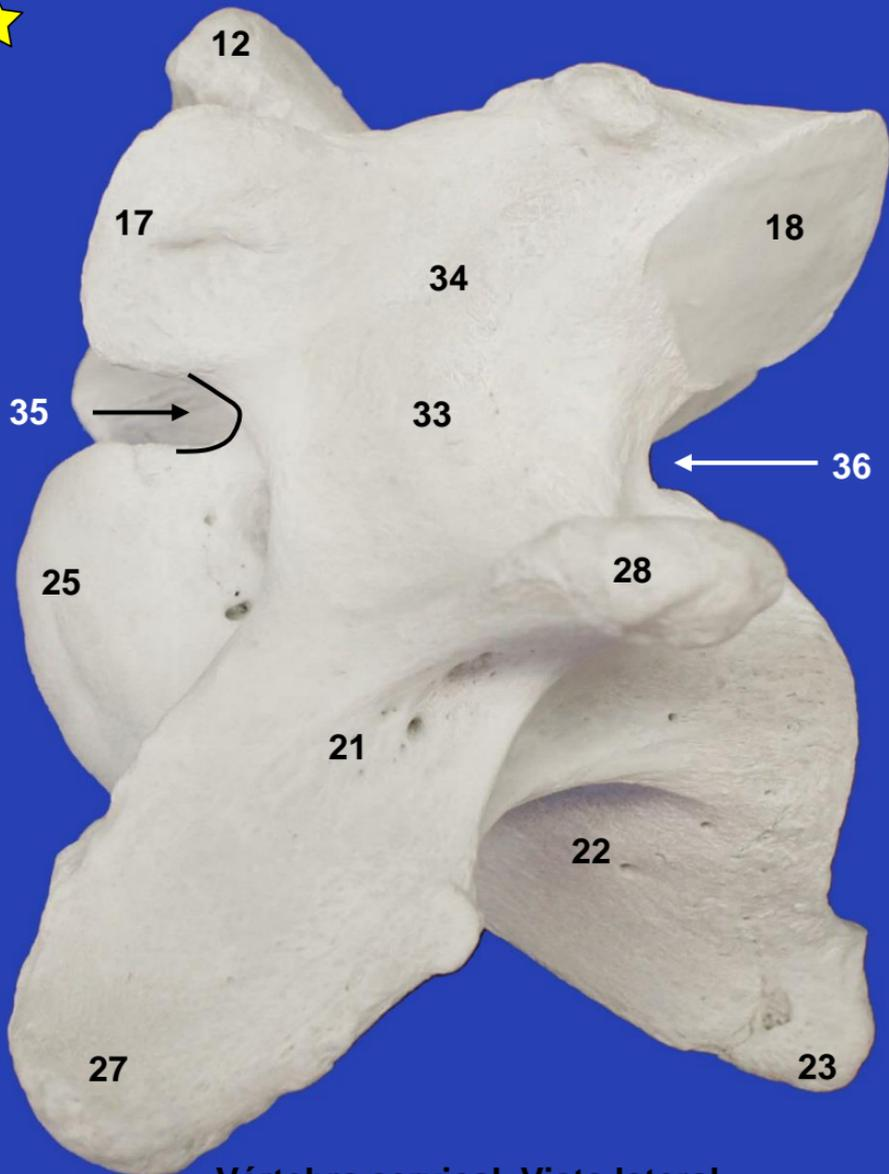

**Vértebra cervical. Vista lateral**

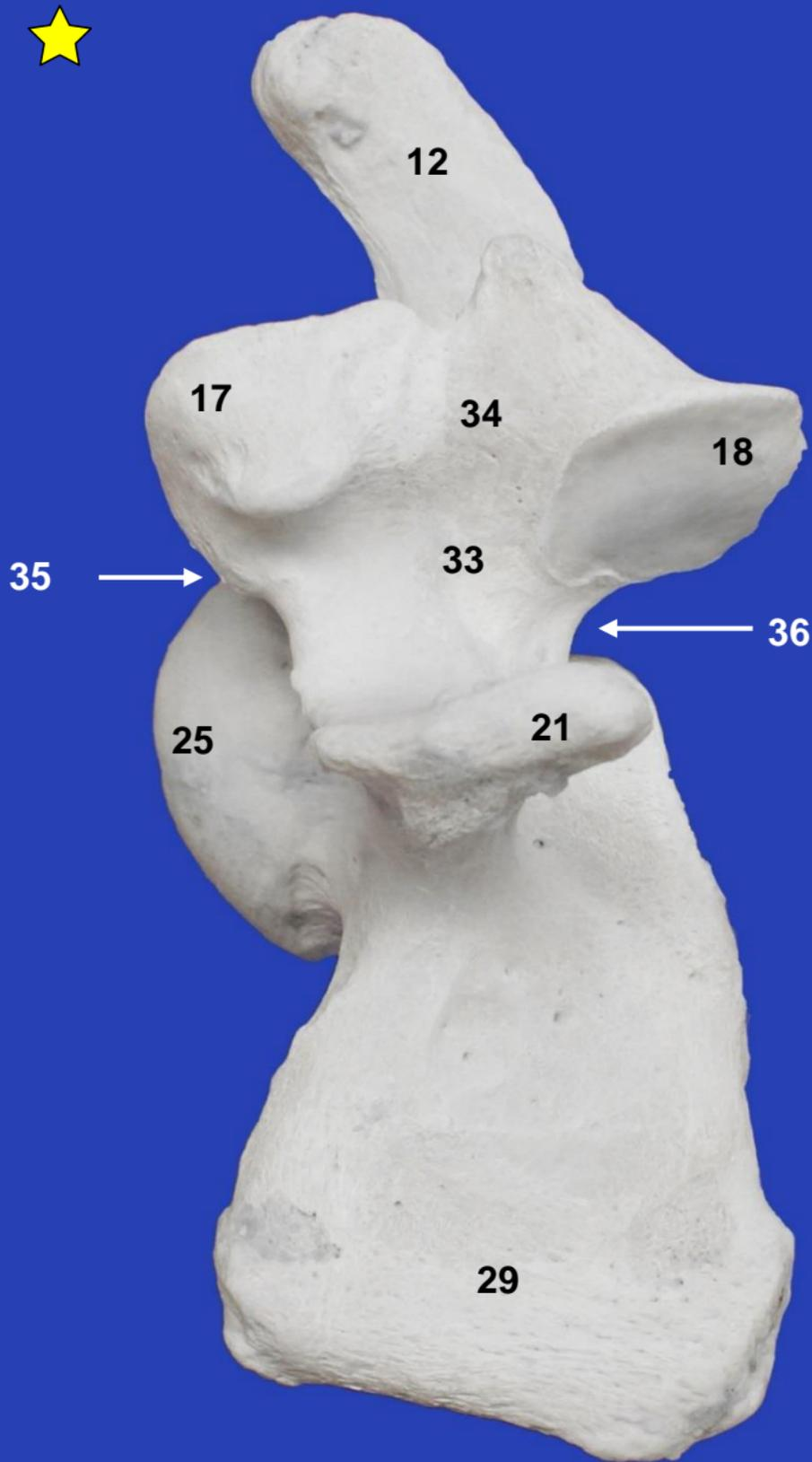

VI vértebra cervical. Vista lateral izquierda



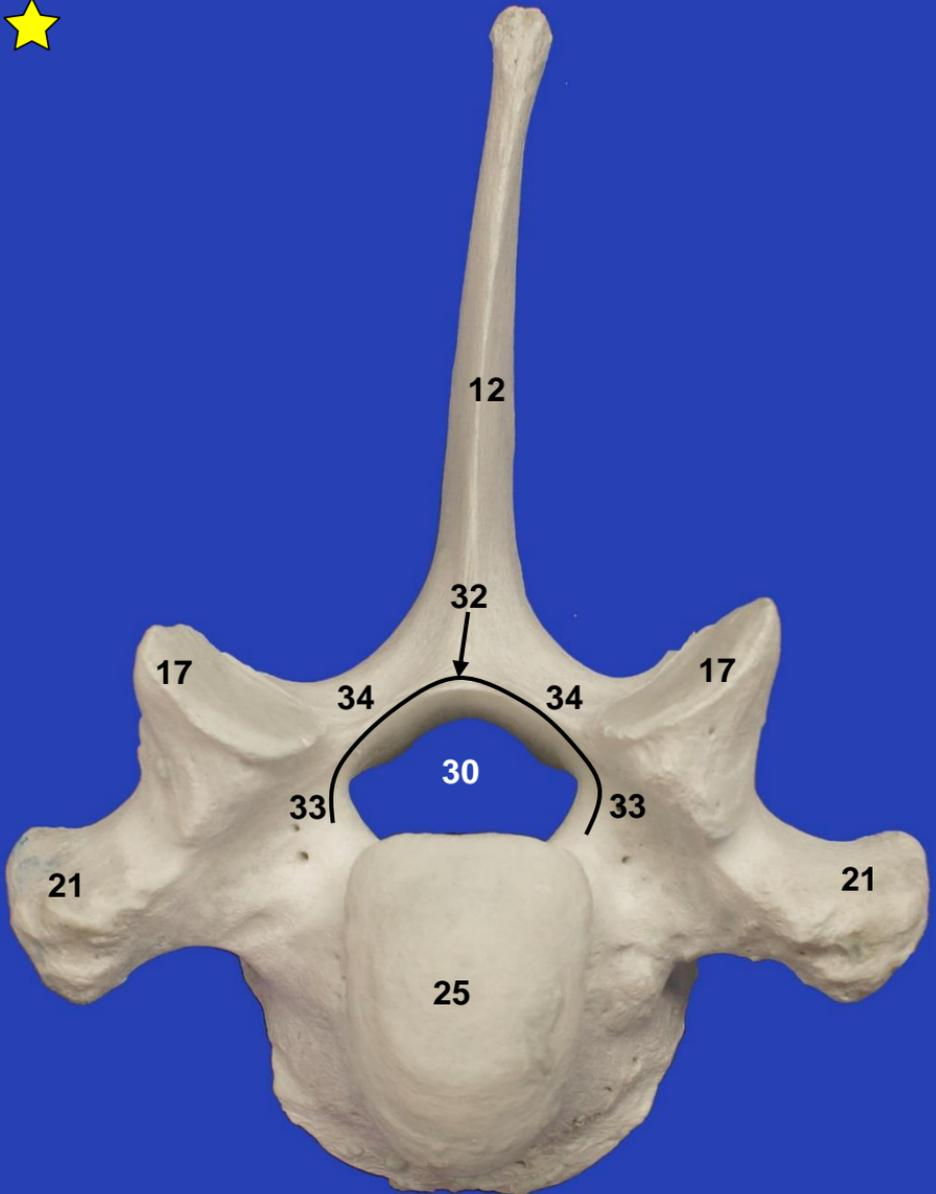

VII vértebra cervical. Vista craneal



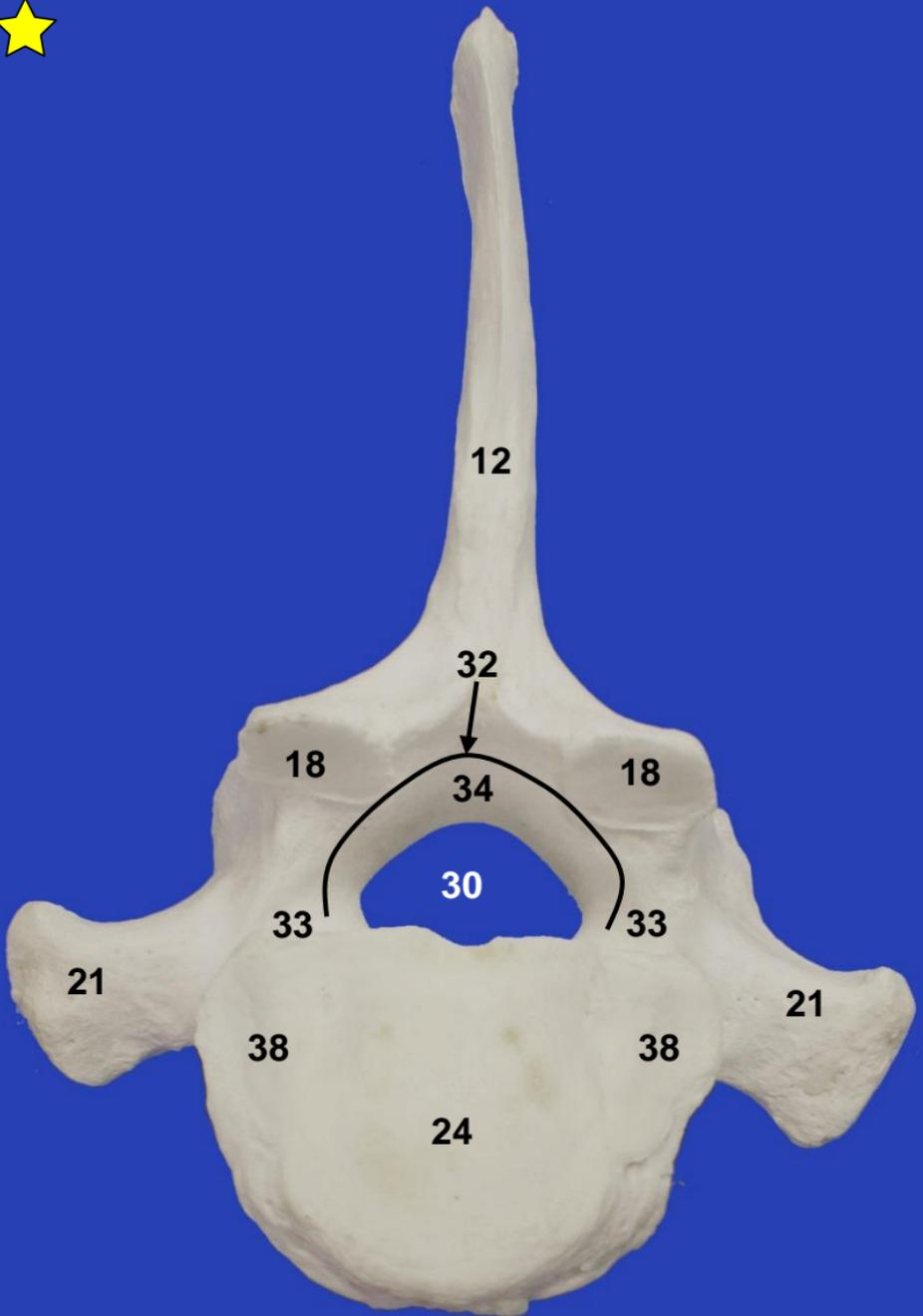

VII vértebra cervical. Vista caudal



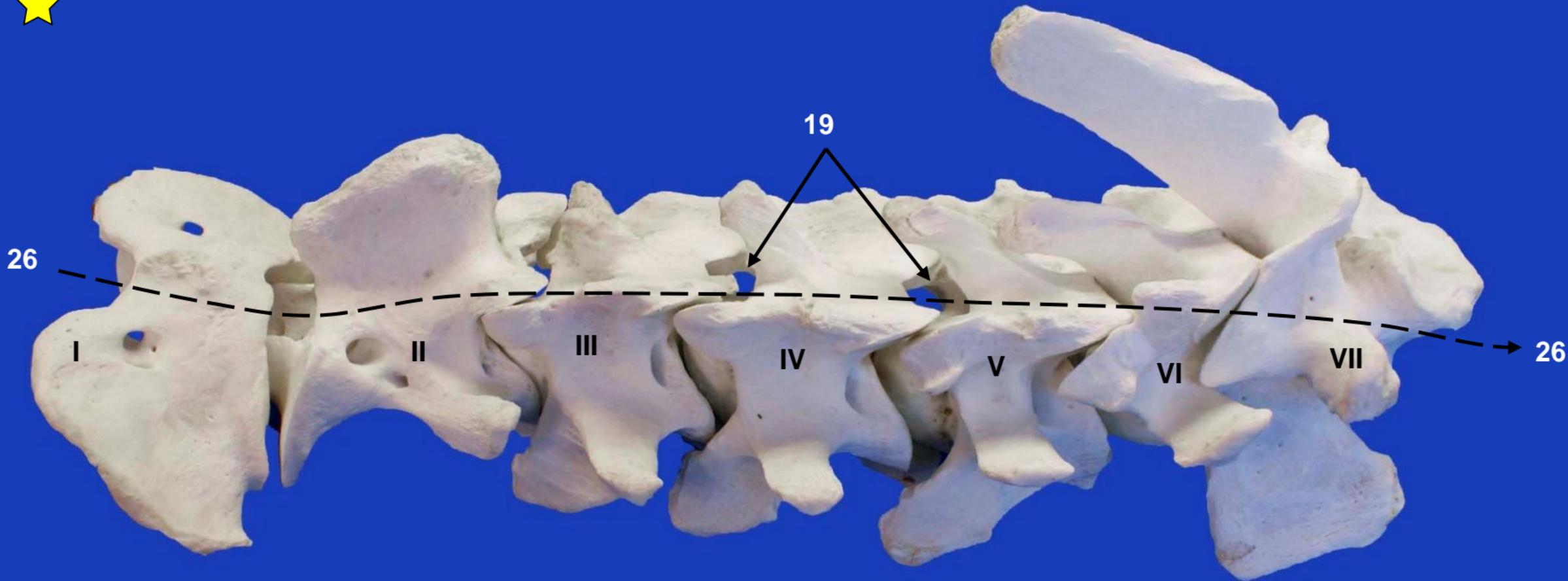

Vértebras cervicales. Vista lateral izquierda



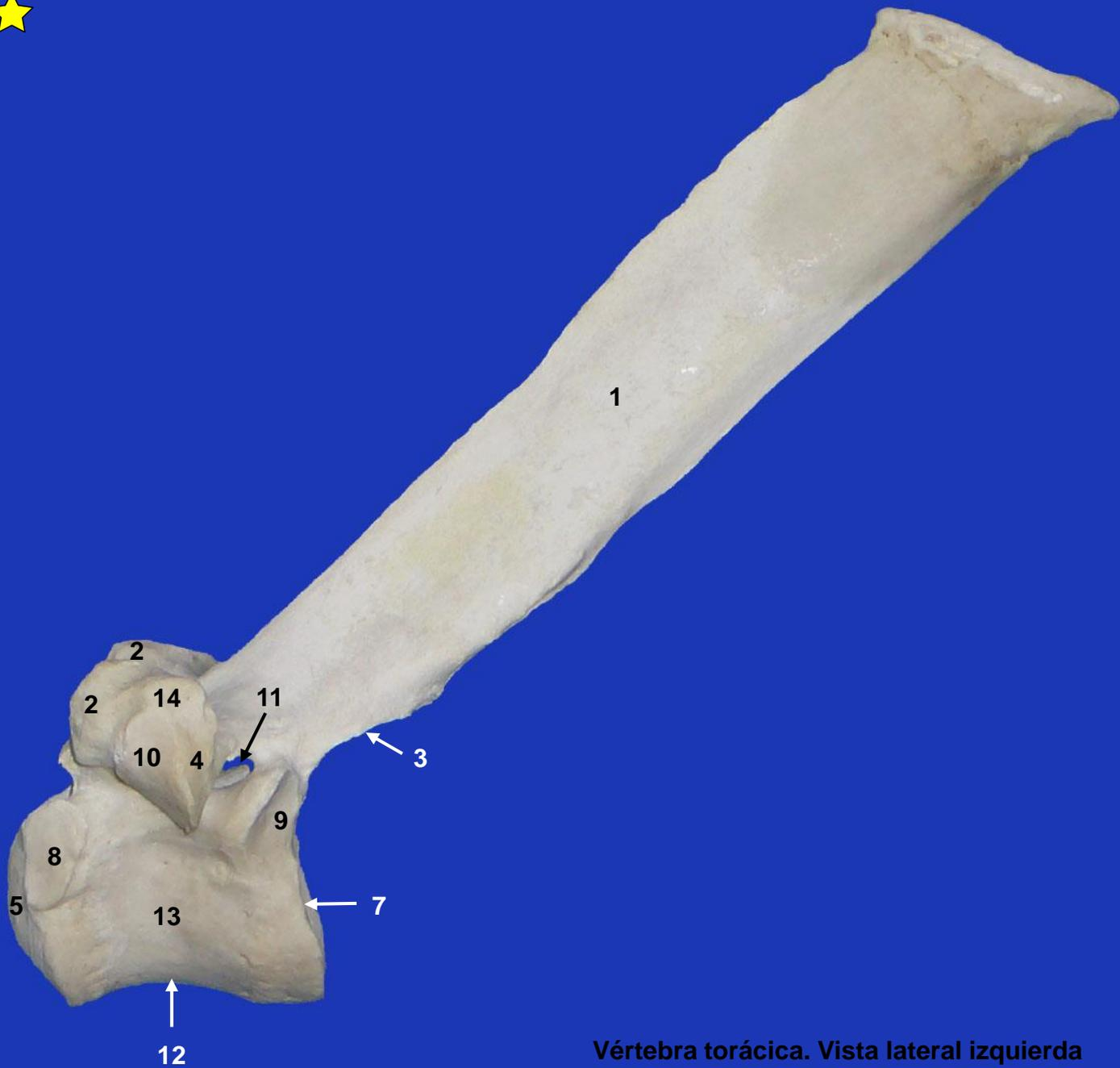

Vértebra torácica. Vista lateral izquierda

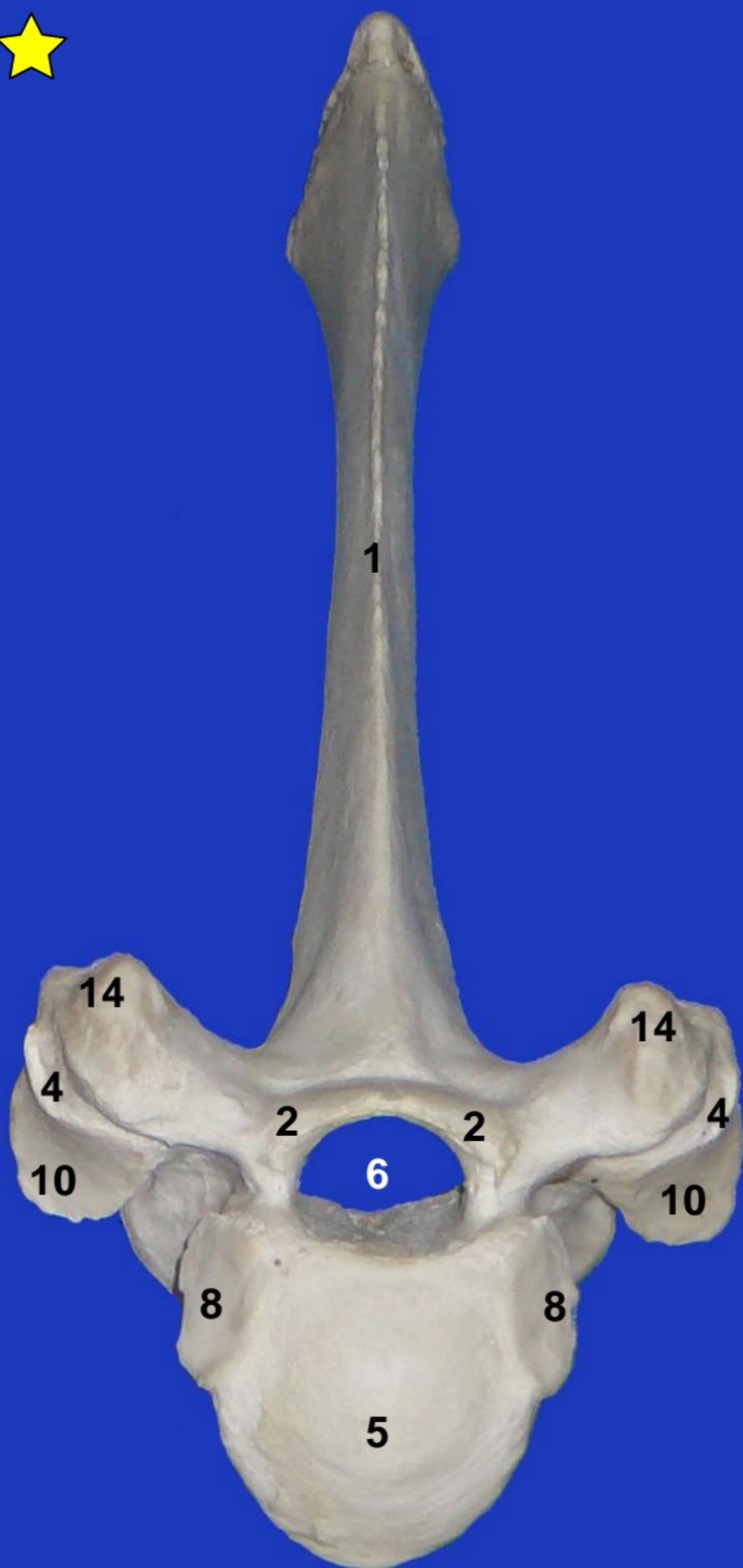

**Vértebra torácica. Vista craneal**

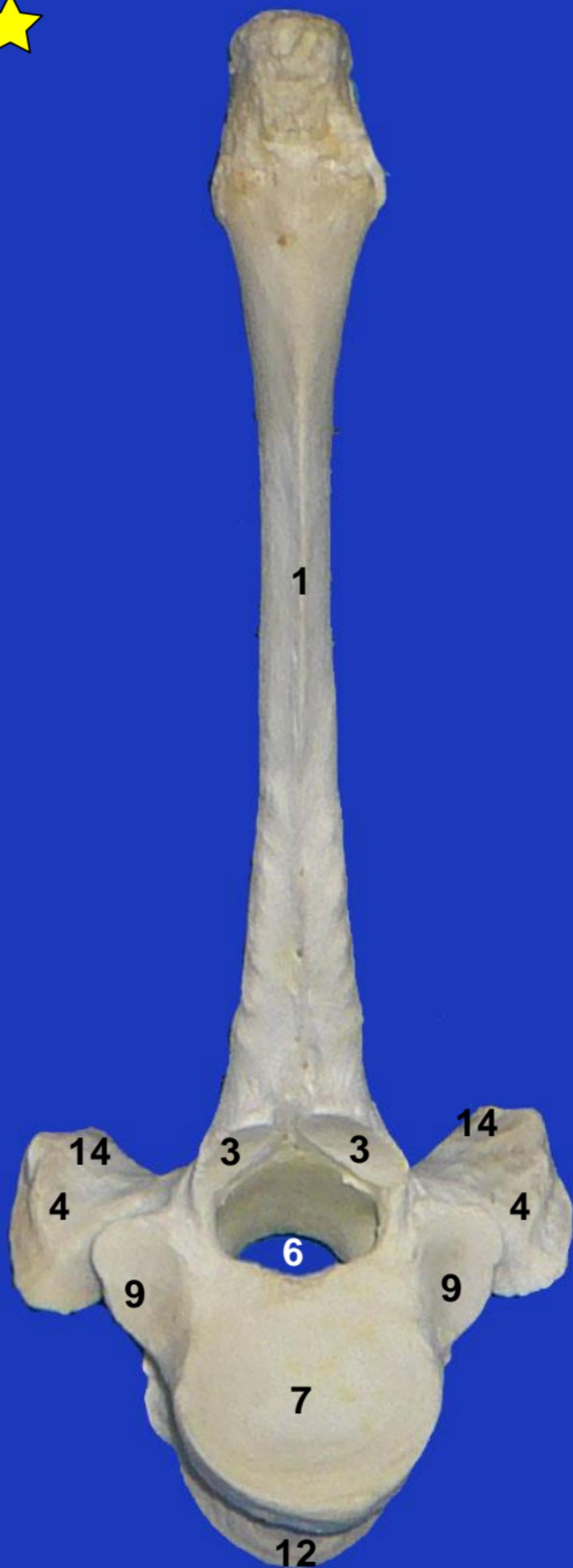

**Vértebra torácica. Vista caudal**





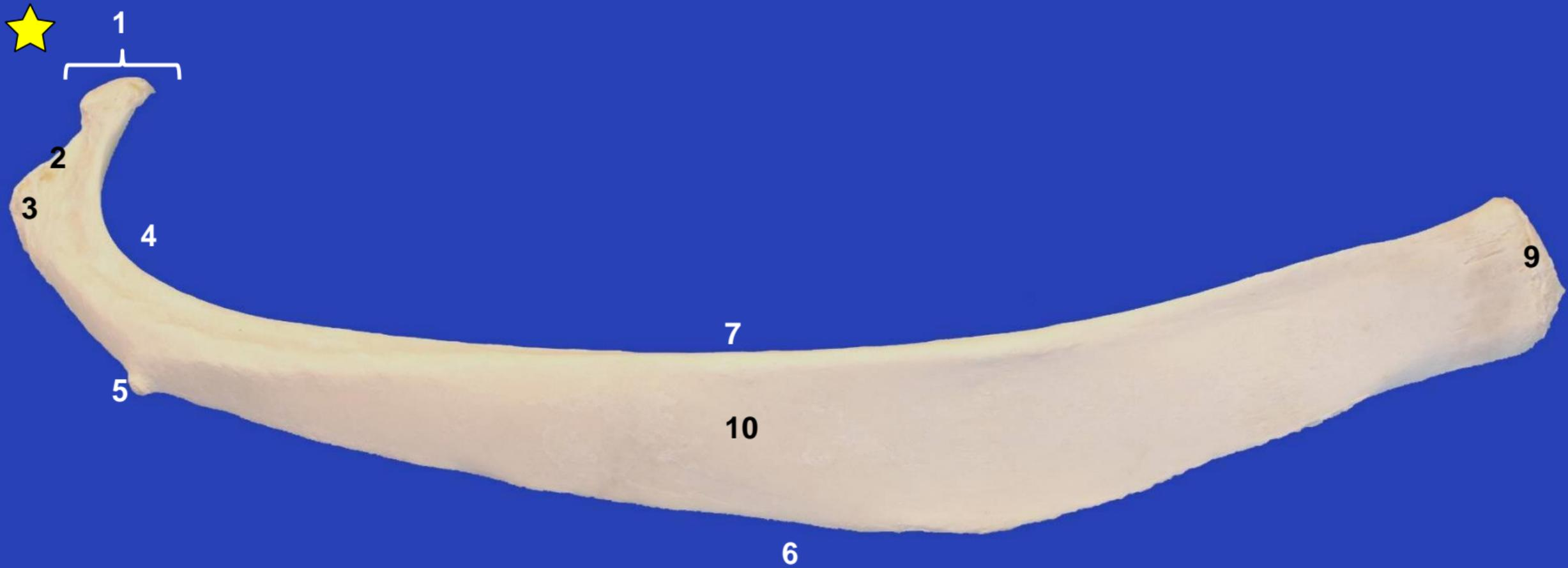

**Costilla. Vista lateral**



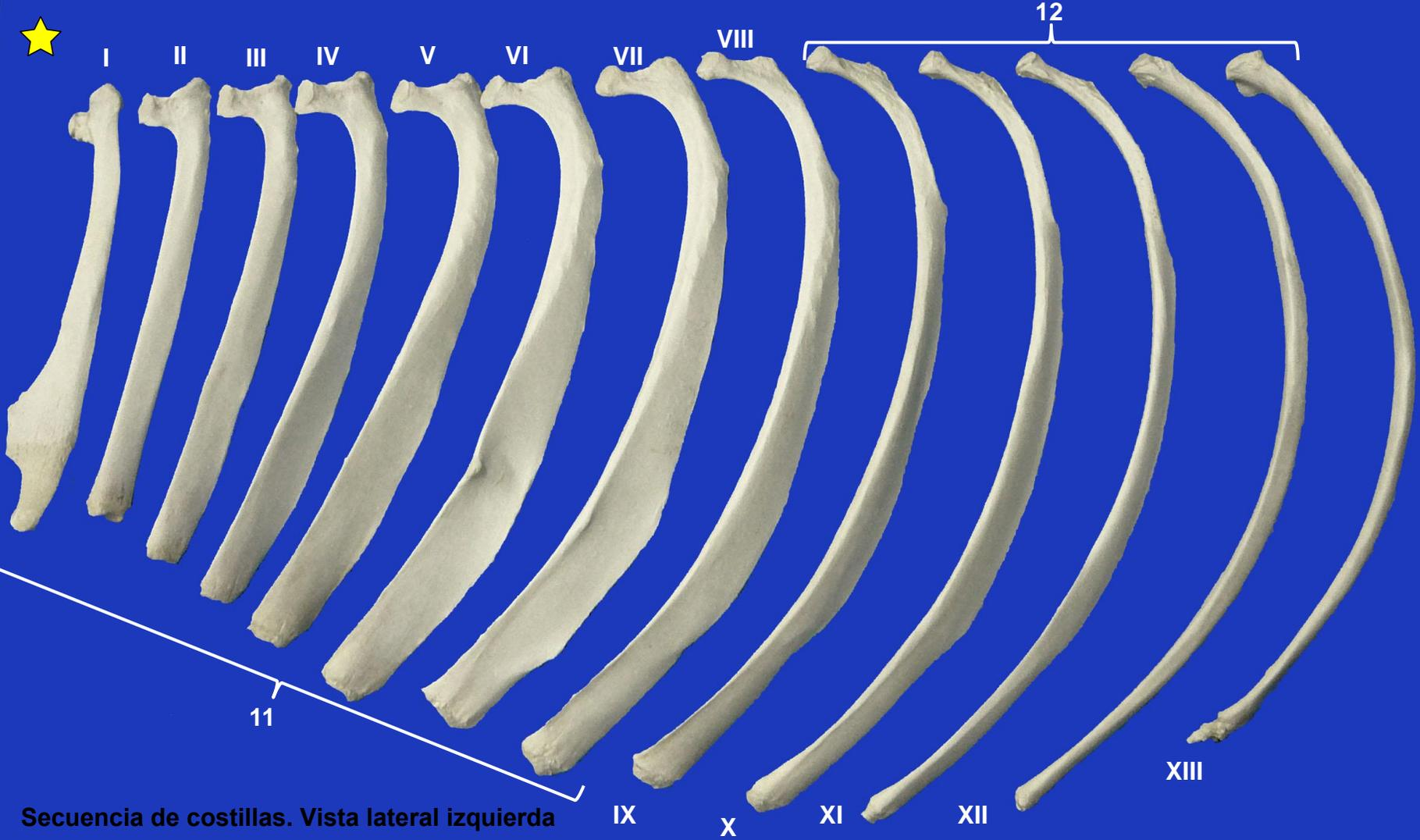

Secuencia de costillas. Vista lateral izquierda

IX

X

XI

XII

XIII



**Esternón. Vista lateral izquierda**



**Esternón. Vista dorsal**



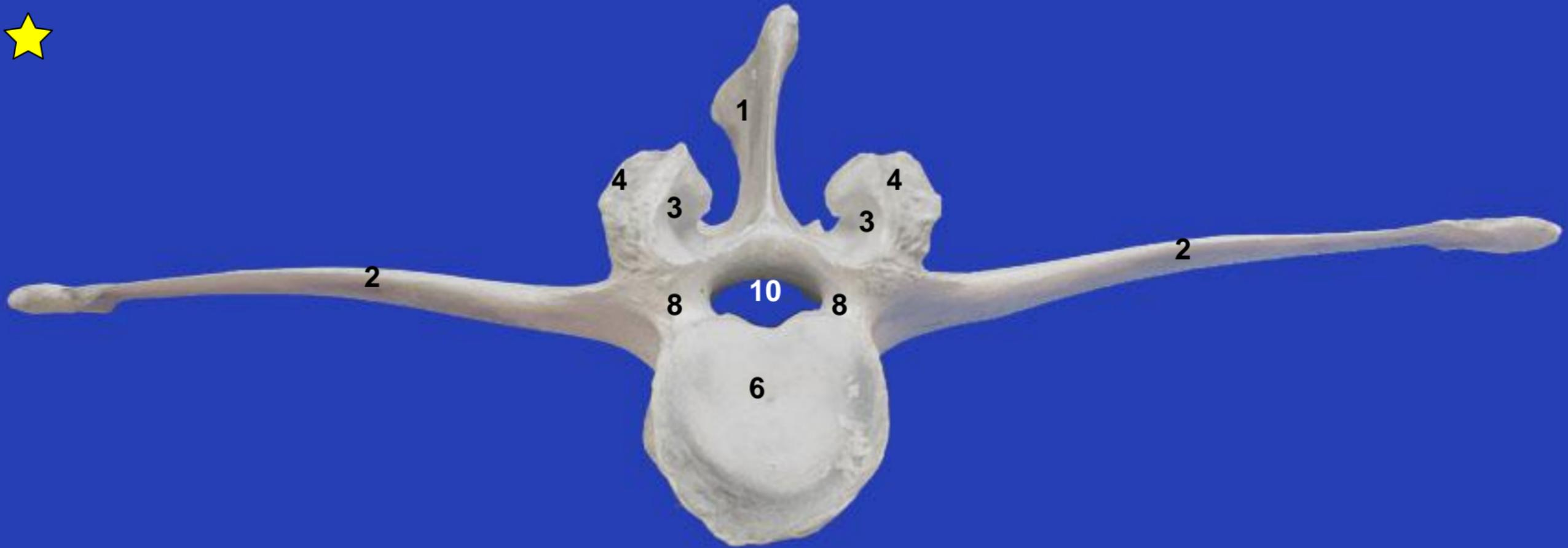

**Vértebra lumbar. Vista craneal**



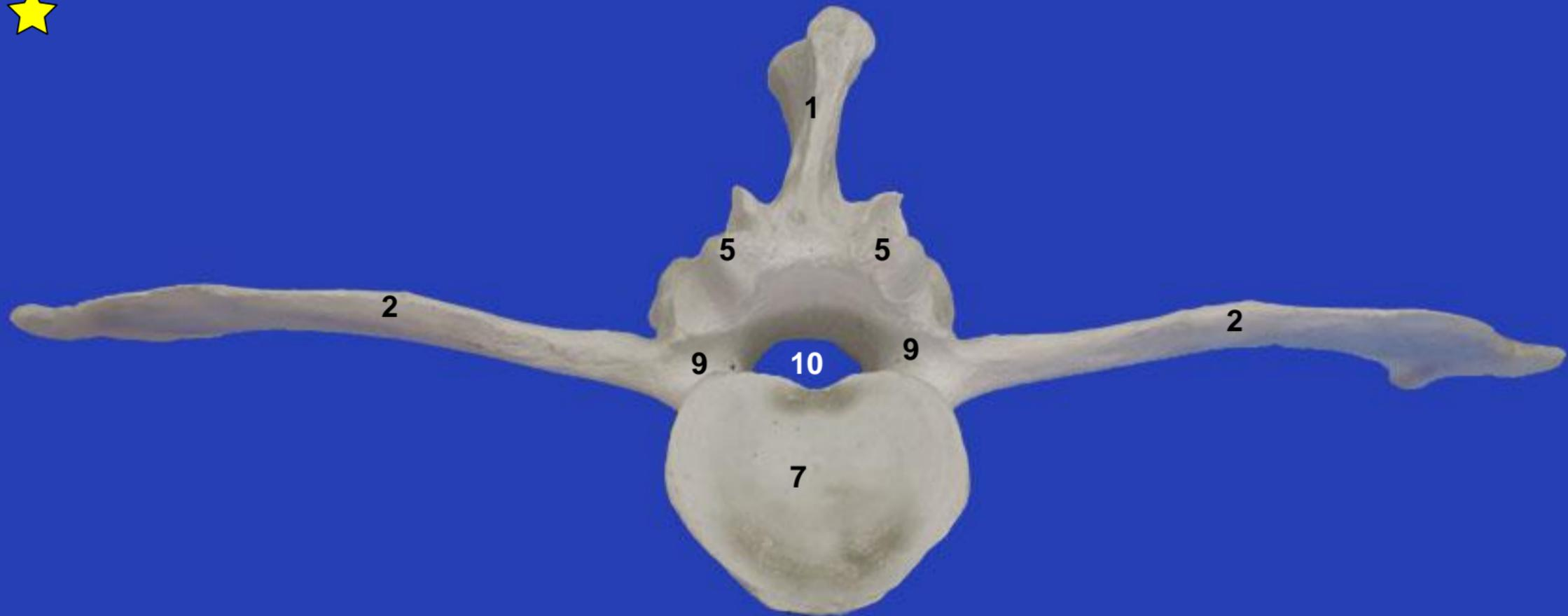

Vértebra lumbar. Vista caudal



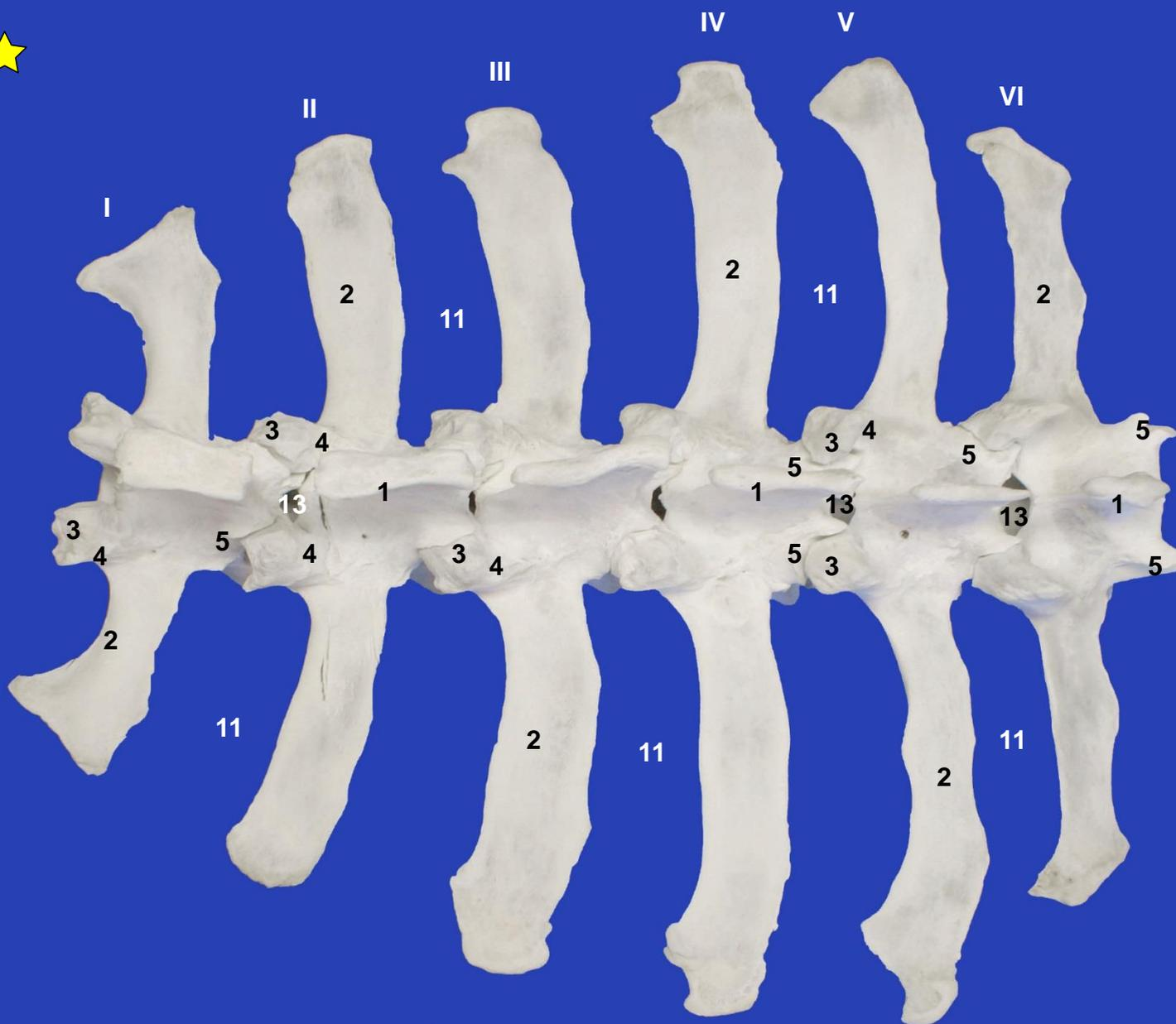

Vértebras lombares. Vista dorsal



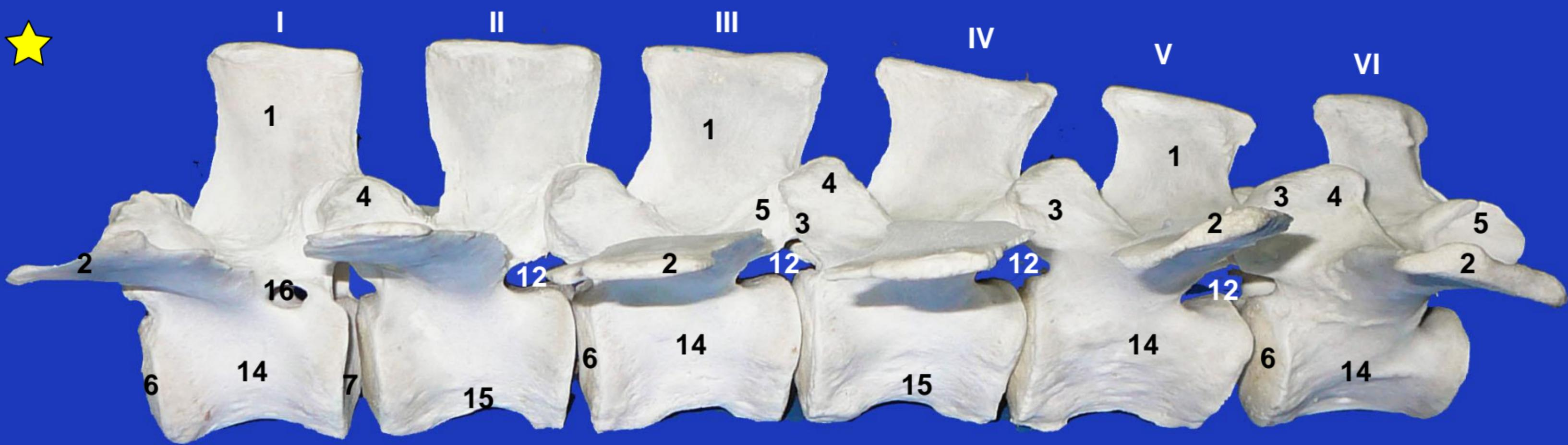

Vértebras lumbares. Vista lateral izquierda



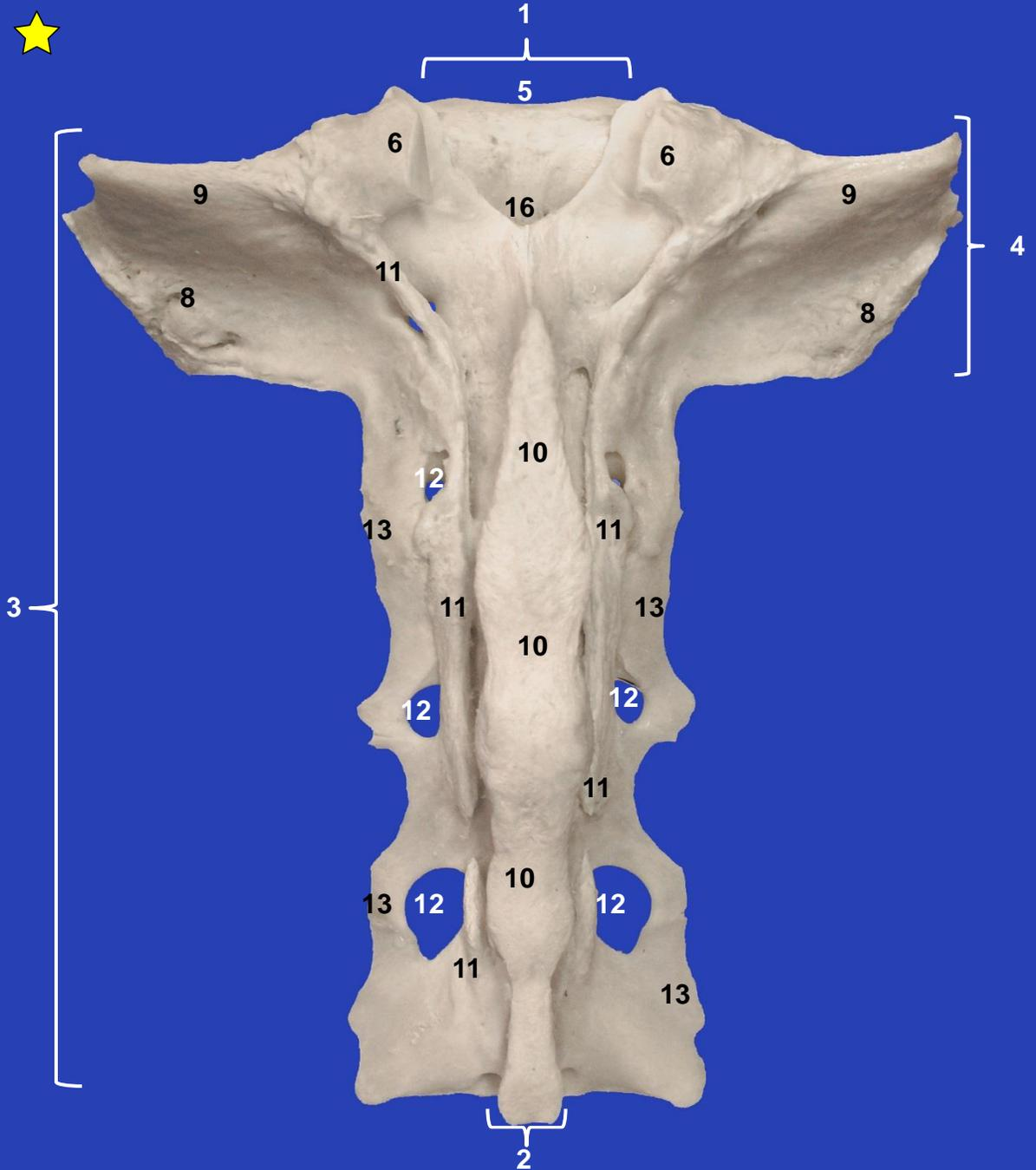

Sacro. Vista dorsal

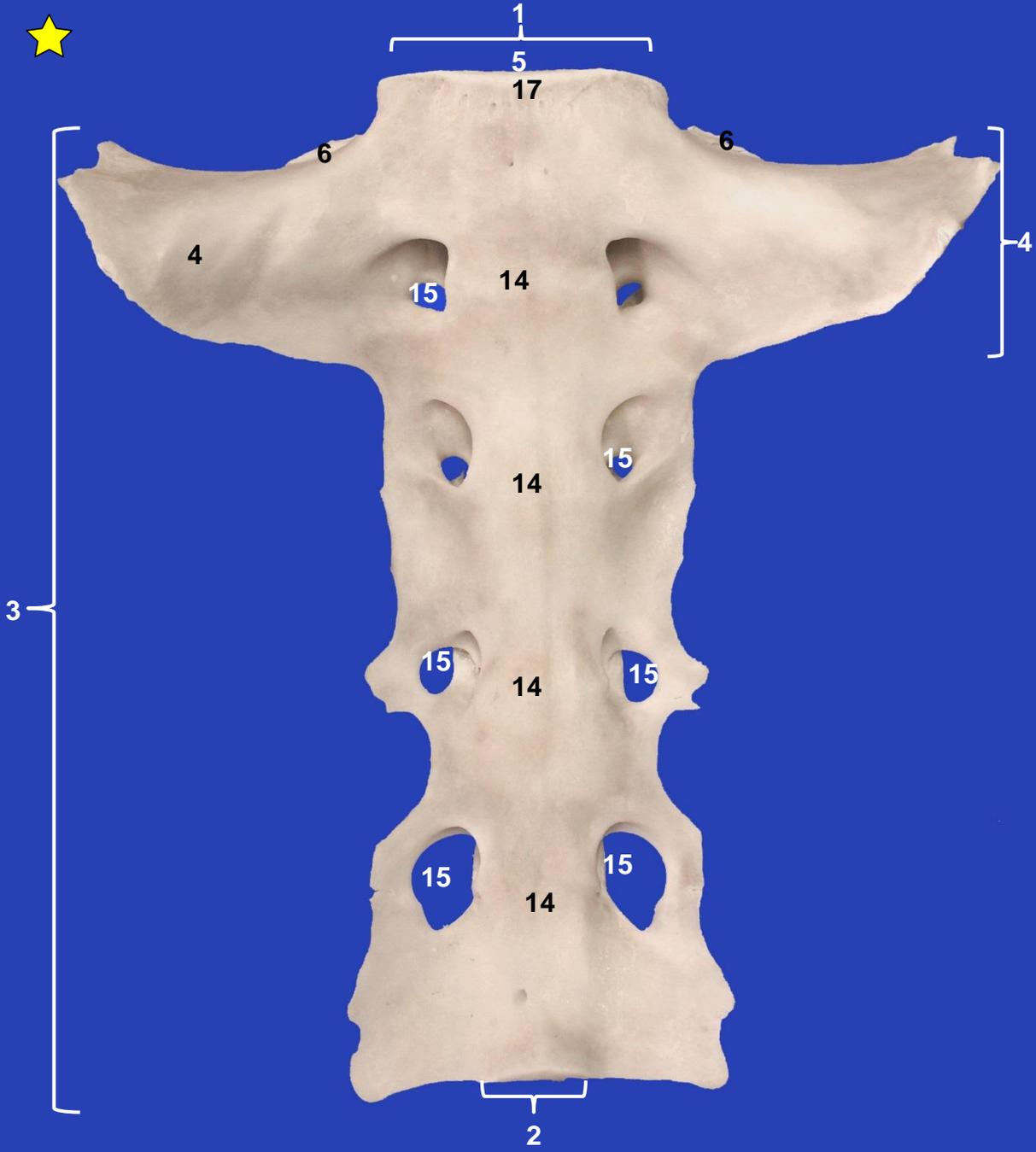

Sacro. Vista ventral o p�lvica



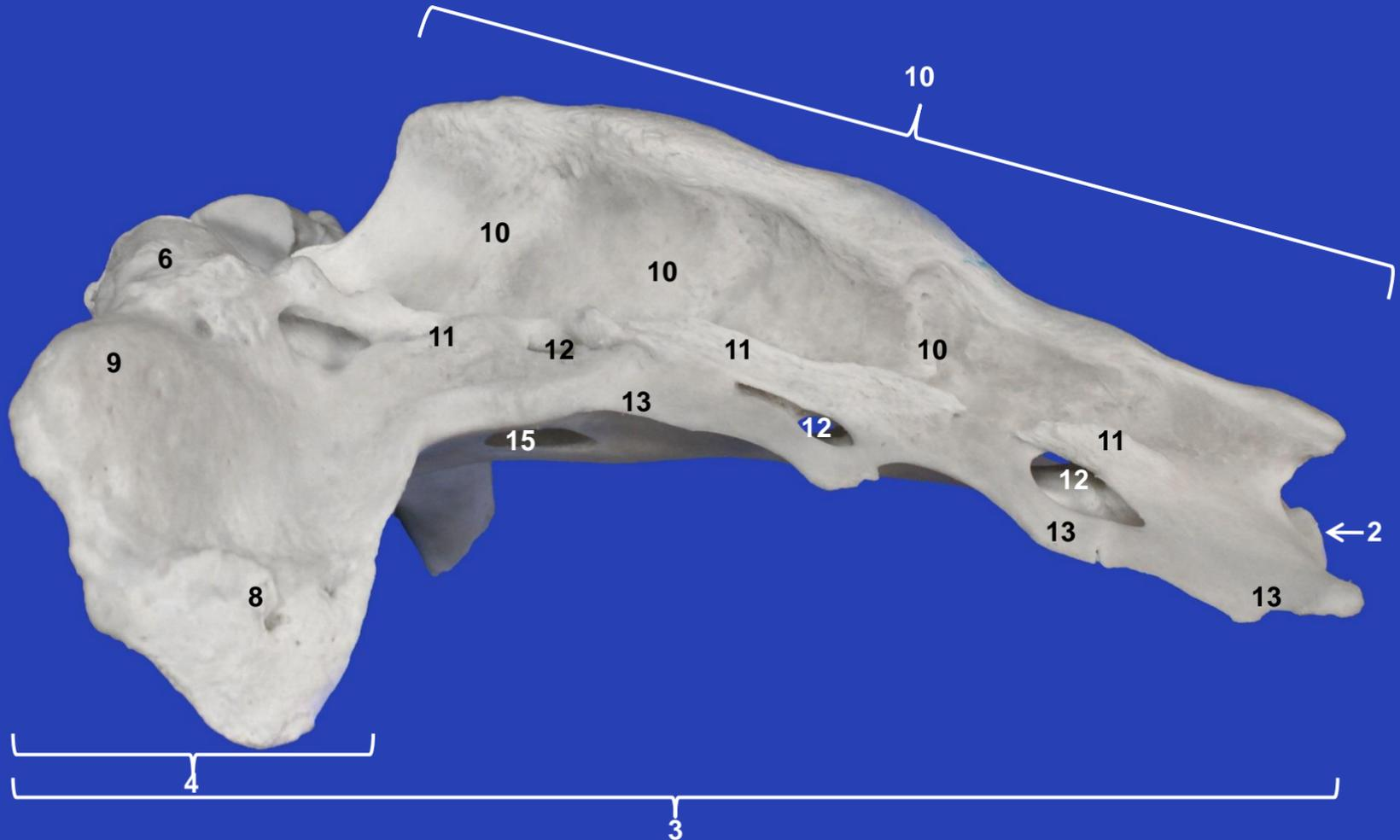

Sacro. Vista lateral izquierda





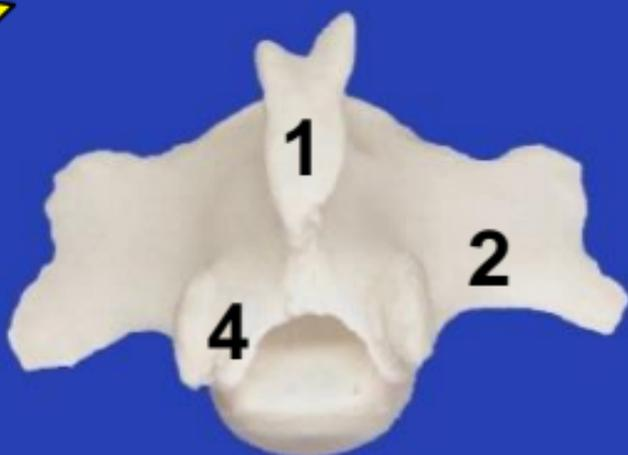

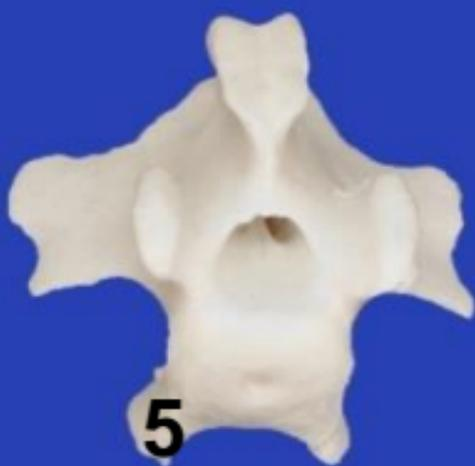

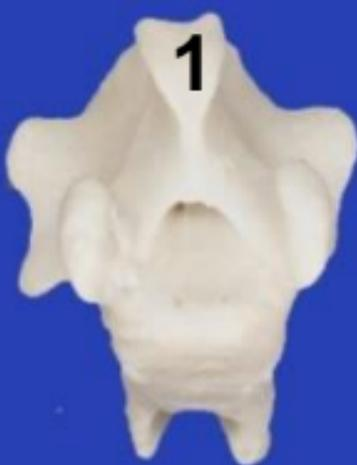

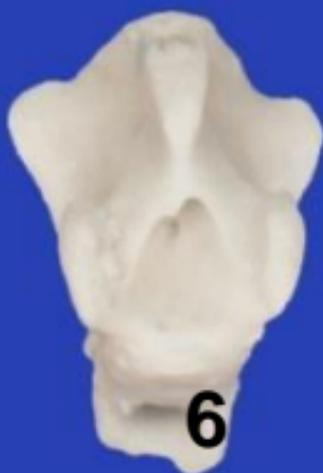

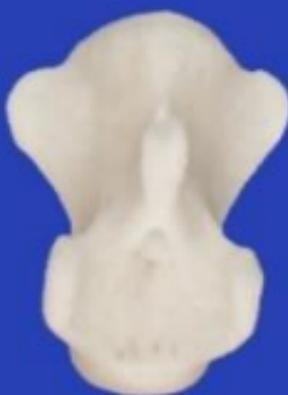

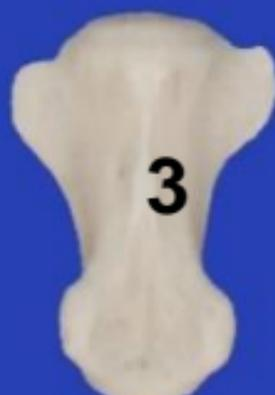

**Vértebras caudales.  
Vista craneal**